BUSTA ESTRATTA

DOMANDE CONCORSO PUBBLICO, PER TITOLI ED ESAMI, PER LA COPERTURA A TEMPO PIENO E INDETERMINATO DI N. 16 POSTI DI DIRIGENTE MEDICO - DISCIPLINA RADIODIAGNOSTICA, PER LE SOLE ESIGENZE DELL'ASL ROMA 5 - PROVA PRATICA - BUSTA 1

---

1) uomo di 55 anni accede in ps per dolore in fid

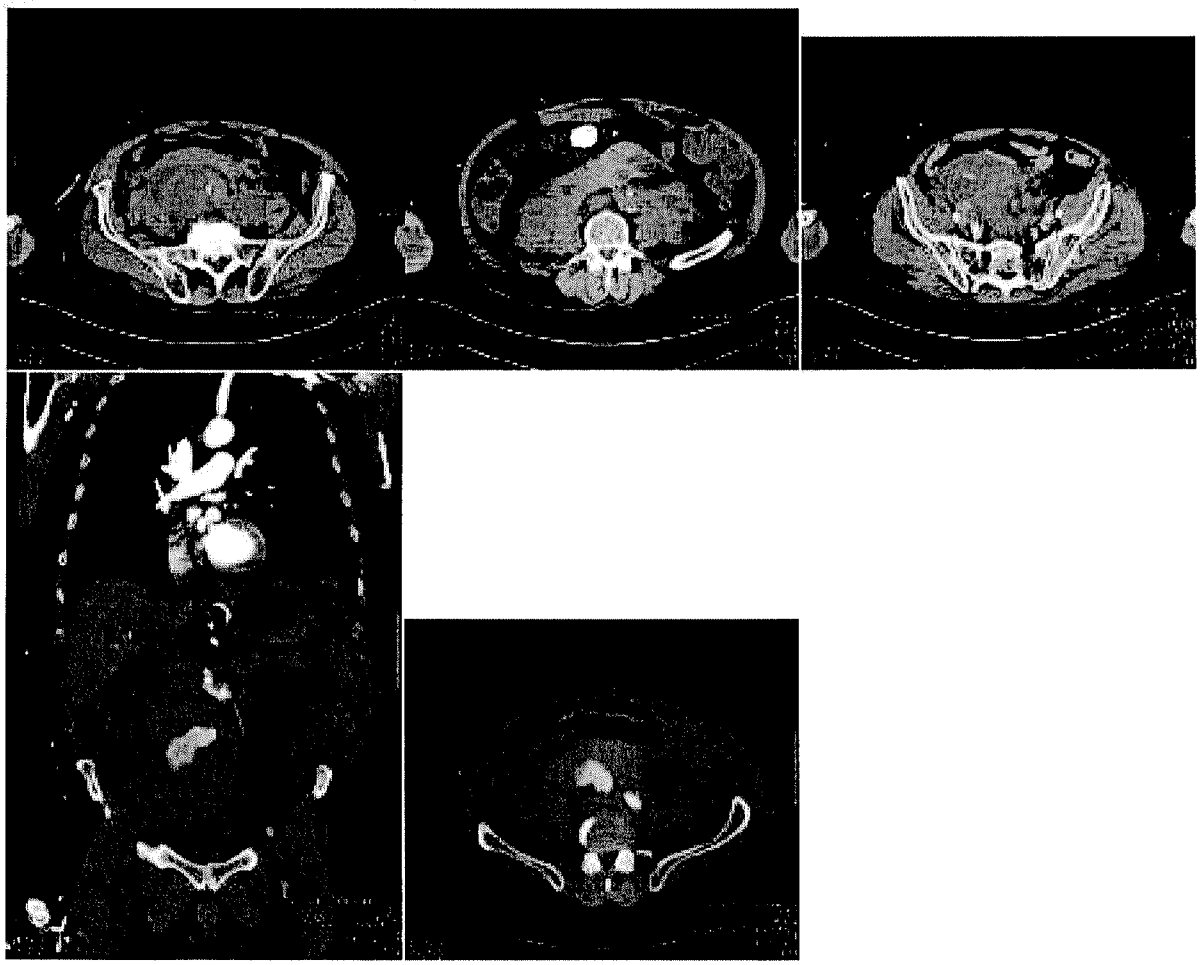

A perforazione
B rottura aneurisma aorta sotto ranale
C ematoma post traumatico
D rottura aneurisma arteria iliaca comune di destra

---

2) Uomo di 45 anni accede in pa per dolore addominale da 5 giorni. Alvo aperto a feci e gas

AZIENDA SANITARIA LOCALE ROMA 5 TIVOLI

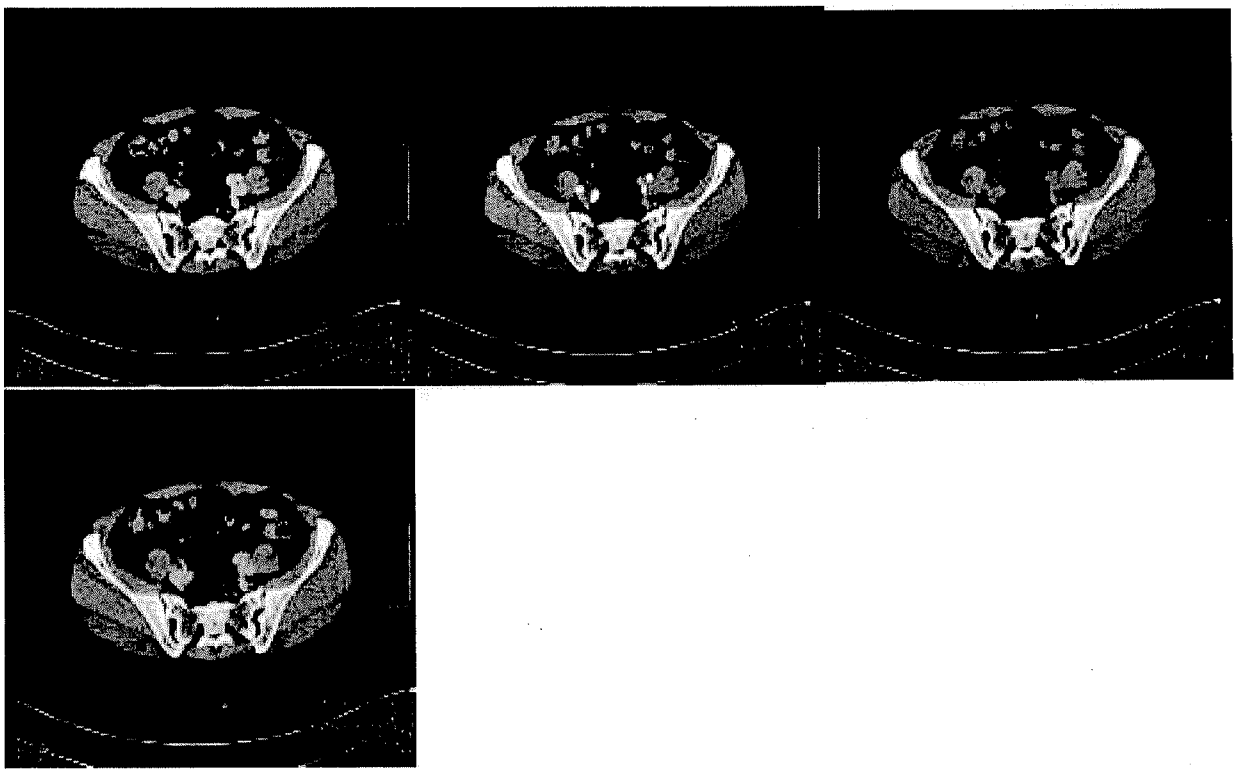

A appendagite epiploica
B intussuscezione
C ernia interna
D ascesso peridiverticolare

---

3) **Uomo di 51 anni giunge in Pronto Soccorso per dispnea ingravescente, tosse e astenia**

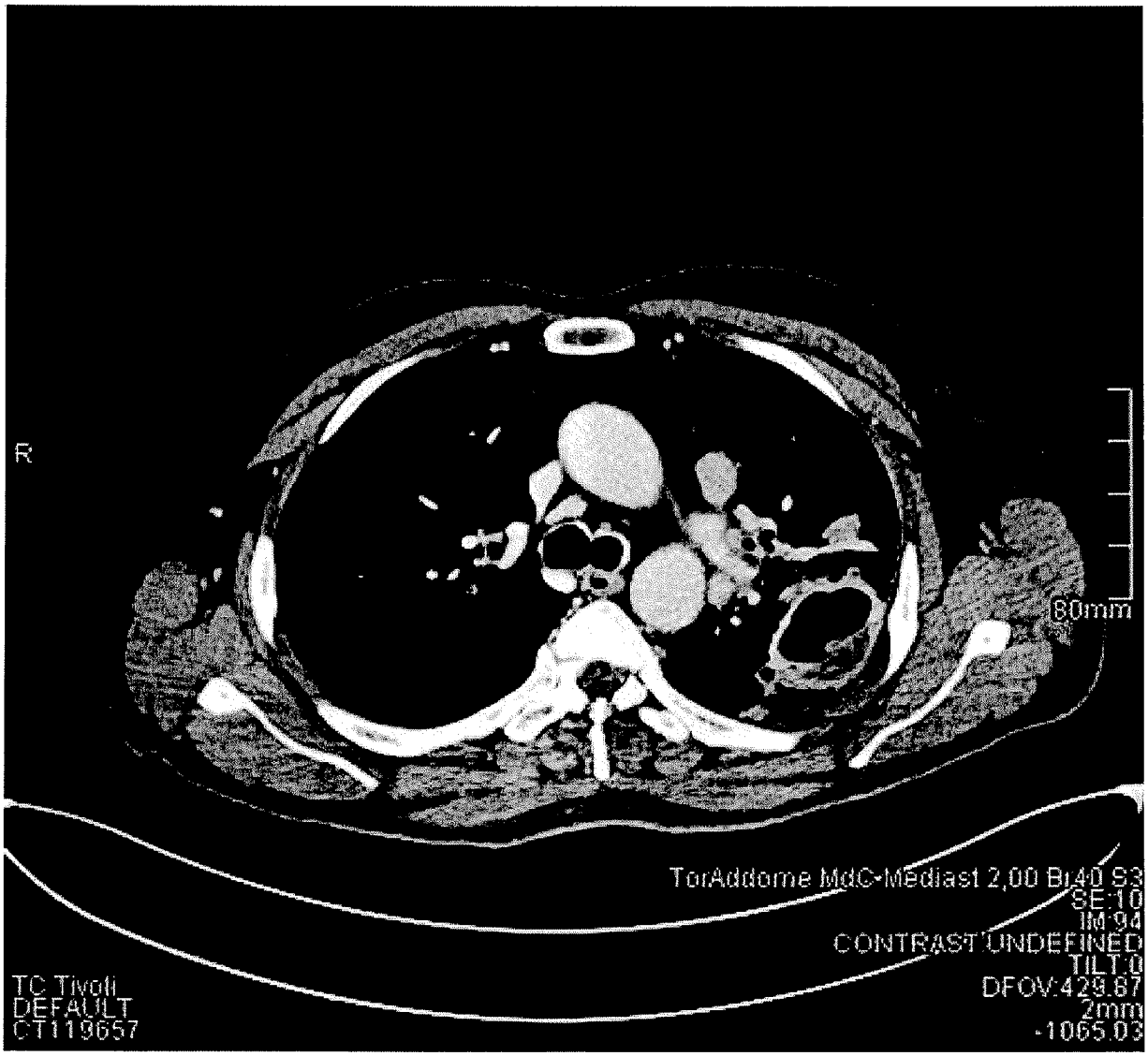
R
80mm
TorAddome MdC-Mediast 2,00 Br40 S3
SE:10
IM:94
CONTRAST:UNDEFINED
TILT:0
DFOV:429.87
2mm
-1065.03
TC Tivoli
DEFAULT
CT119657

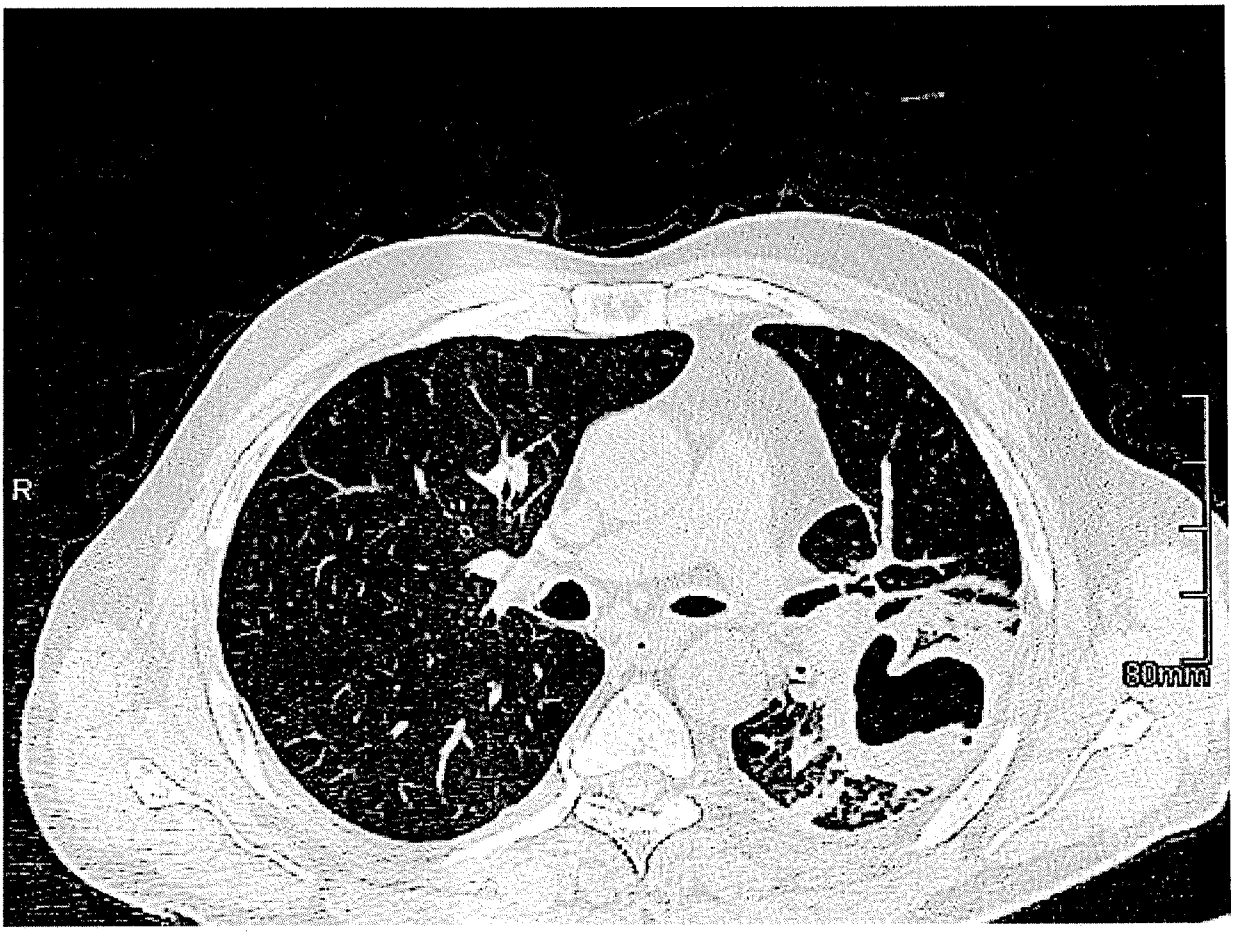
R
80mm

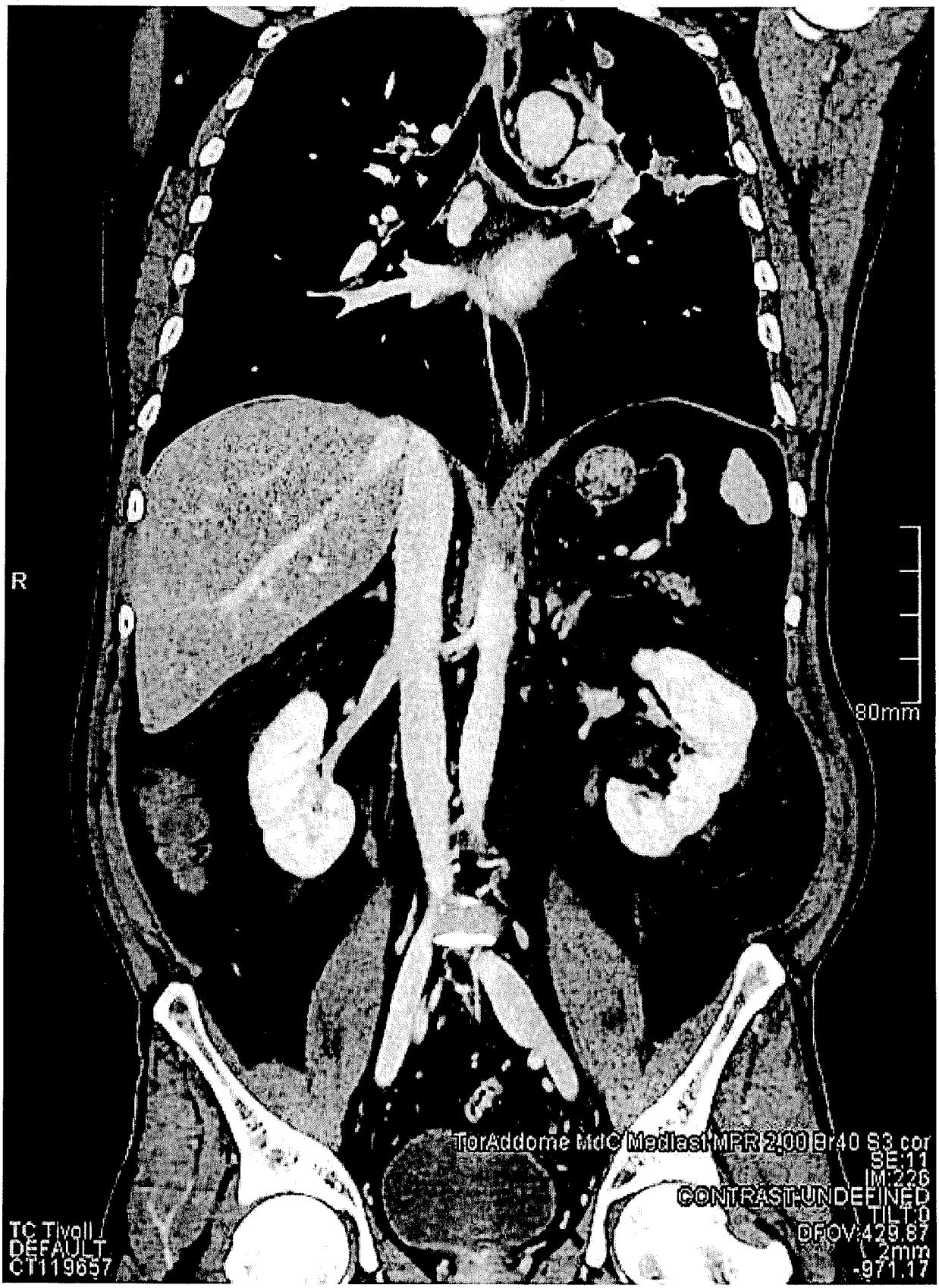
R
80mm
TorAddome MdC Mediast MPR 2.00 Br40 S3 cor
SE:11
IM:226
CONTRAST:UNDEFINED
TILT:0
DFOV:429.87
2mm
-971.17
TC TivoII
DEFAULT
CT119657

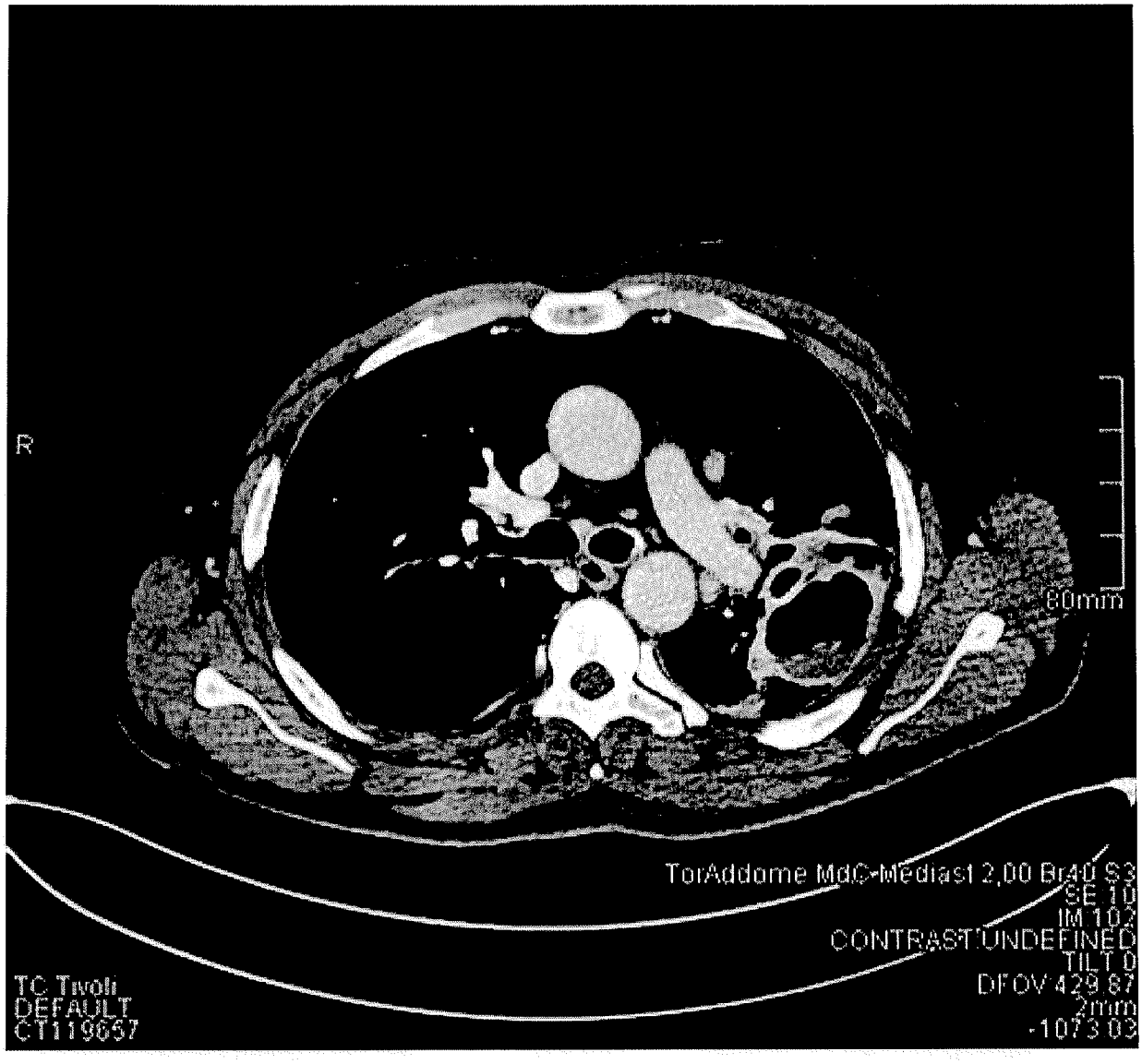
R
80mm
TorAddome MdC-Mediast 2,00 Br40 S3
SE 10
IM 102
CONTRAST UNDEFINED
TILT 0
DFOV 429.87
2mm
-107 3 03
TC Tivoli
DEFAULT
CT119657

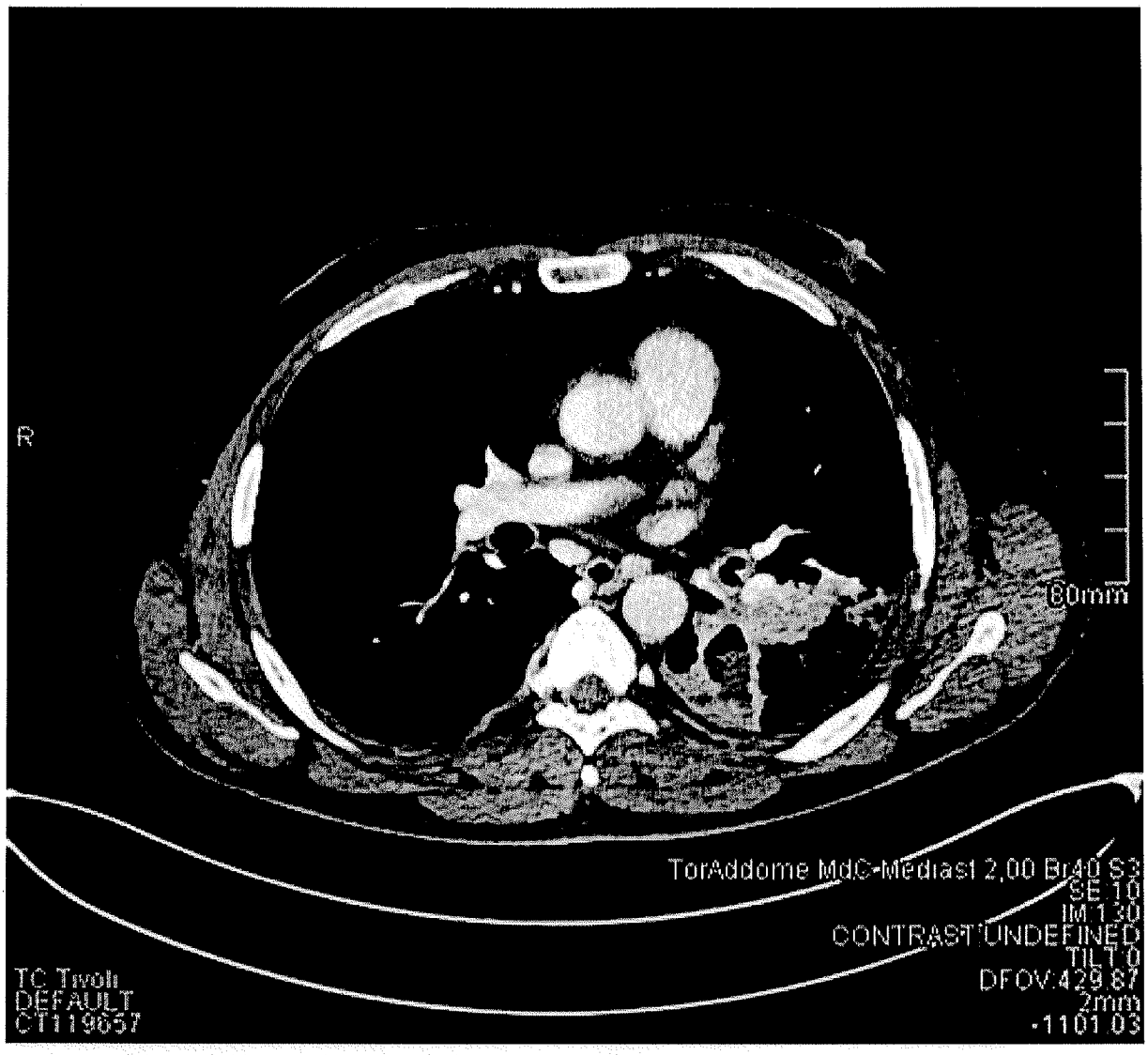

A cop
B cancro ascesso
C polmonite lobare
D tubercolosi

---

4) **Uomo di 72 anni sottoposto a emicolectomia sinistra per carcinoma del colon discendente-sigma, con riscontro di emilato sinistro a 12 ore circa dalla fine dell'intervento chirurgico e angio-TC trifasica negativa**

AZIENDA SANITARIA LOCALE ROMA 5 * TIVOLI

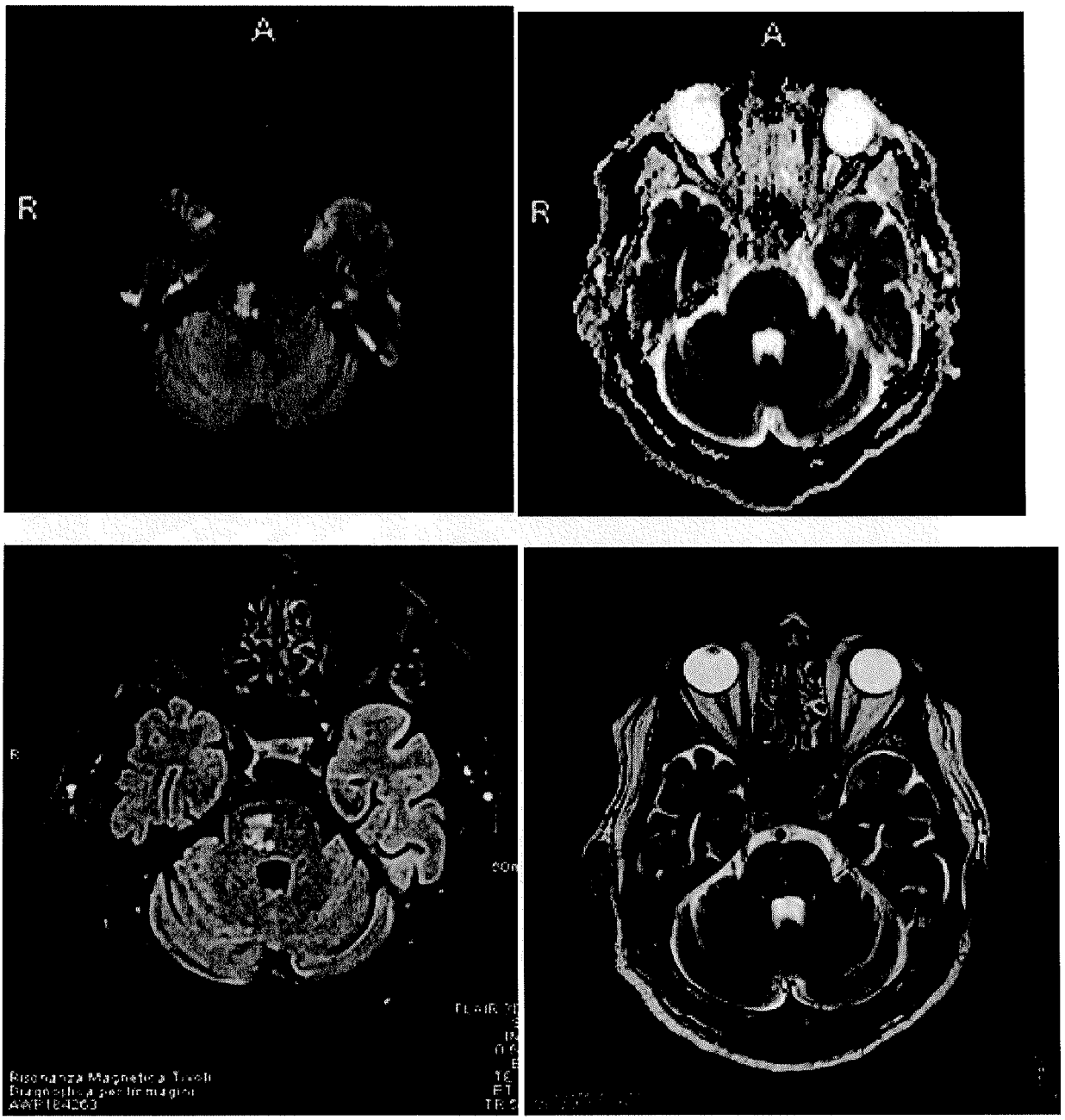

A vasculite
B cavernoma
C ictus
D toxoplasmosi

---

5) **bambino di 9 anni; trauma da caduta accidentale**

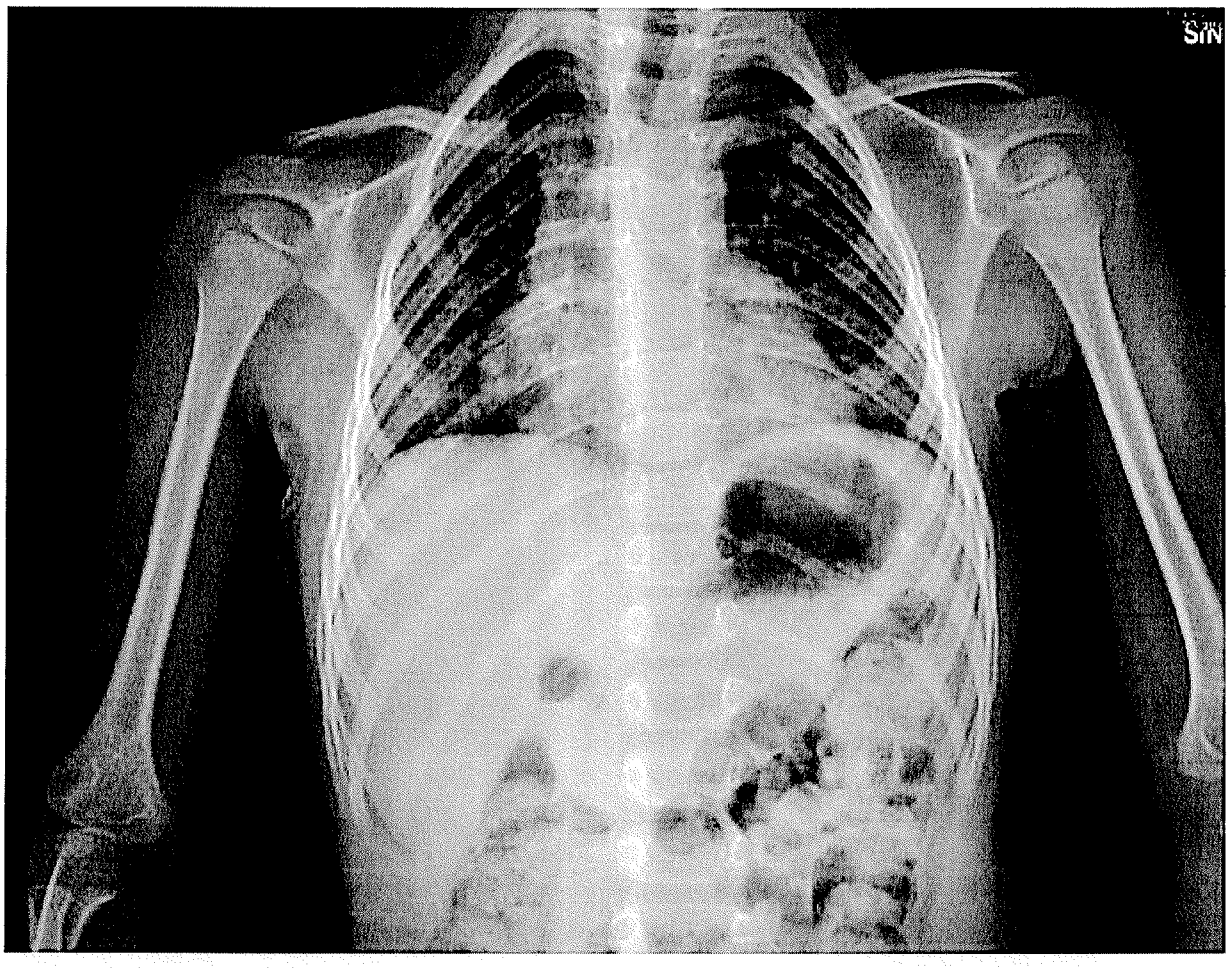

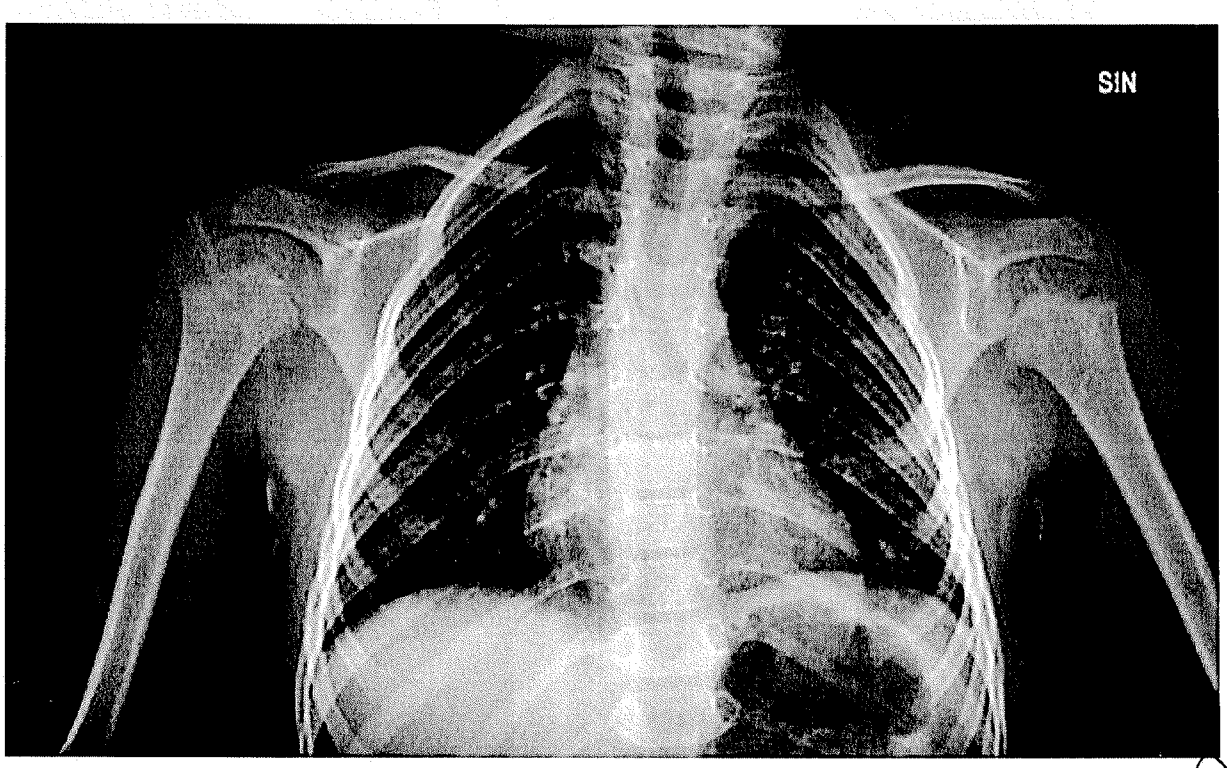

A frattura di clavicola
B costa sovra numeraria
C distacco epifisario omerale
D esame negativo

AZIENDA SANITARIA LOCALE ROMA 5 TIVOLI

6) **Paziente di 34 anni, con acufeni, vertigini e massa palpabile in sede laterocervicale sinistra**

R
40mm
11_vibe_fs_tra_iso MDC
SE:17
IM:116
CONTRAST.PROHANCE
0.4mm
EC:1
TE:2.59
ET:1
TR:6.1
Risonanza Magnetica Tivoli
Diagnostica per Immagini
AWP184263

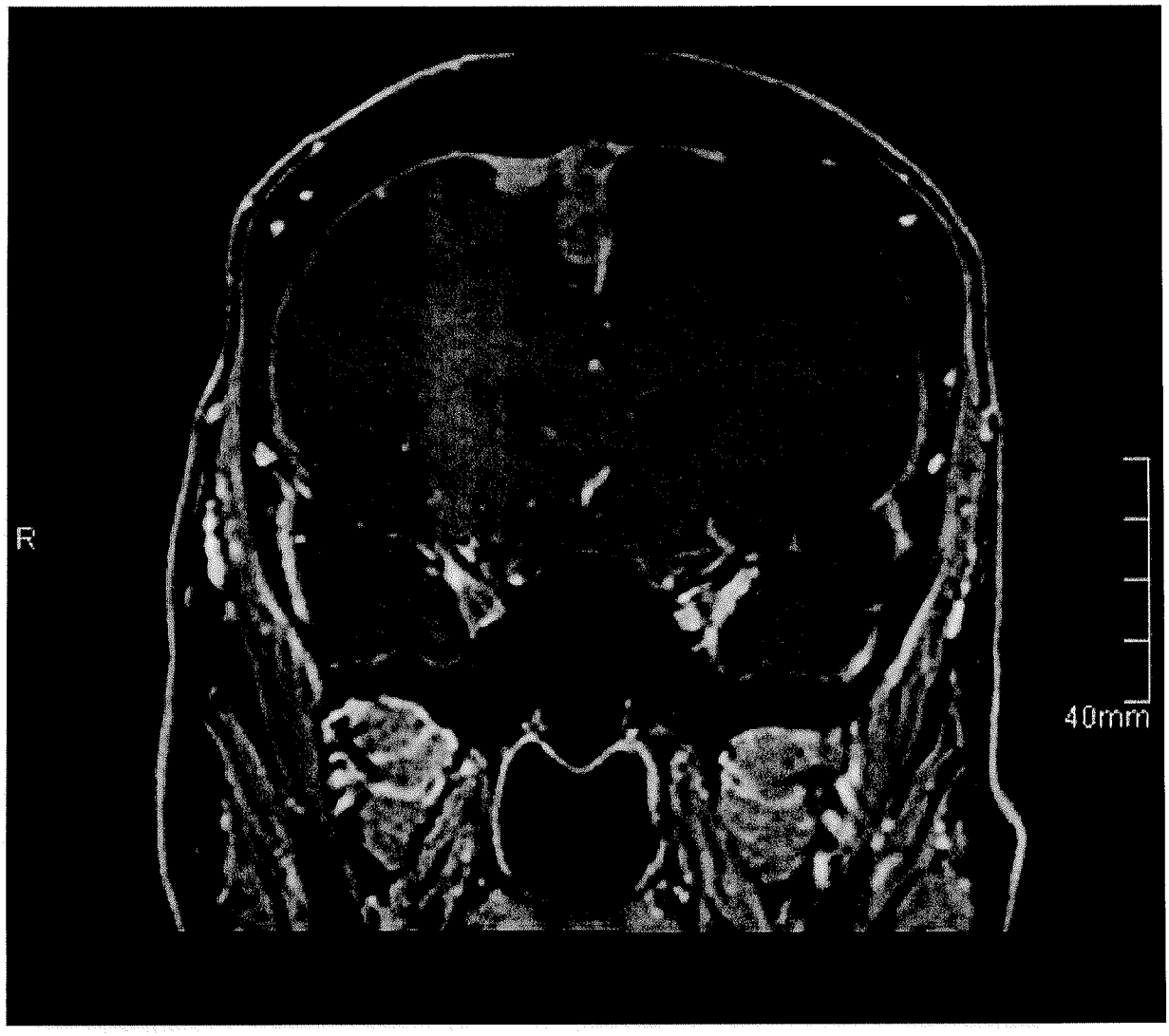

A sclerosi tuberosa
B neurofibromatosi di tipo 1
C neurofibromatosi di tipo 2
D s. di Li-Fraumeni

---

7) **Uomo di 82 anni inviato dal Curante per decubiti calcaneari a destra comparsi a seguito di frattura femorale omolaterale e conseguente allettamento**

RX E TC CON MDC

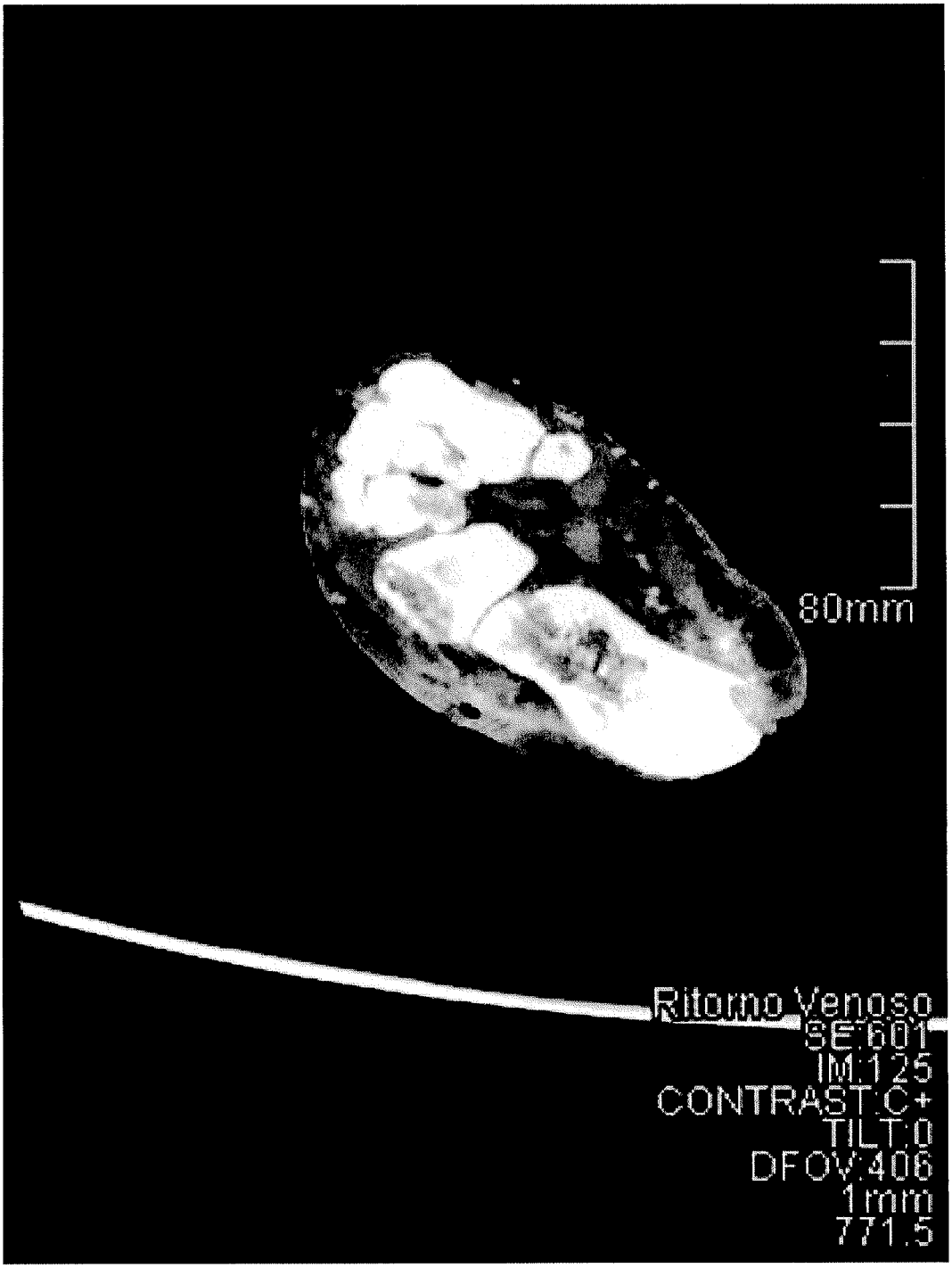
80mm
Ritorno Venoso
SE:601
IM:125
CONTRAST:C+
TILT:0
DFOV:406
1mm
771.5

Digita

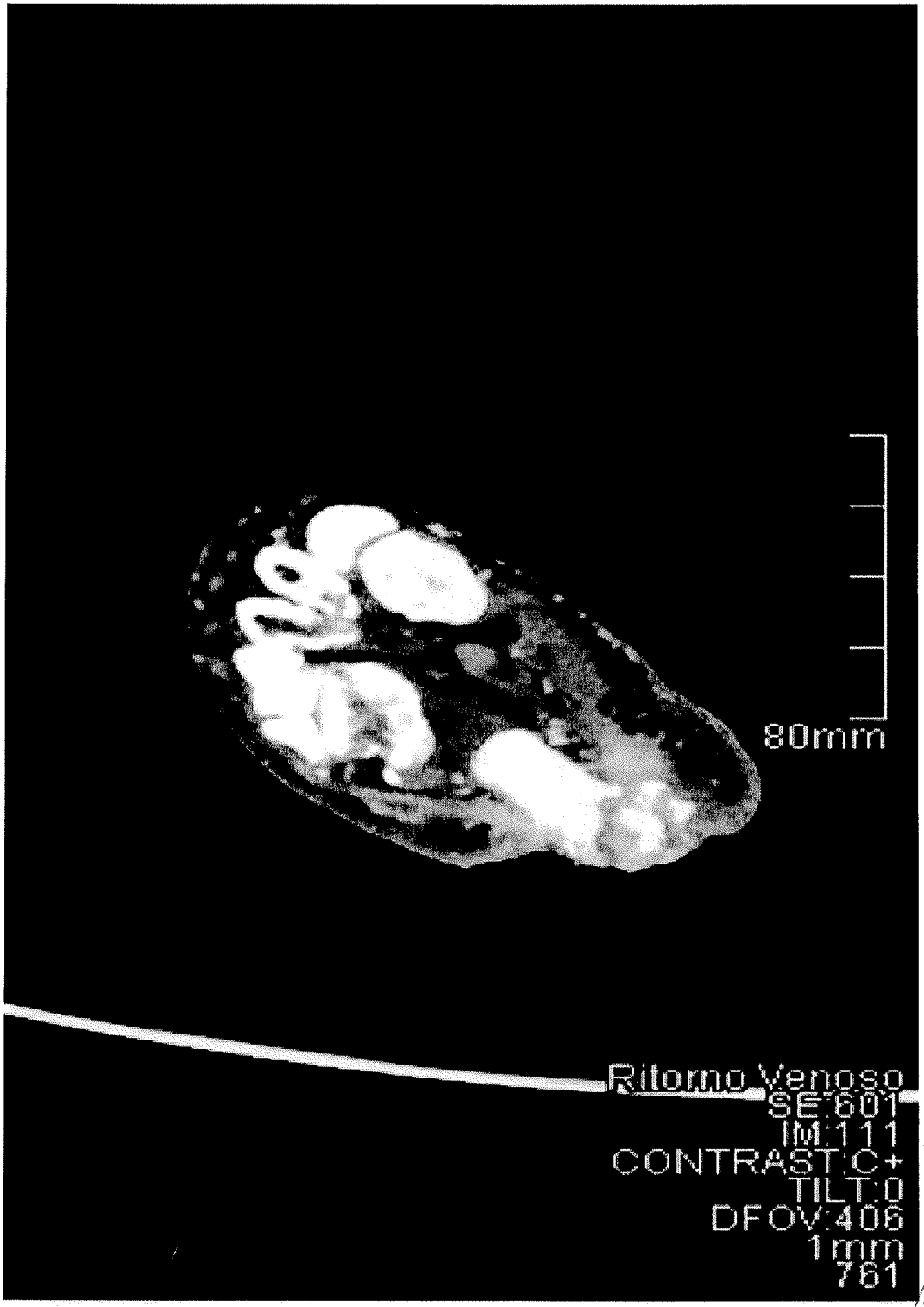

A osteomelite calcaneare
B fascite necrotizzante
C Pseudoartrosi calcaneare
D sarcoma del retropiede

8) **Donna di 39 anni giunge in Pronto soccorso per dolore pelvico; riscontro di leucocitosi e indici di flogosi aumentati. All'ecografia sovrapubica e trans vaginale riscontro di incremento dimensionale tubo-ovarico**

sinistro

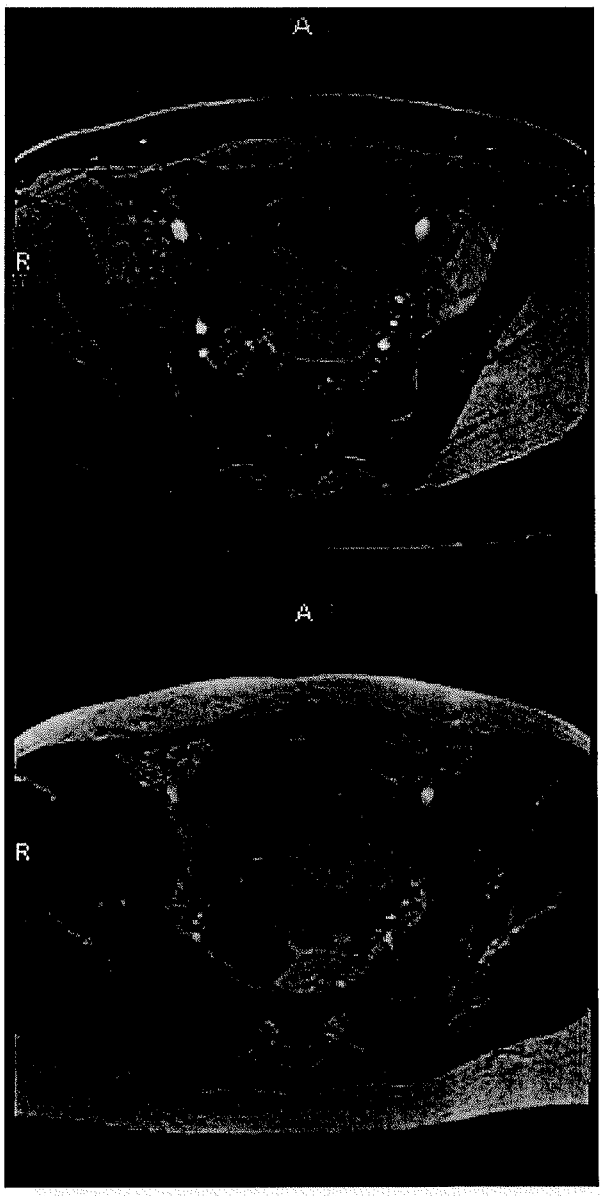

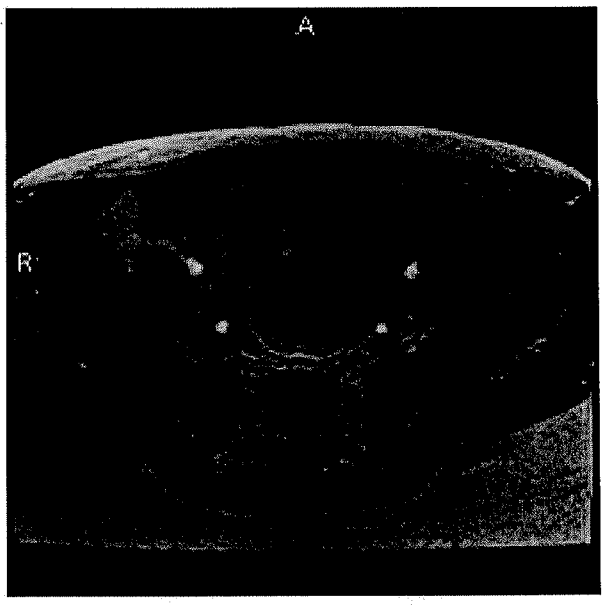

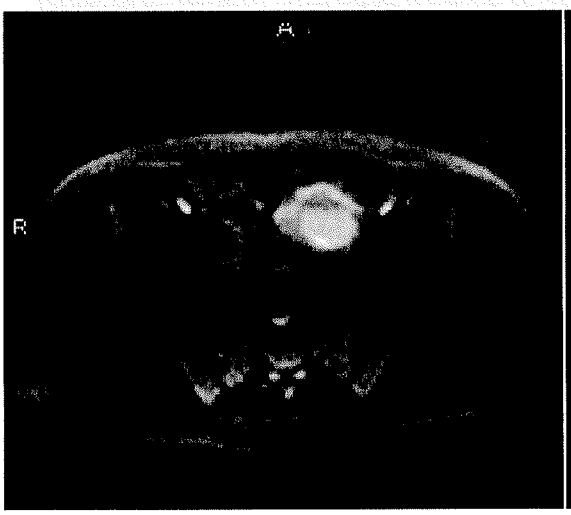

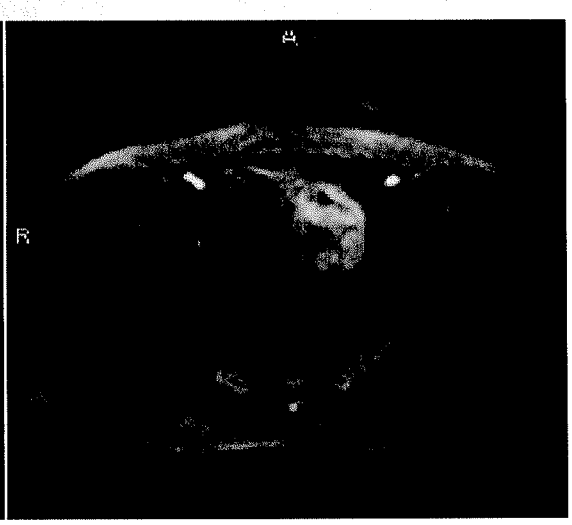

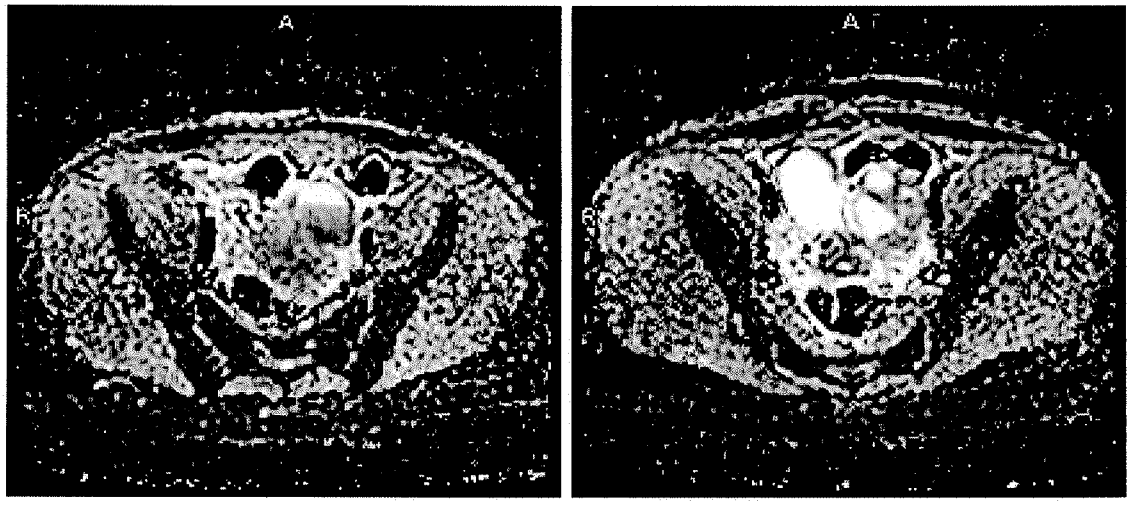

RM CON MDC

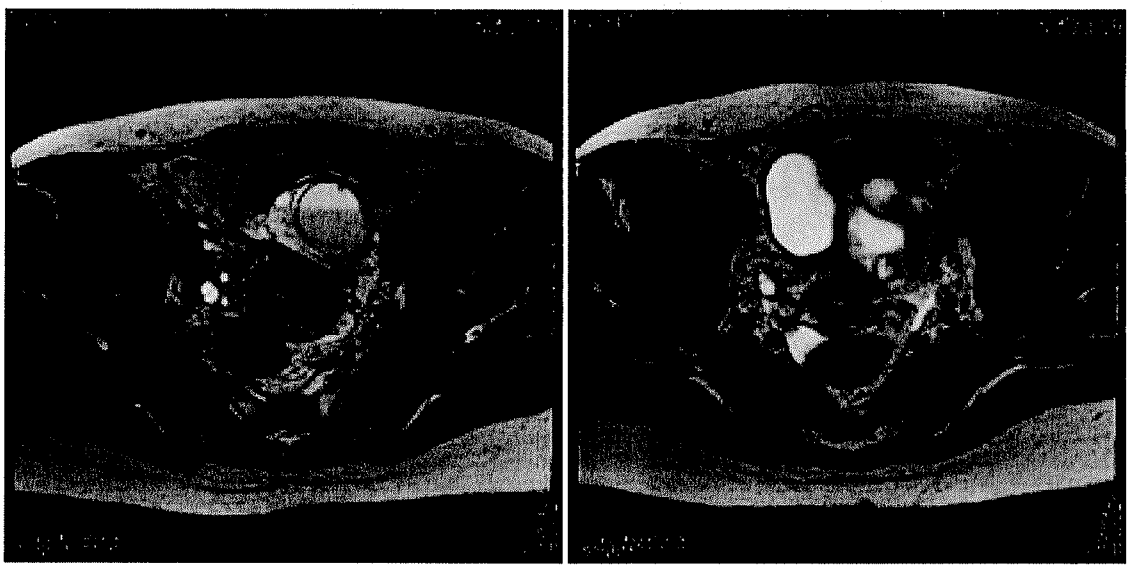

A piosalpingite
B endometriosi
C cistoadenoma ovarico
D gravidanza extra uterina

---

9) **Uomo di 63 anni, dolore ingravescente in regione ipogastrica. Vomito.**

AZIENDA SANITARIA LOCALE TIVOLI

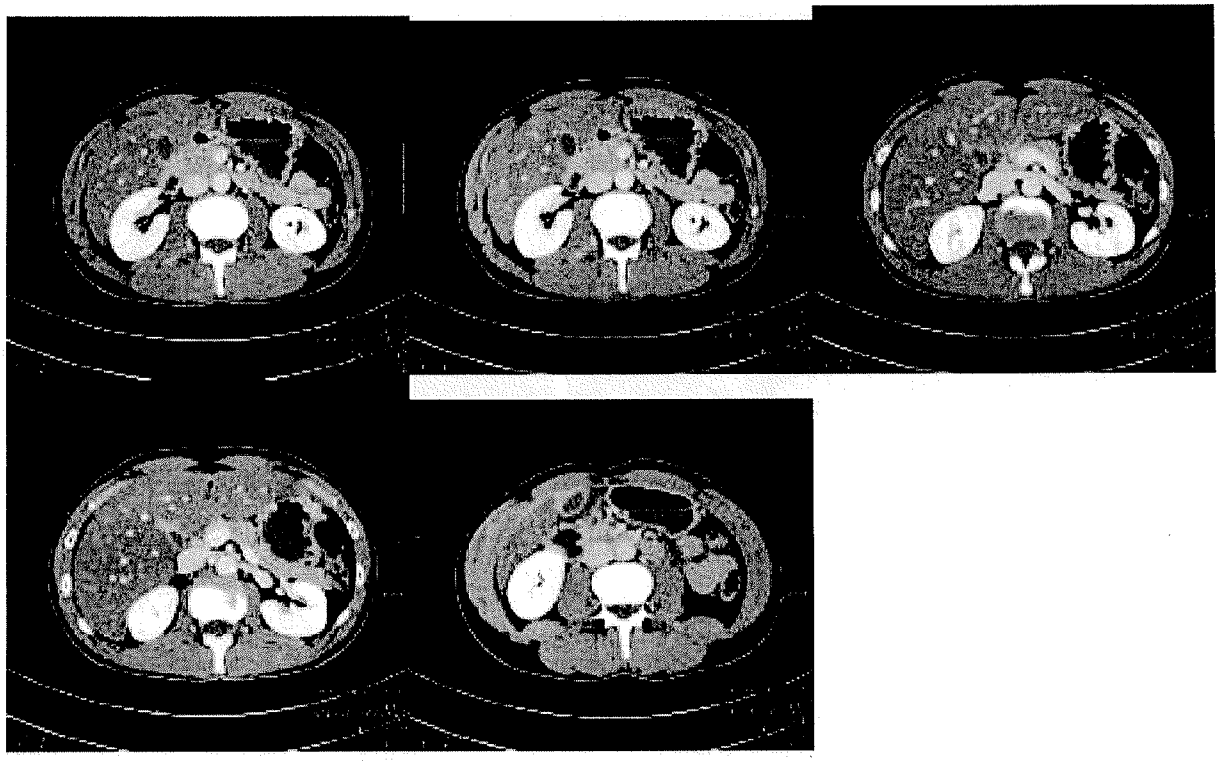

A divertciolo duodenale
B colecistite
C infarto renale
D perforazione ulcera peptica

---

10) **28 anni, incidente d'auto con impatto anteriore**

AZIENDA SANITARIA TIVOLI ROMA 5

30mm

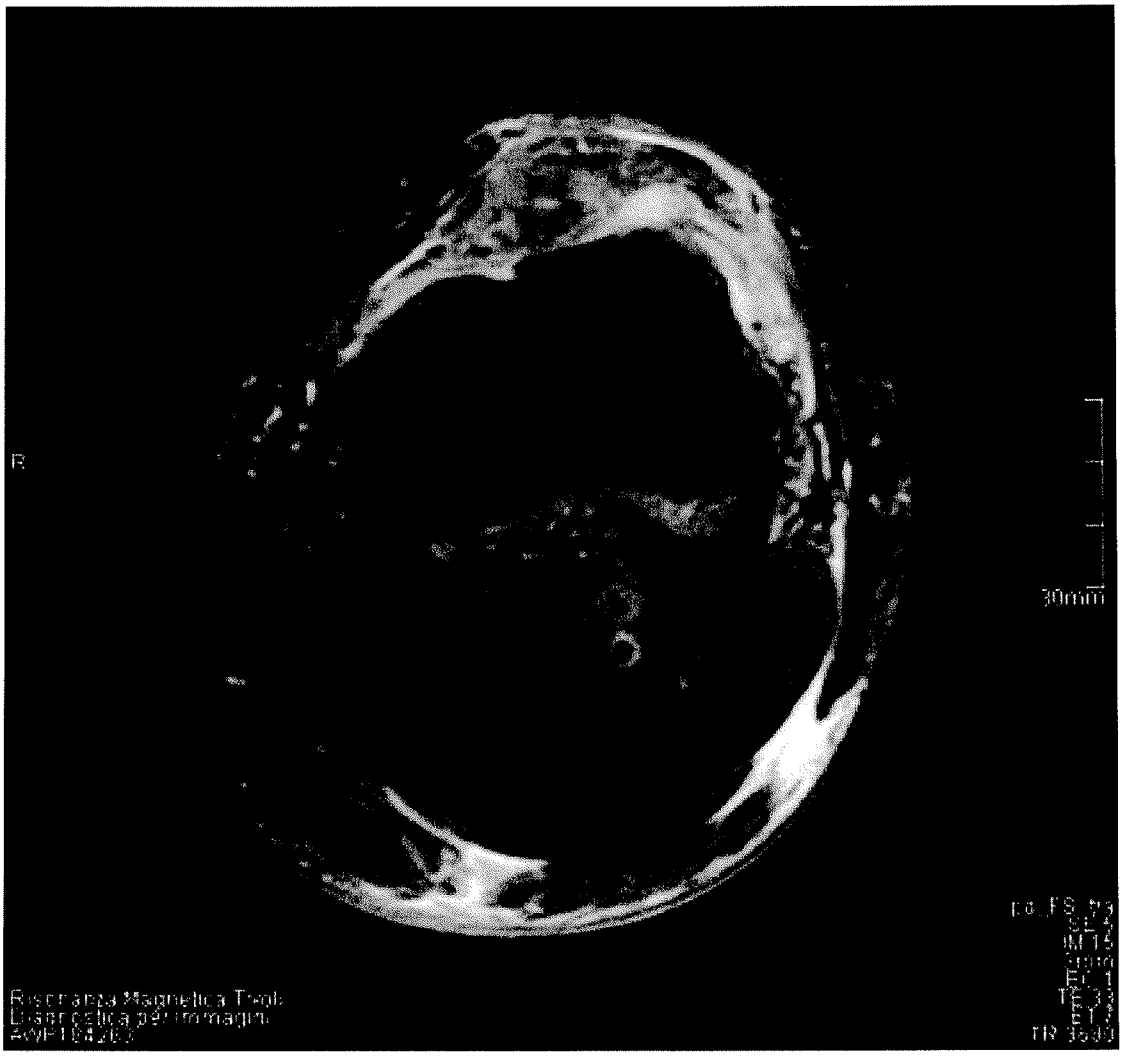

A lesione del LCI
B rottura del tendine rotuleo
C frattura di rotula
D rottura del LCA

AZIENDA SANITARIA LOCALE ROMA 5 TIVOLI