BUSTA NON ESTRATTA

[Handwritten signature]
Sante Rocca

DOMANDE CONCORSO PUBBLICO, PER TITOLI ED ESAMI, PER LA COPERTURA A TEMPO PIENO E INDETERMINATO DI N. 16 POSTI DI DIRIGENTE MEDICO - DISCIPLINA RADIODIAGNOSTICA, PER LE SOLE ESIGENZE DELL'ASL ROMA 5 - PROVA PRATICA - BUSTA 2

1) Uomo di 65 anni. Accede al PS per dolore addominale ingravescente. Non febbre.



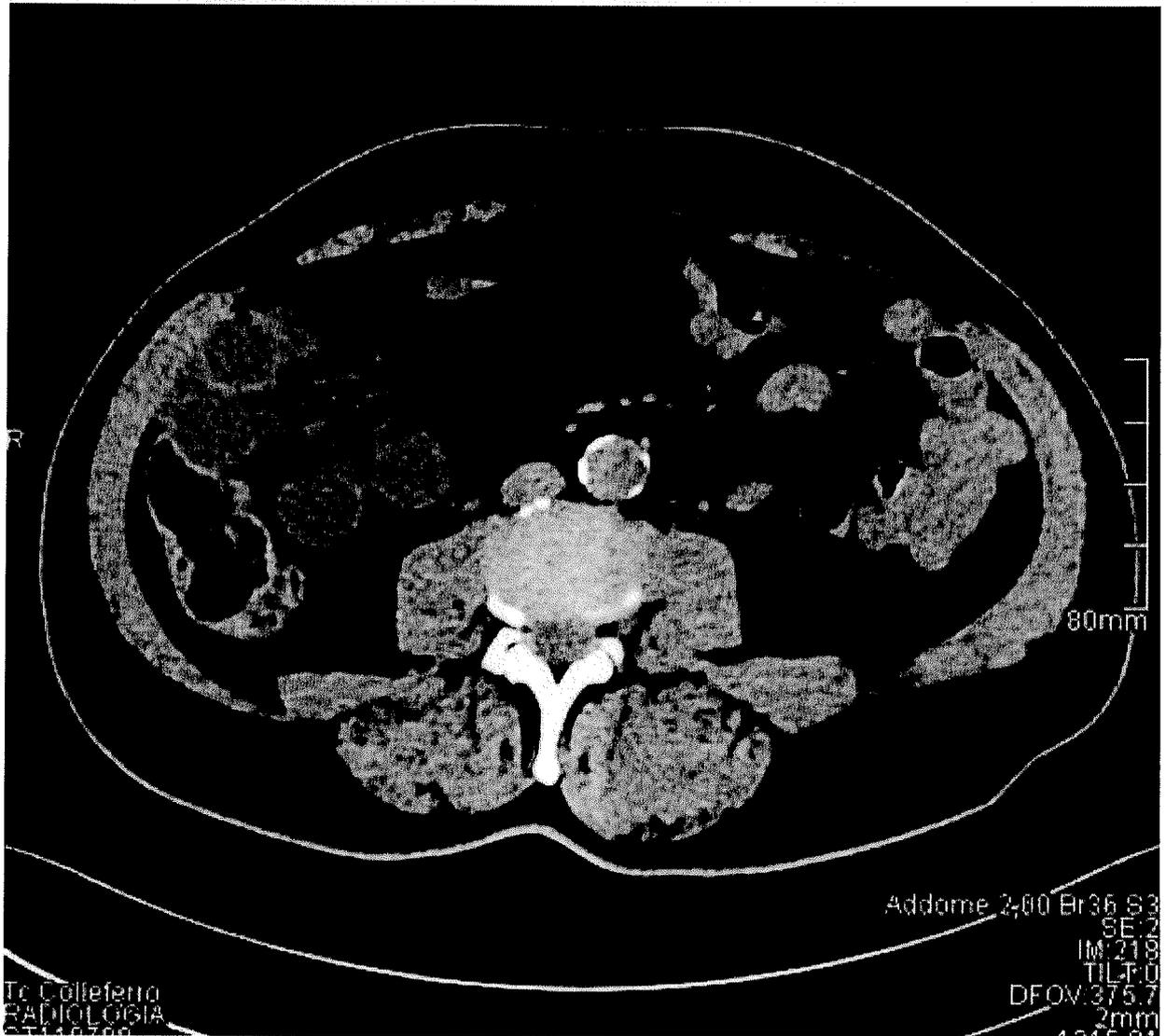

[Handwritten signature]

[Handwritten signature]

AZIENDA SANITARIA LOCALE
TIVOLI
ASL ROMA 5



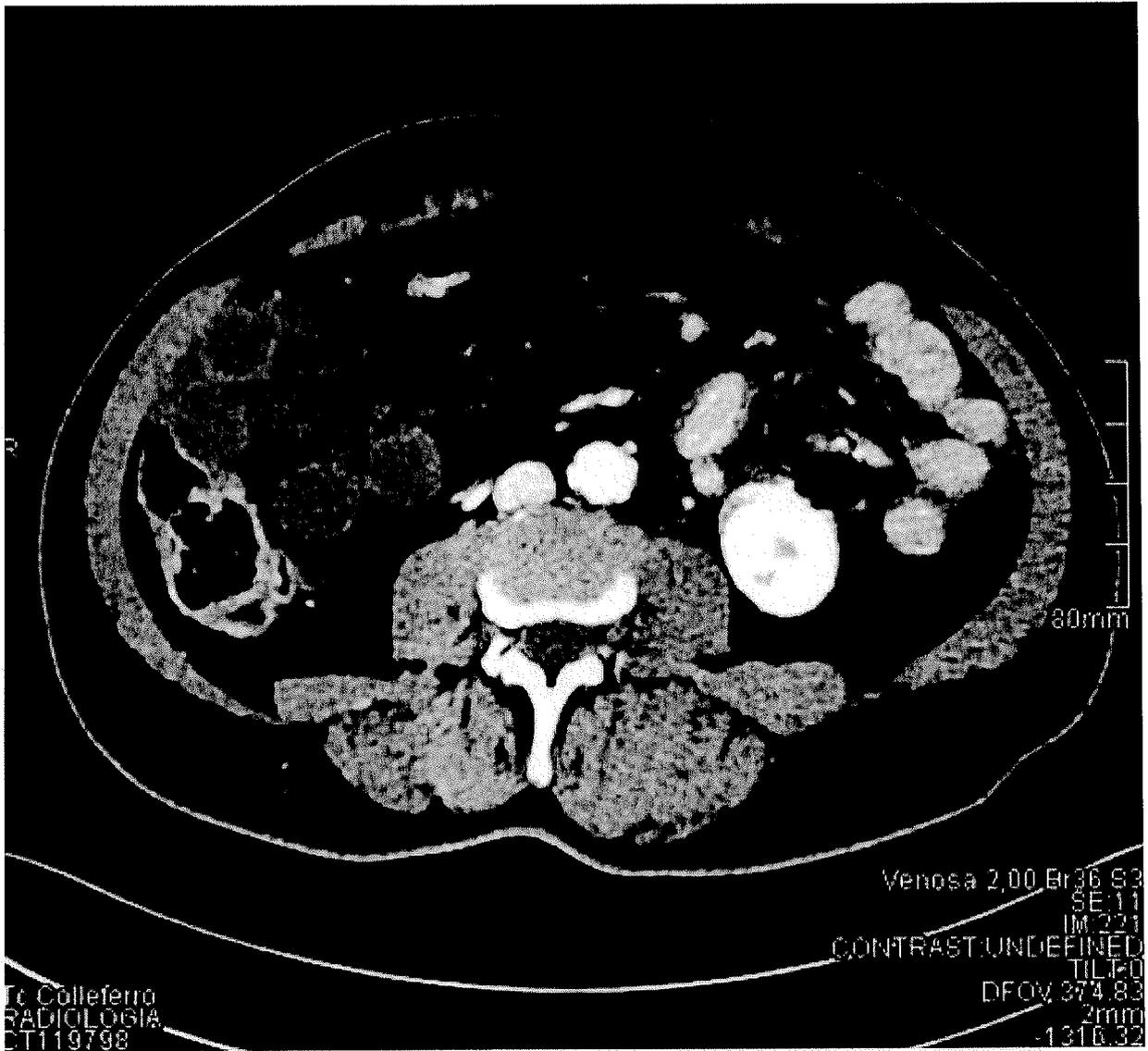

ASL ROMA 1
SANTARIA LOCALE ROMA
TIVOLI
AZIENDA SANITARIA
ROMA 1

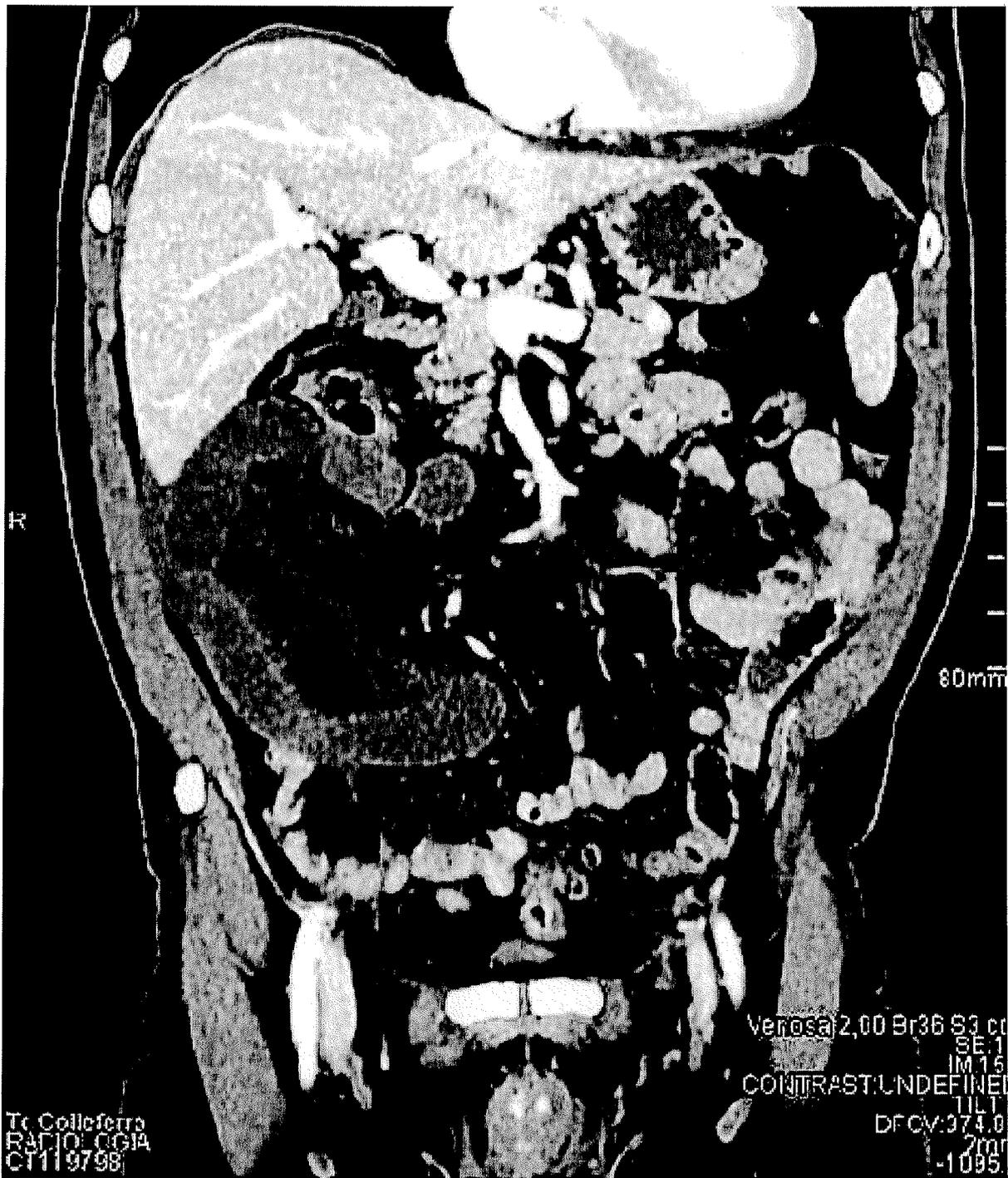

- A ischemia intestinale
- B volvolo
- C appendicite
- D cancro colon

2) Uomo, 39 anni, accesso in PS per sospetta epididimite sinistra



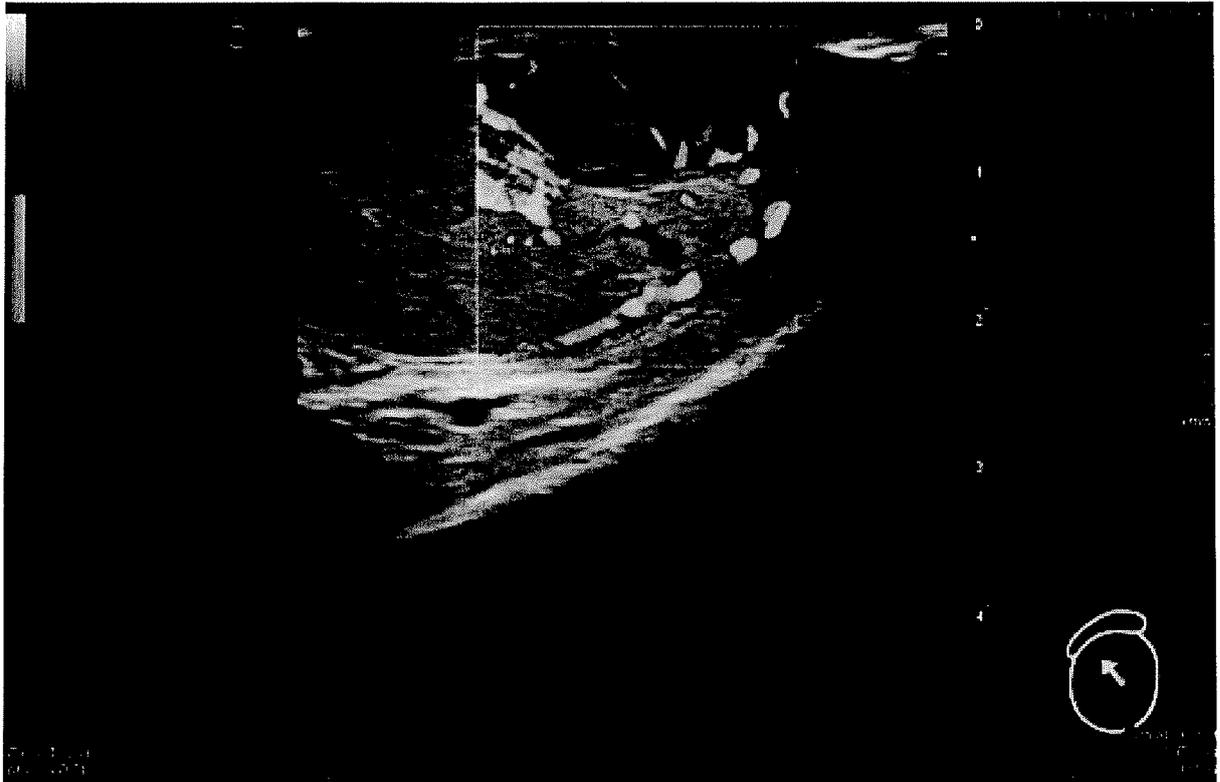

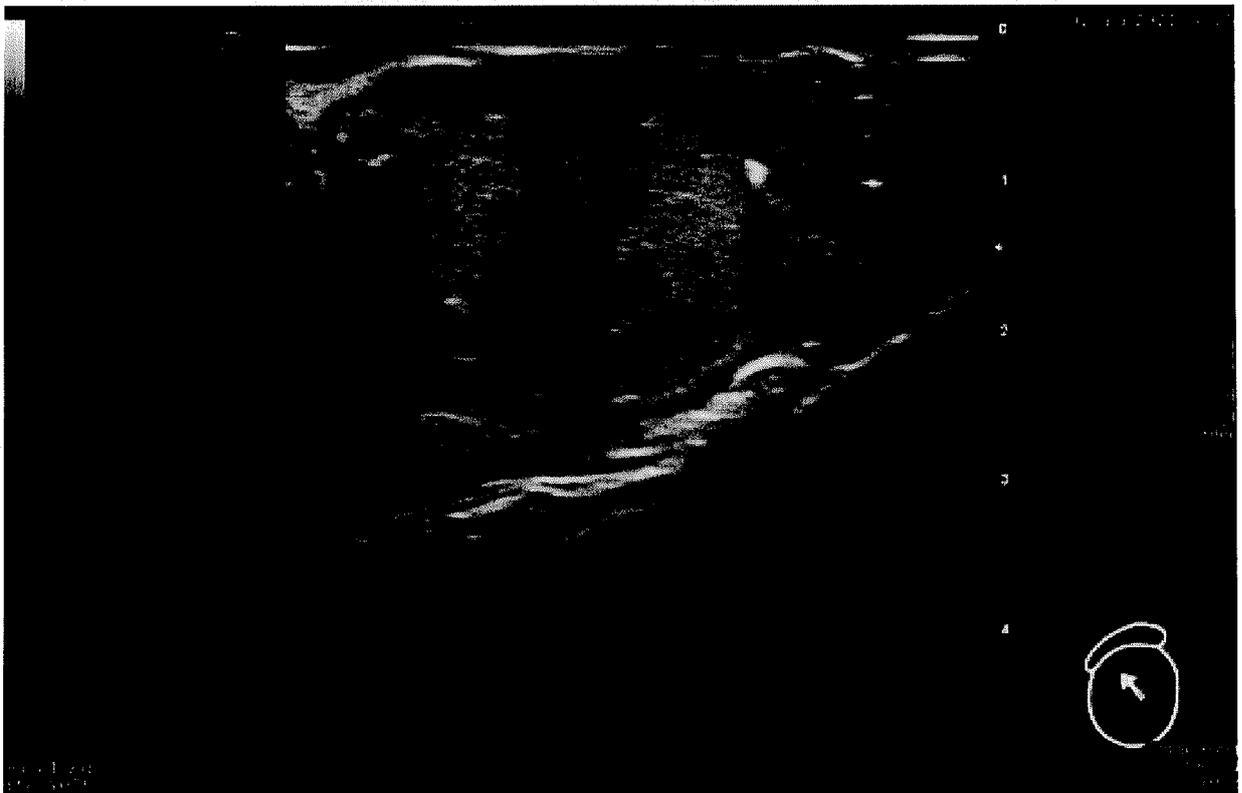

Stampa circolare: AZIENDA LOCALE ROMA 5 AZIENDA AZIENDA
ITOM
Firma manoscritta



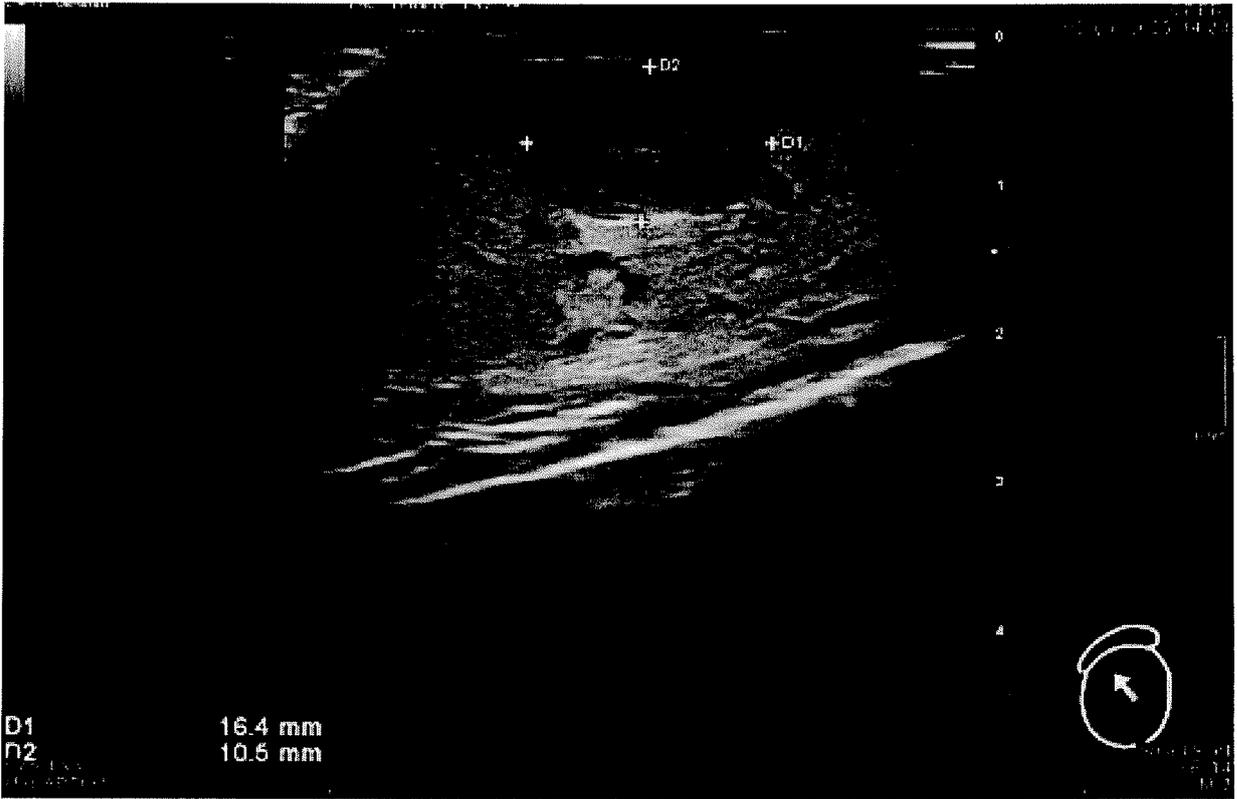

- A seminoma
- B ectasia della rete testis
- C ematoma testicolare
- D torsione testicolare

3) Uomo di 85 anni con dolori ossei diffusi da mesi ed esoftalmo si sottopone a TC TB con mdc su richiesta dello Specialista di Medicina Interna



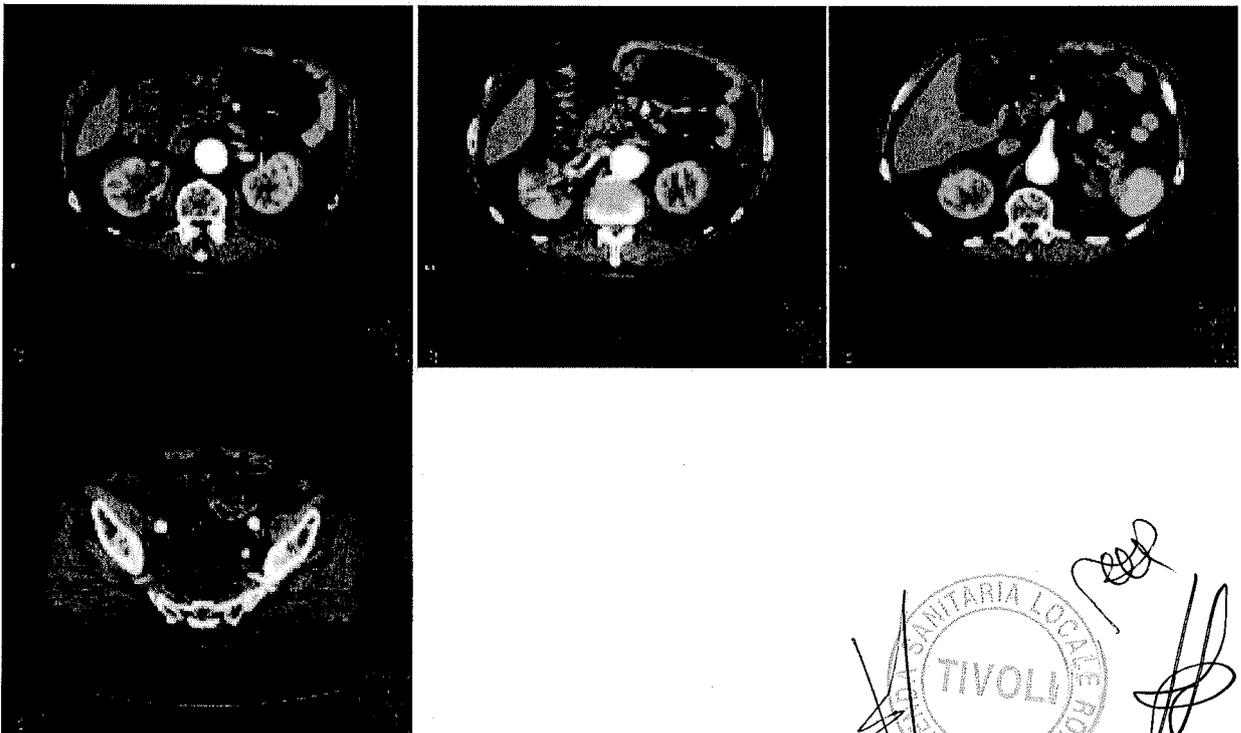

AZIENDA SANITARIA LOCALE ROMA 5
 TIVOLI

Two handwritten signatures are present over the stamp.

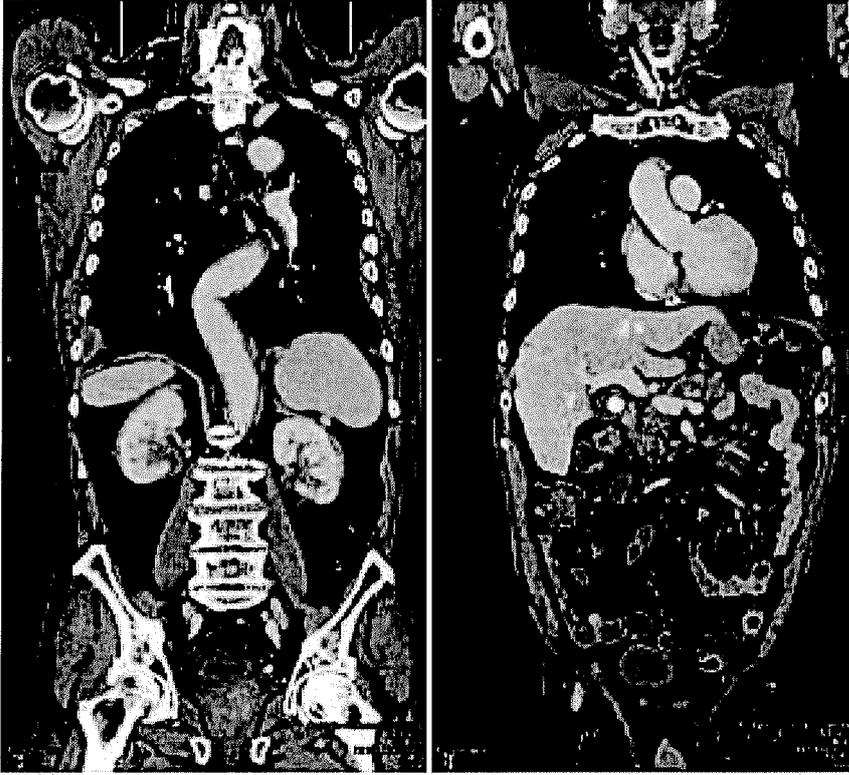

- A desmoide
- B linfoma
- C s. erdheim-chester
- D fibrosi retroperitoneale

4) donna di 50 anni, giocatrice di calcio amatoriale. Trauma distorsivo del ginocchio destro










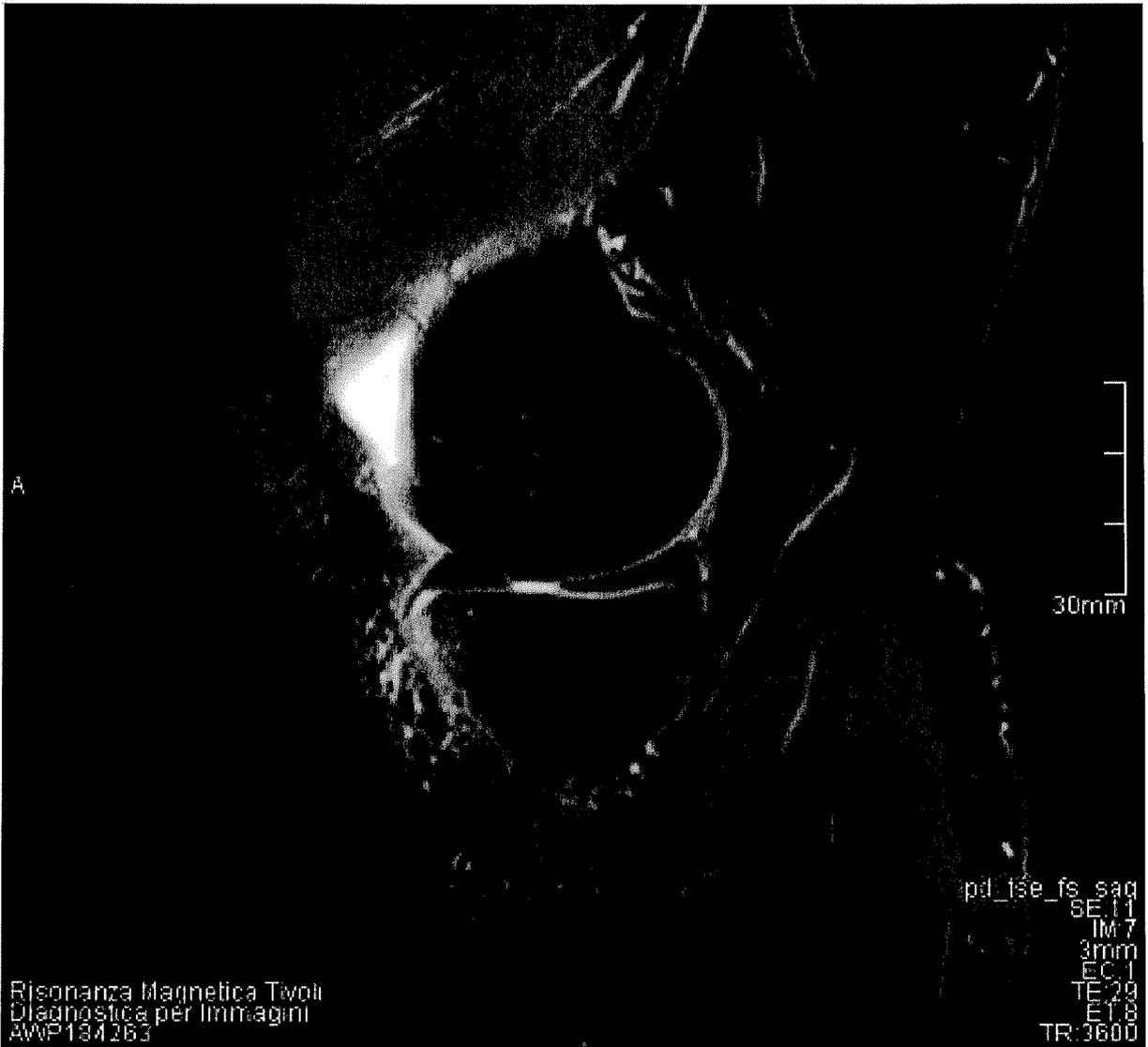

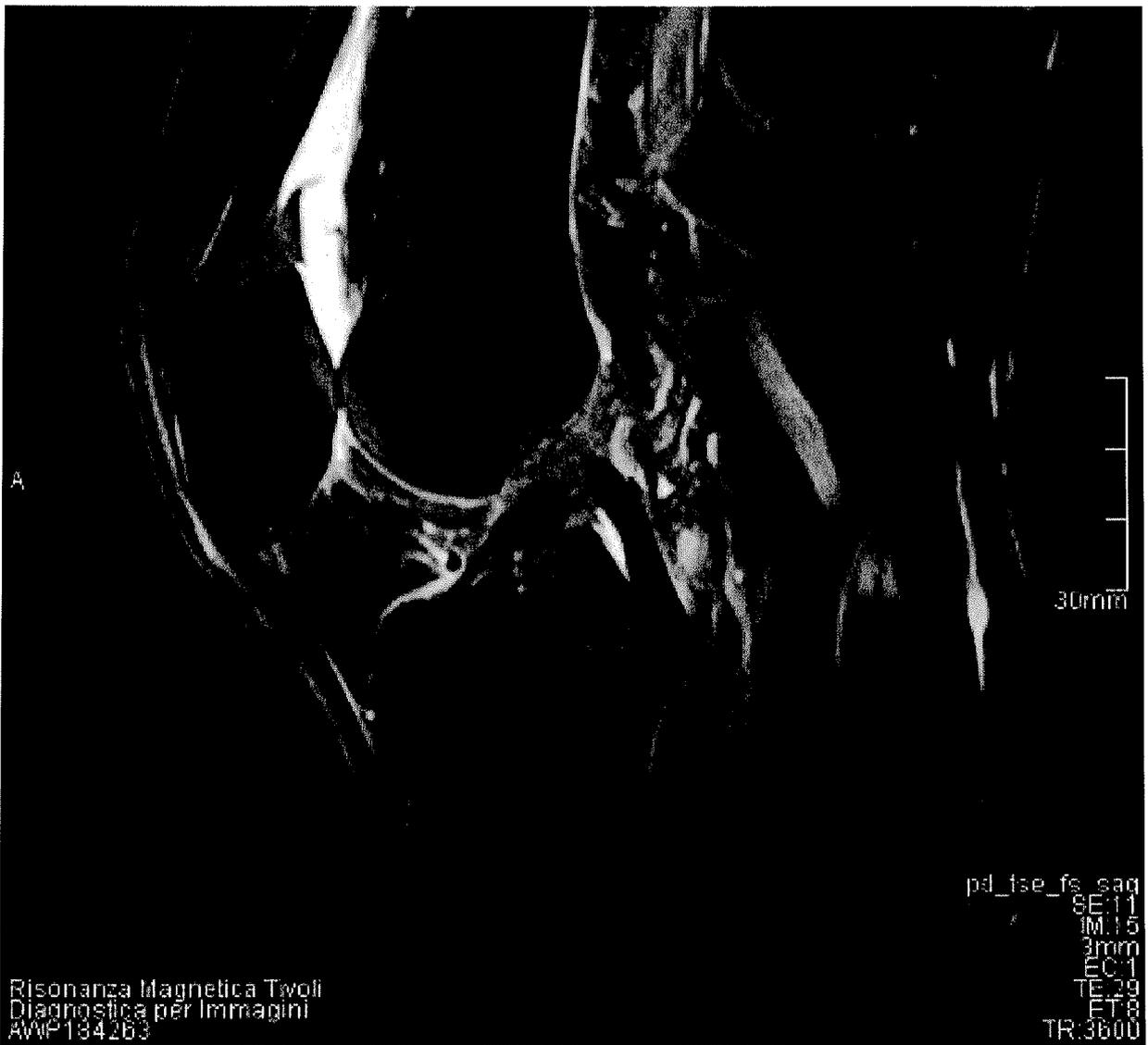

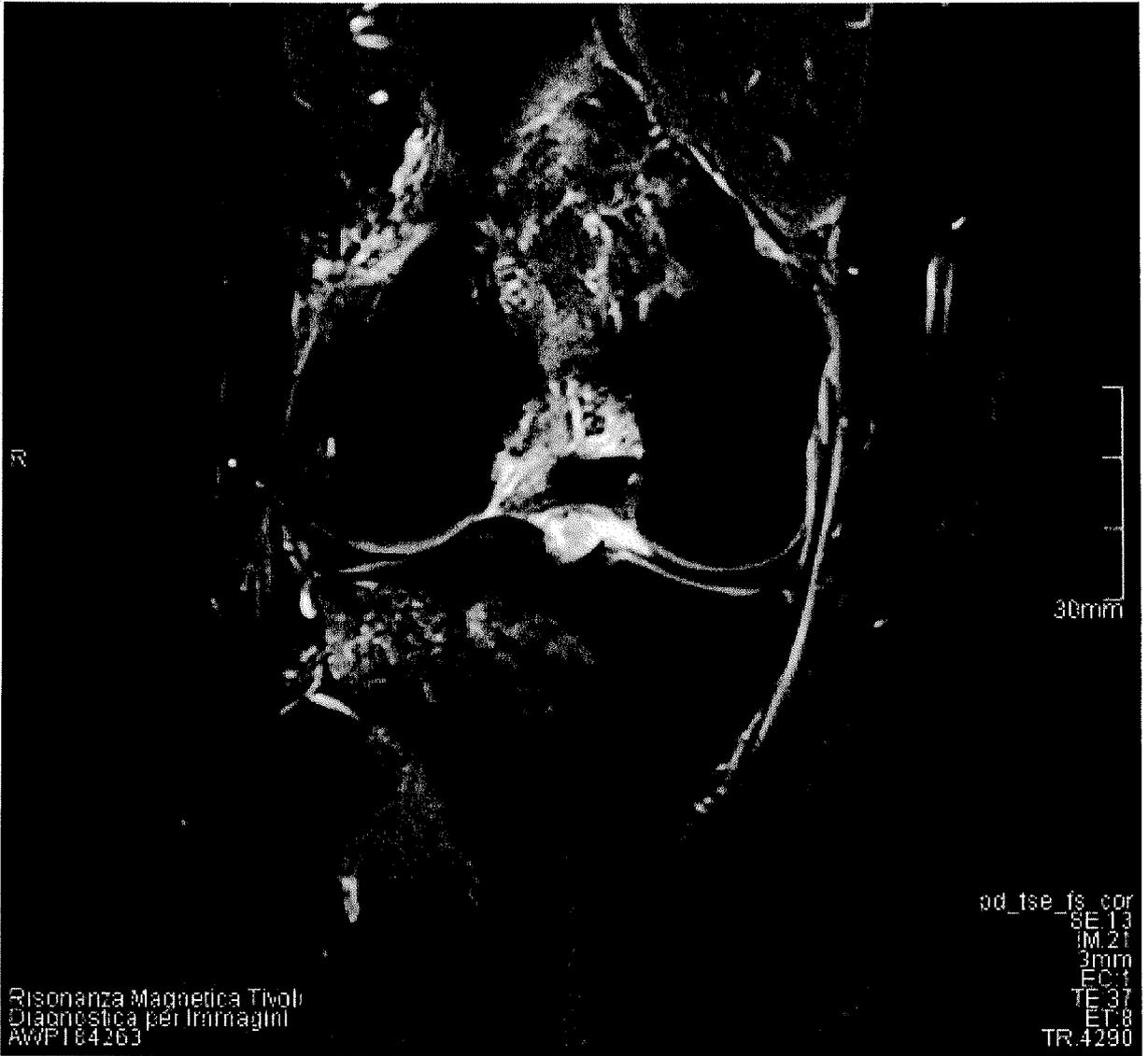

[Handwritten signature]

[Handwritten signature]

[Handwritten signature]

ASL SANITARIA LOCALITÀ ROMA 5
TIVOLI



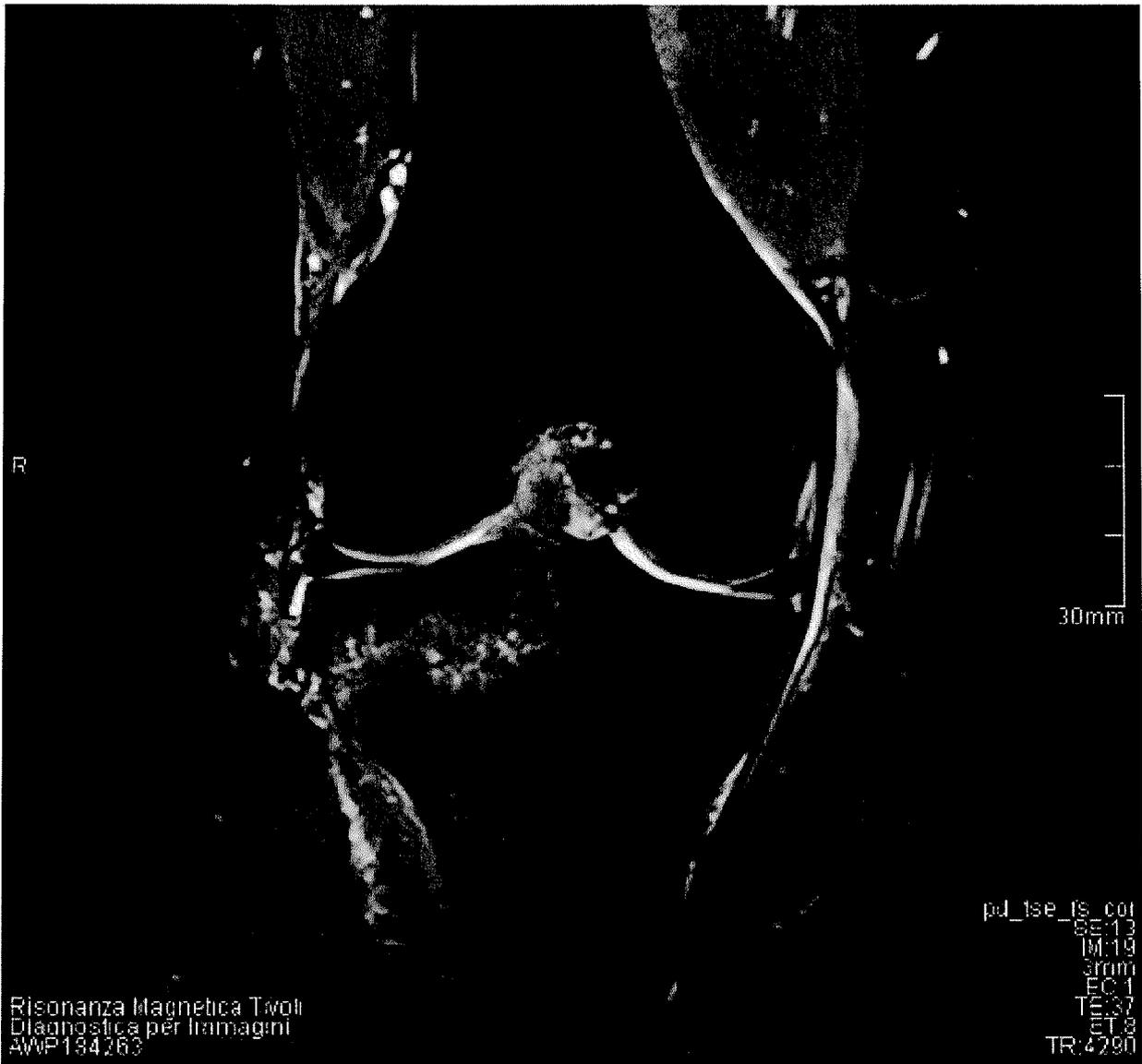

AZIENDA SANITARIA LOCALE ROMA
TWOLI

Pagina 10 di 32

This block contains a circular stamp from the Azienda Sanitaria Locale Roma Twoli, two handwritten signatures, and the page number 'Pagina 10 di 32'.



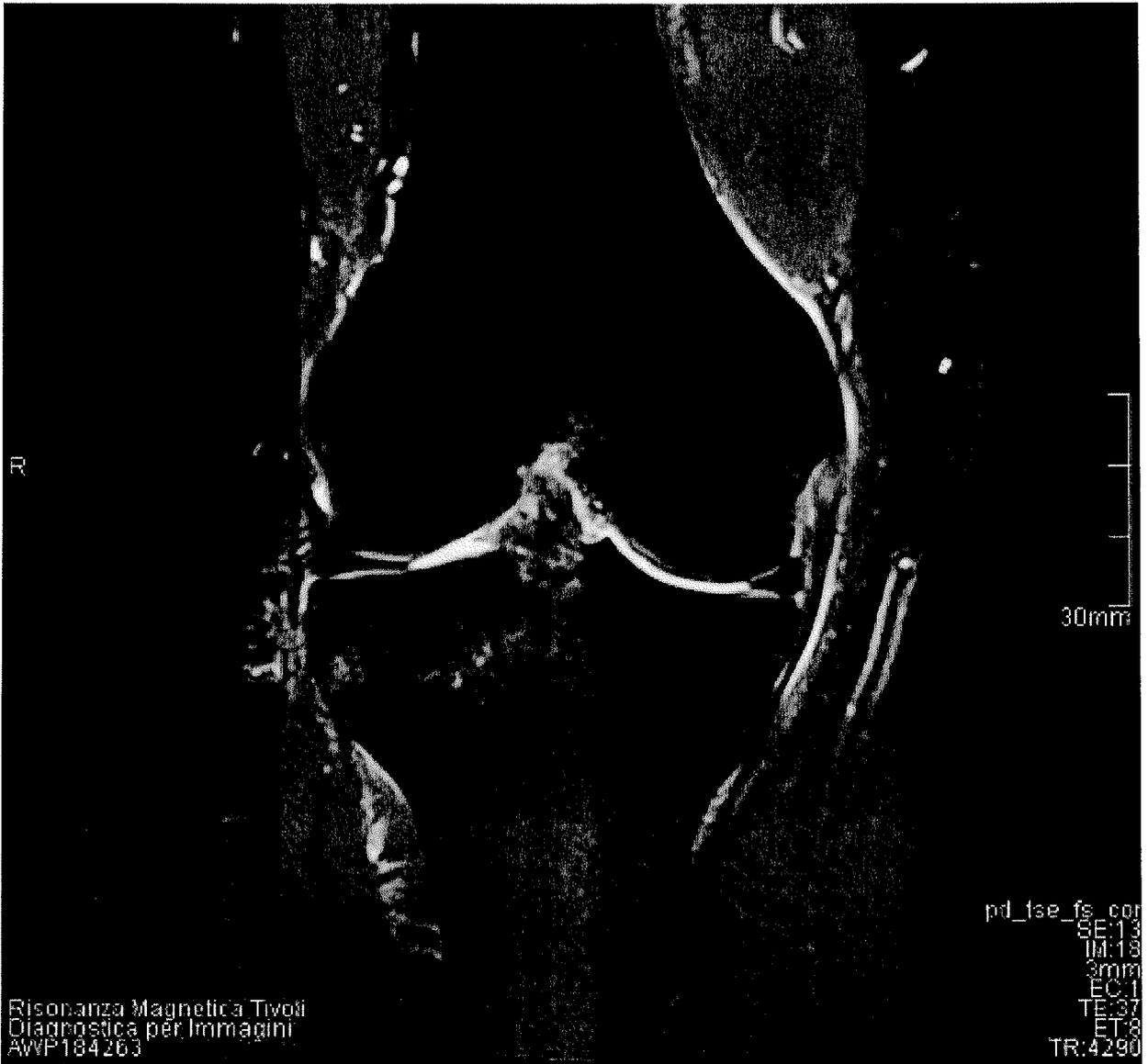

POX

[Signature]

[Signature]

ASL SANITARIA LOCALE ROMA 5
TIVOLI



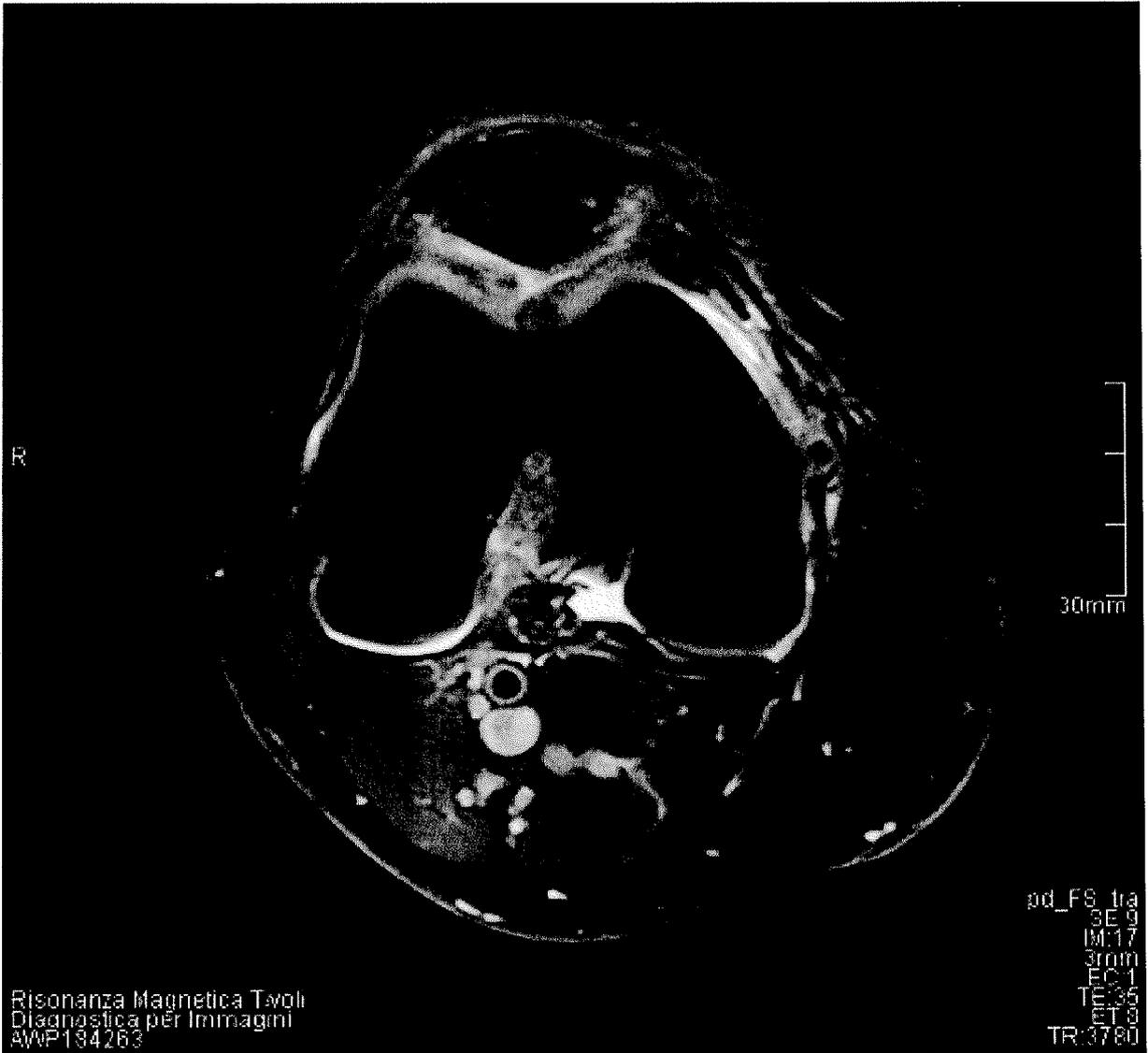

- A esito distrattivo lcm
- B frattura piatto tibiale-esito distrattivo lcm-lesione meniscale
- C rottura lca
- D frattura di rotula

5) Uomo di 55 anni. Alvo chiuso a feci e gas da 4 giorni

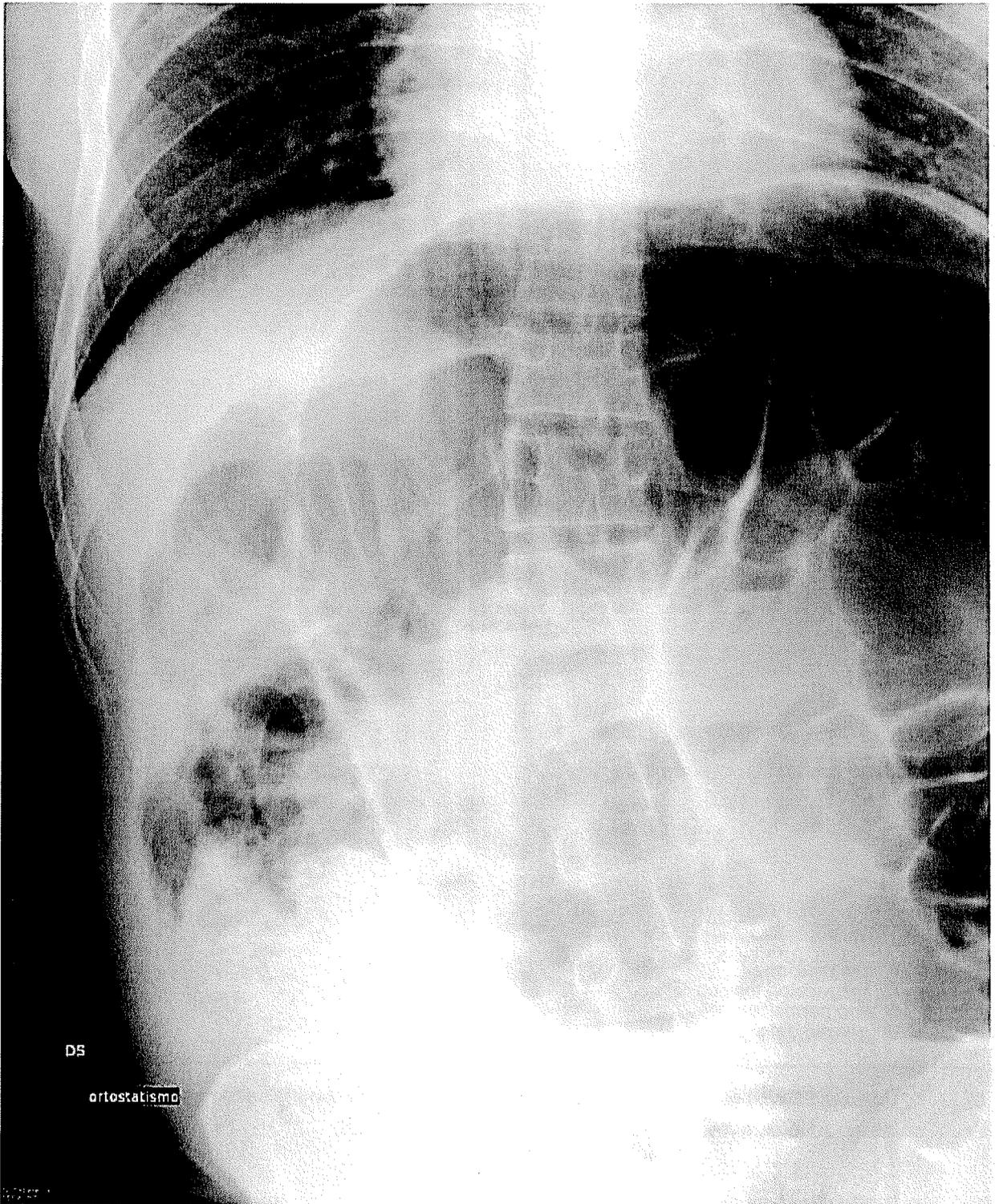

DS

ortostatismo



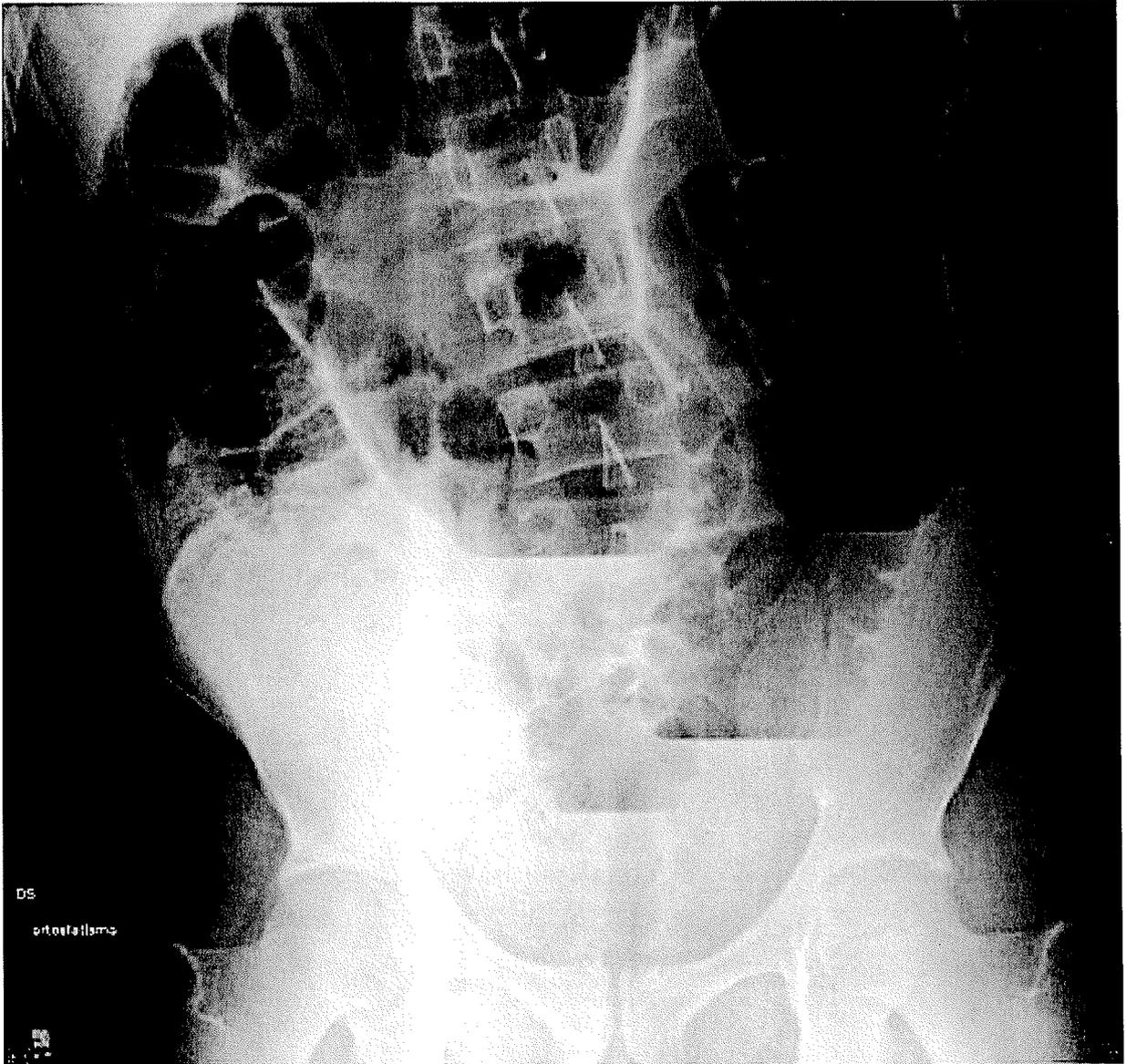

- A perforazione
- B megacolon tossico
- C ileo paralitico
- D volvolo del sigma

6) Uomo di 38 anni giunge in Pronto Soccorso per dolore in ipocondrio destro associata a febbre elevata con brivido scuotente

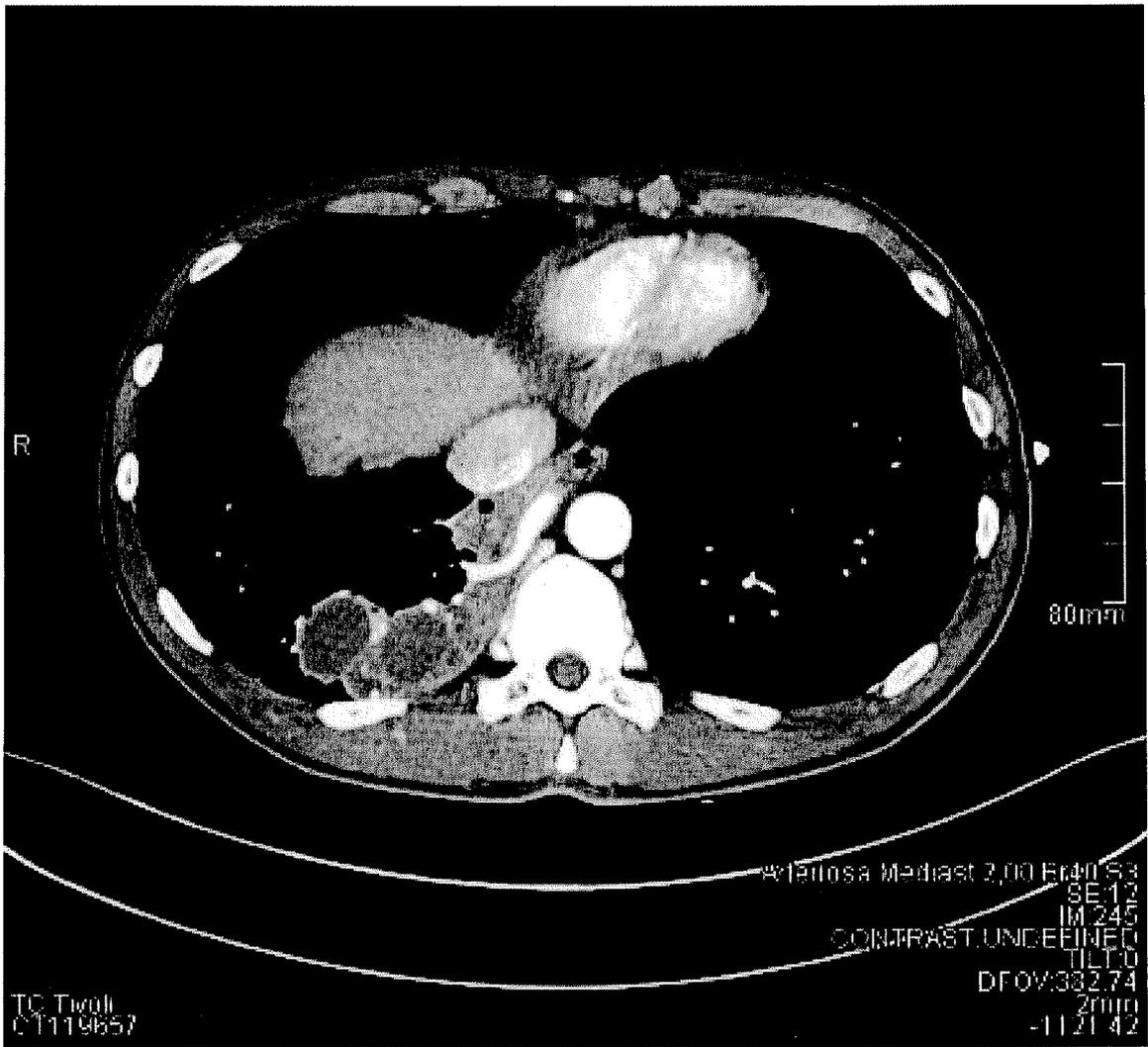

[Handwritten signature]

[Handwritten signature]

AZIENDA SANITARIA LOCALE
TIVOLI
ROMA



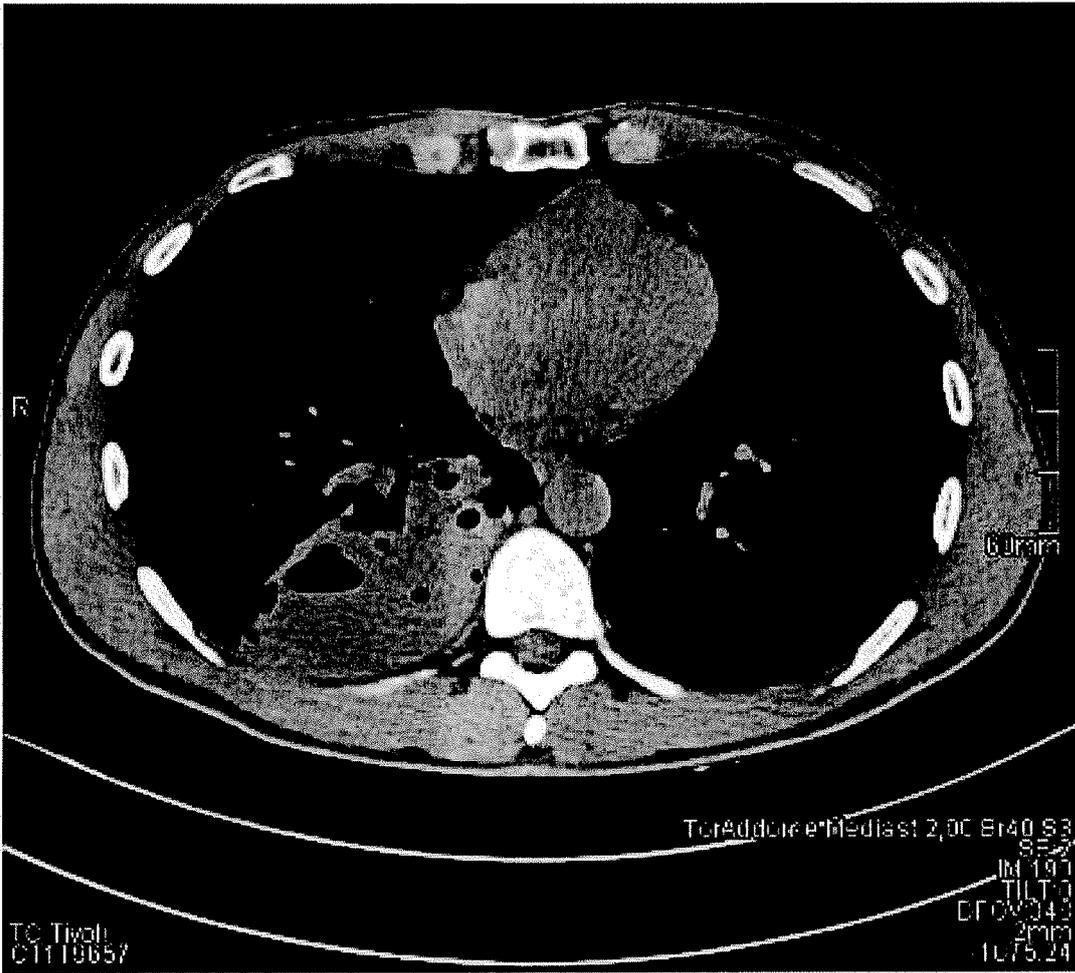

A handwritten signature in black ink, appearing to be a stylized name.

A second handwritten signature in black ink, appearing to be a stylized name.

TC TORACE SENZA E CON MDC



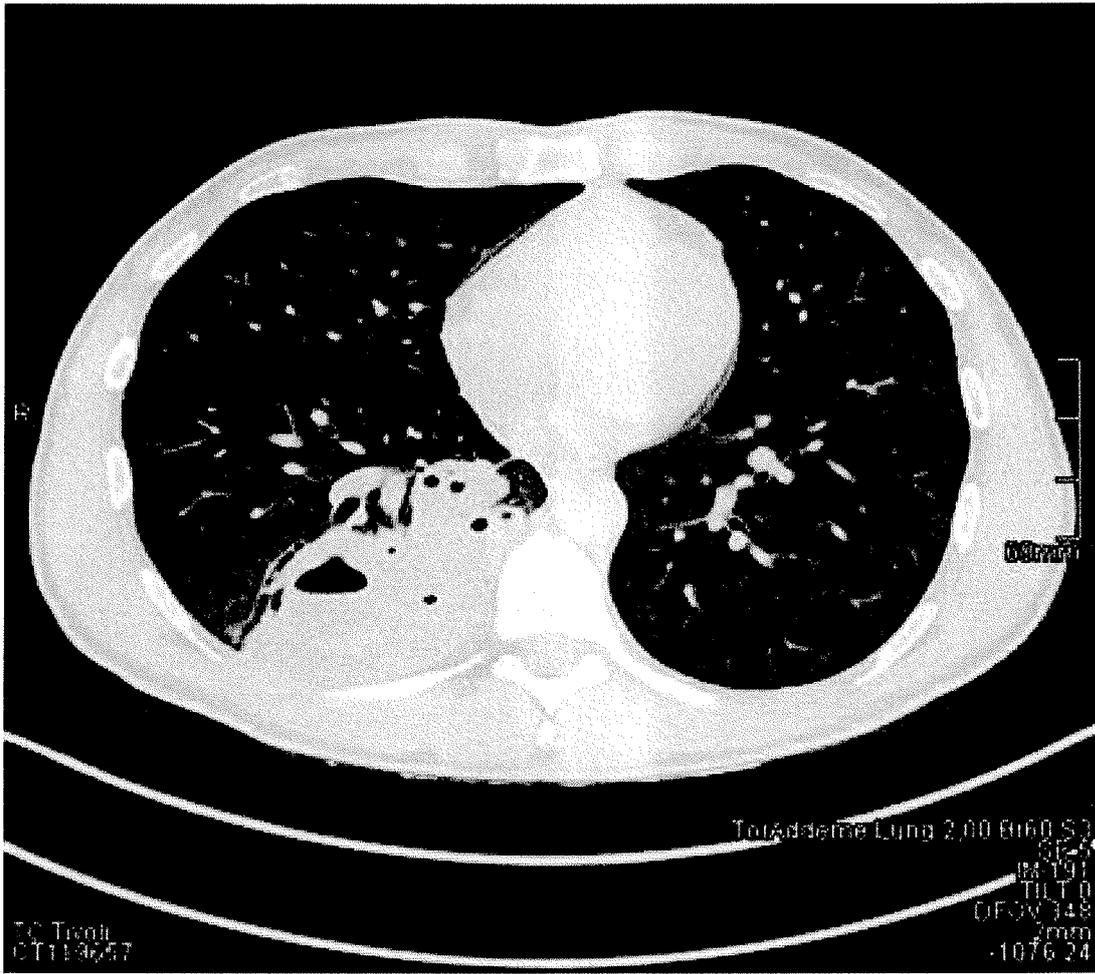

[Handwritten signature]

[Handwritten signature]

ASL SANITARIA LOCALITÀ
TIVOLI
ROMA 5



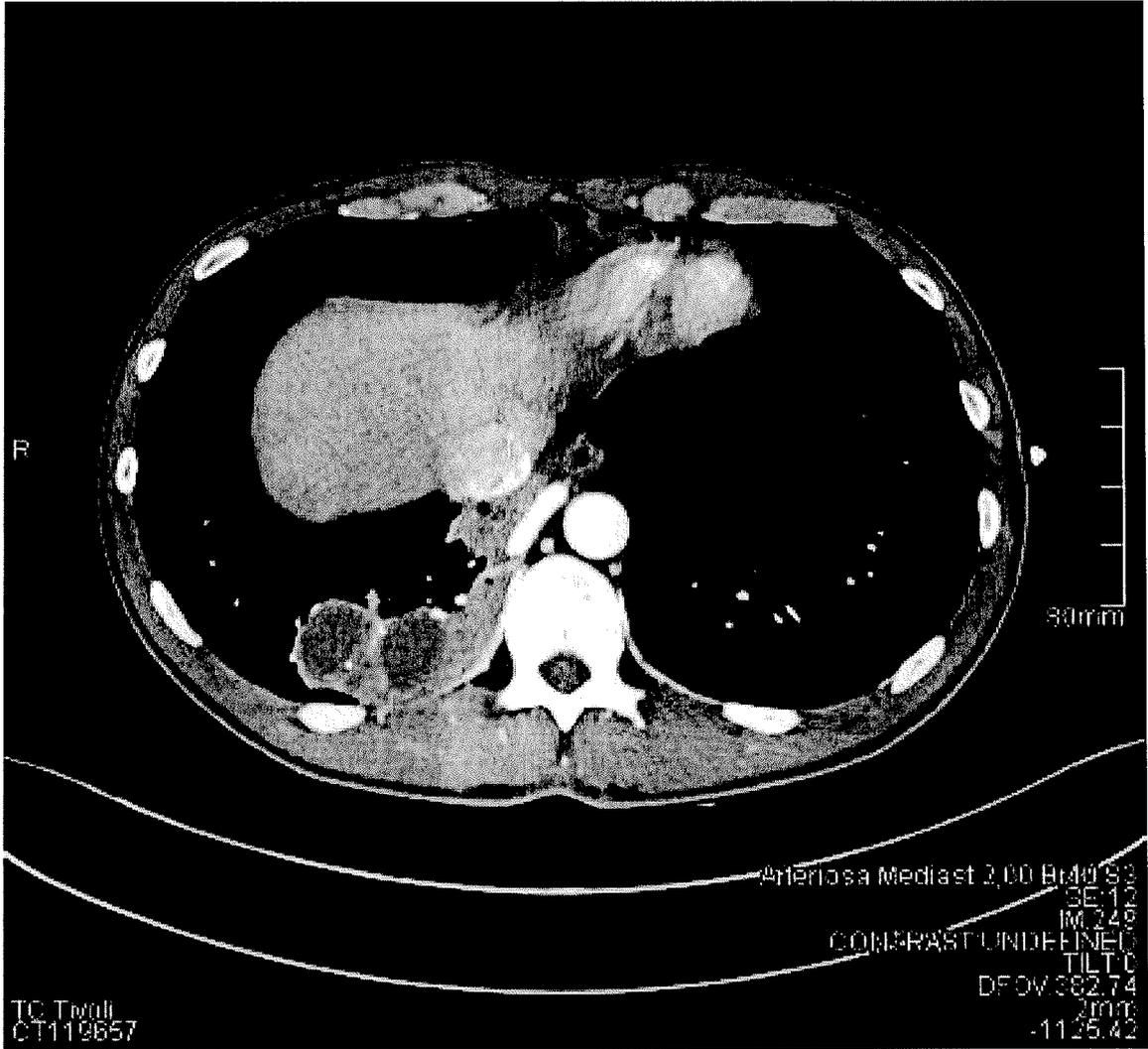

TC Tivoli
CT112657

Arteriosa Mediast 2.00 Arm 83
SE: 10
IM: 246
CONTRAST: UNDEFINED
TILT: 0
DFOV: 382.74
Z: 100
-1125.42





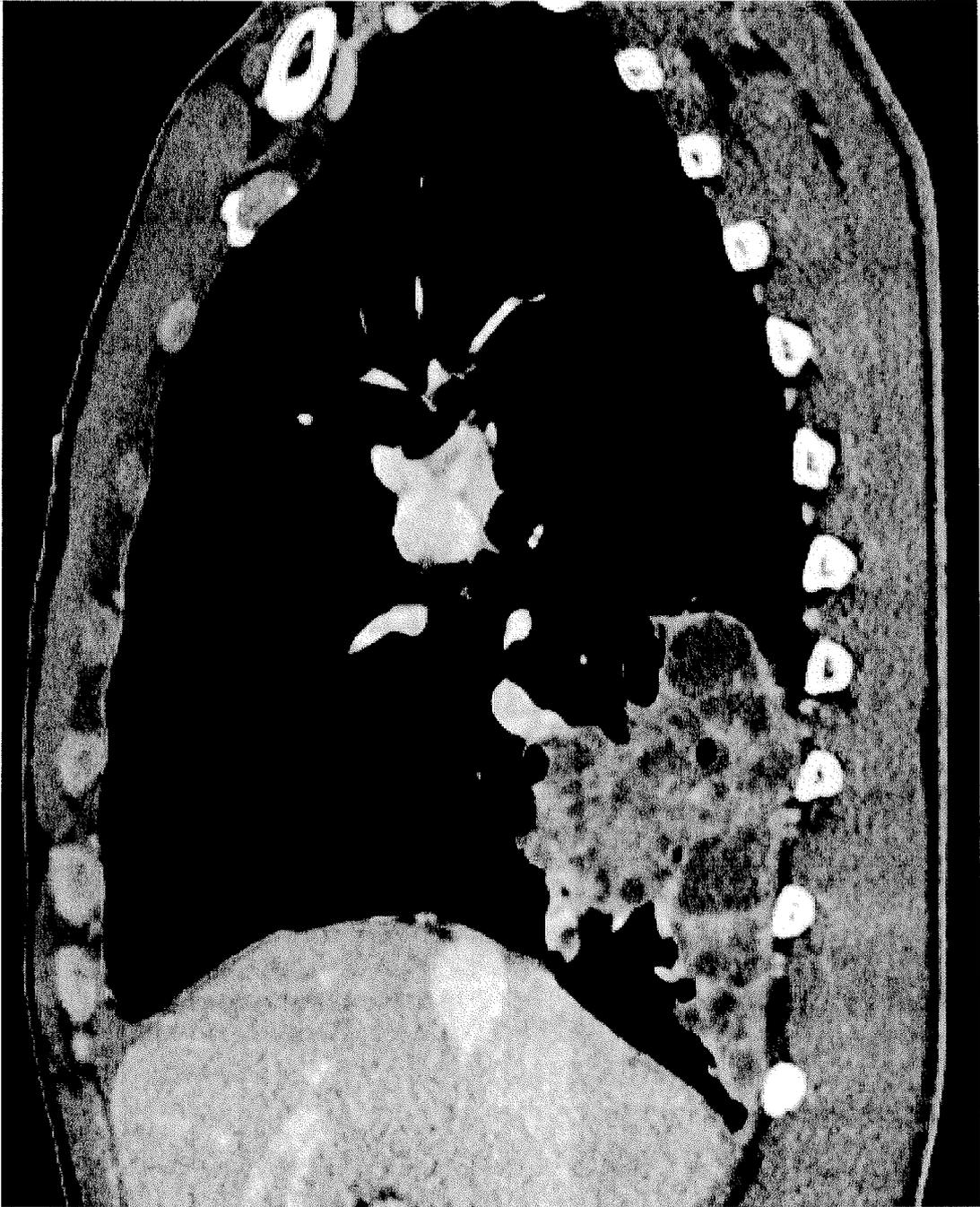

[Handwritten signature]

[Handwritten signature]

AGENZIA SANITARIA LOCALE
TIVOLI

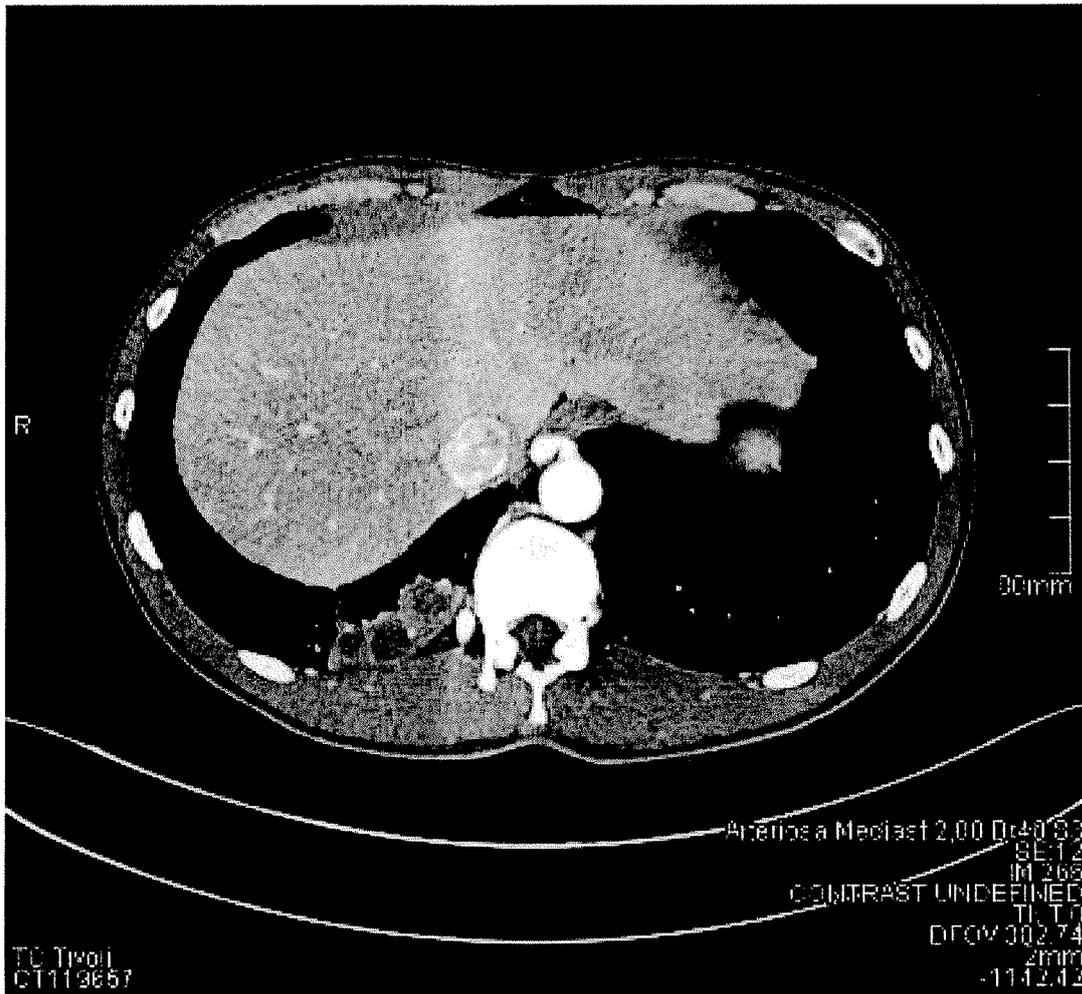

- A tbc
- B polmonite lobare
- C cancro ascesso
- D sequestro polmonare intralobare

7) Donna di 54 anni giunge in Pronto Soccorso per algia in fianco sinistro e fossa iliaca sinistra, irradiata posteriormente; all' E.O. addome trattabile e dolente in corrispondenza dei punti ureterali superiore e medio a sinistra, manovra di Giordano positiva a sinistra.



TC CON MDC



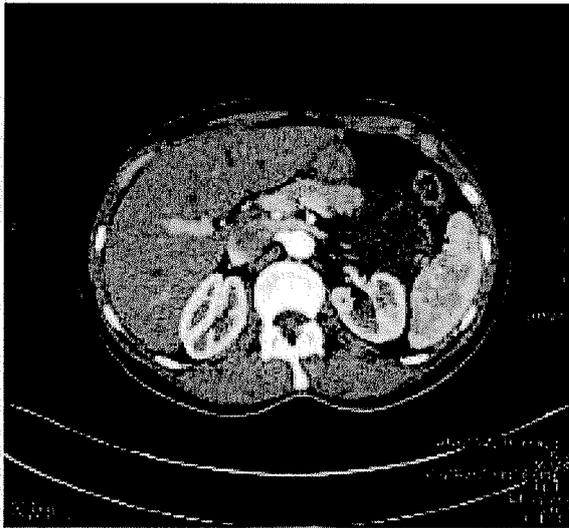

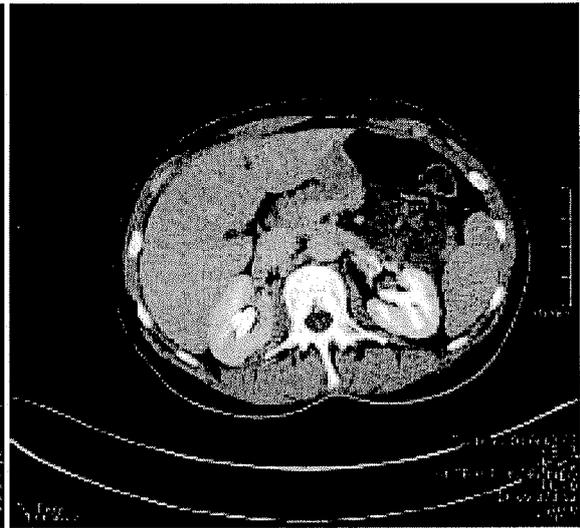

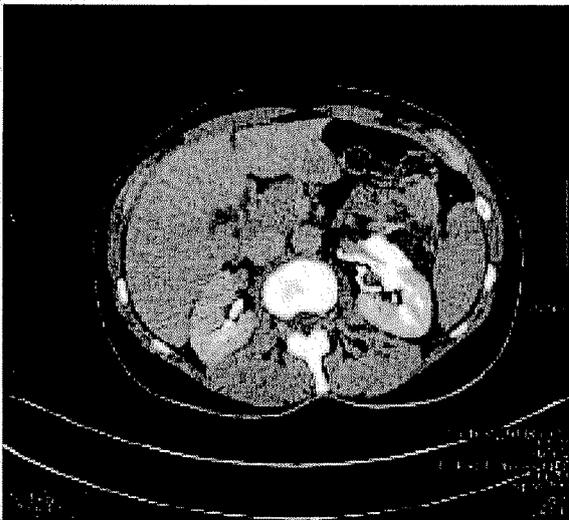

TC SENZA MDC



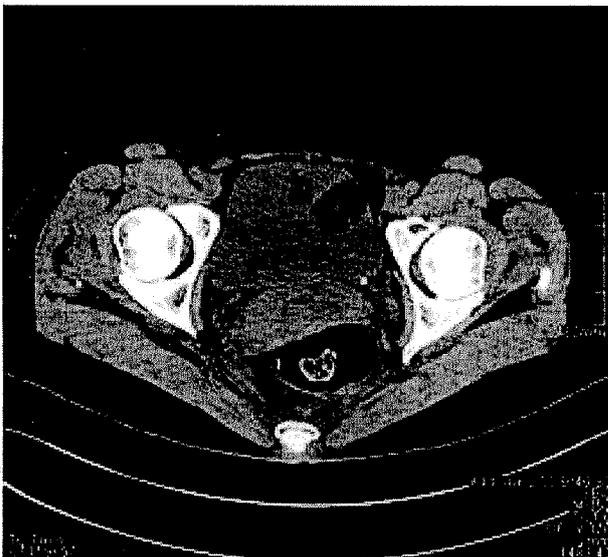

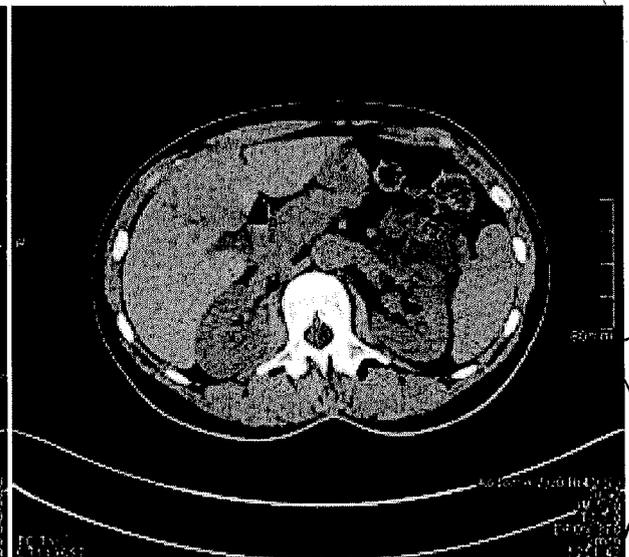

[Handwritten signature]

[Handwritten signature]

[Handwritten signature]



- A peritonite stercoracea
- B rottura splenica
- C bileperitoneo
- D urinoma

8) Donna di 62 anni, con linfadenopatie laterocervicali associate a febbre e sudorazioni notturne.



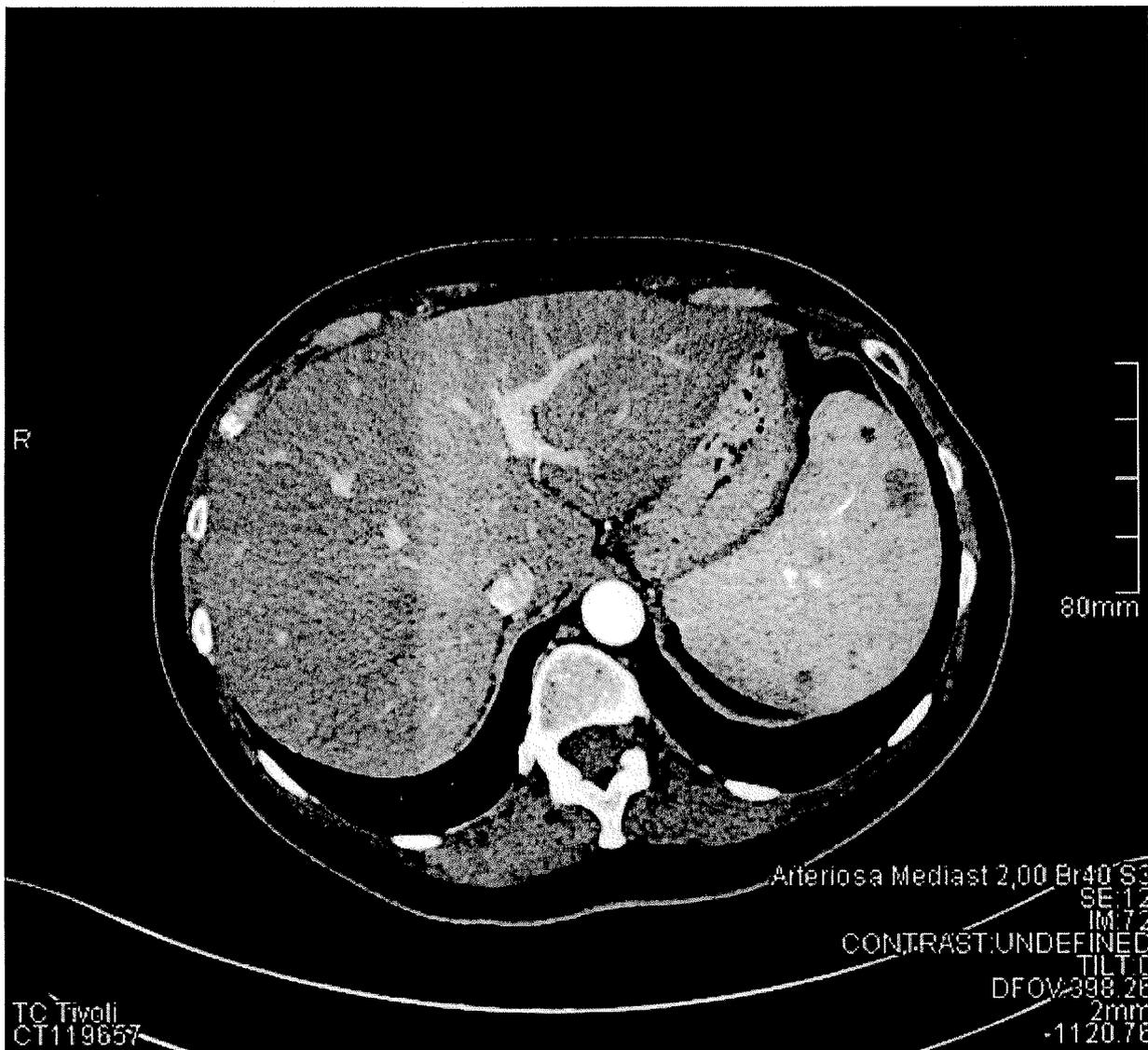

AZIENDA OSPEDALIERA
UNIVERSITARIA LOCALE
TIVOLI
* AZIENDA *
US

[Handwritten signature]



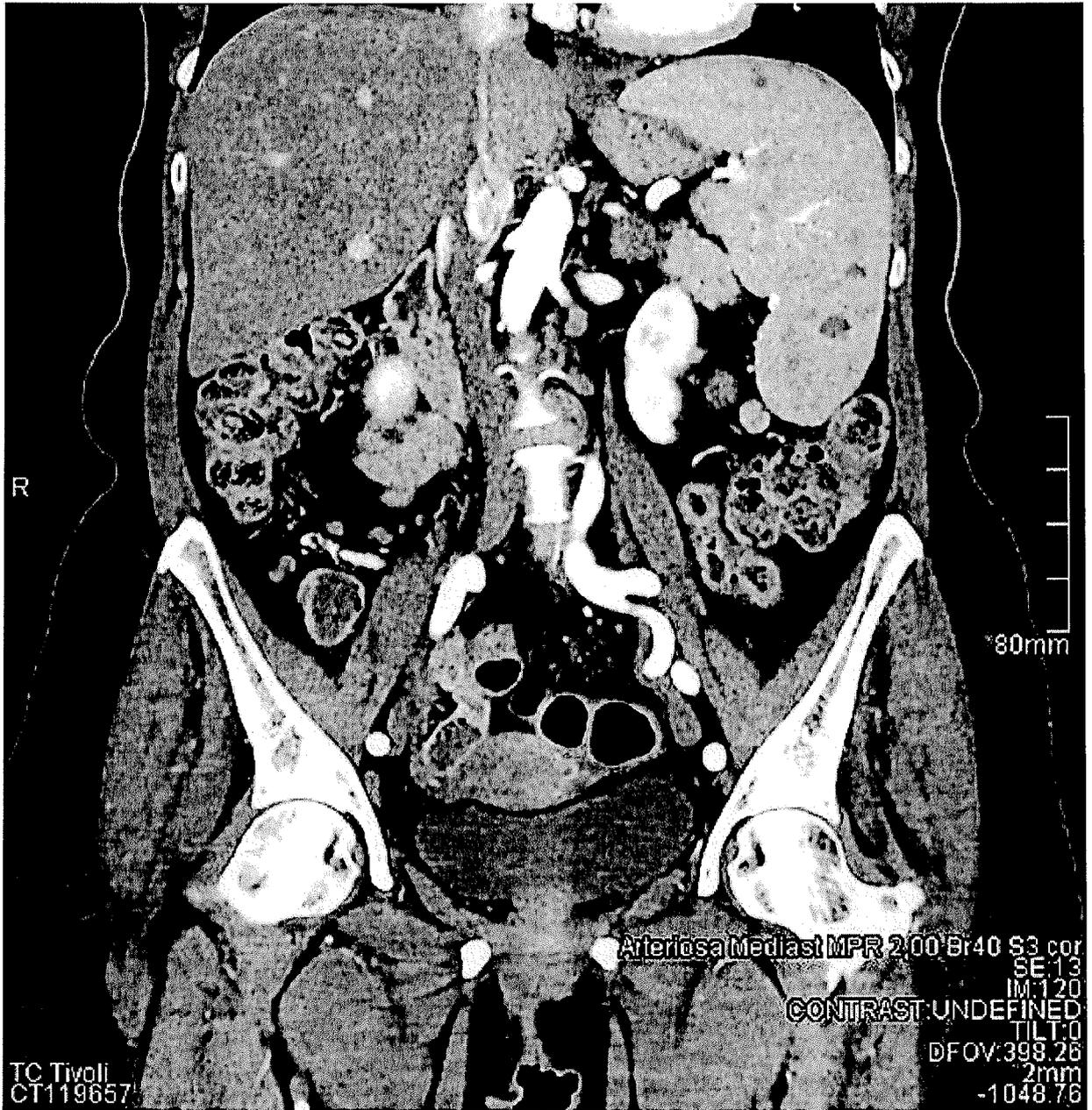

Handwritten signatures and a circular stamp from the Azienda Sanitaria Locale Tivoli.

ASL TIVOLI



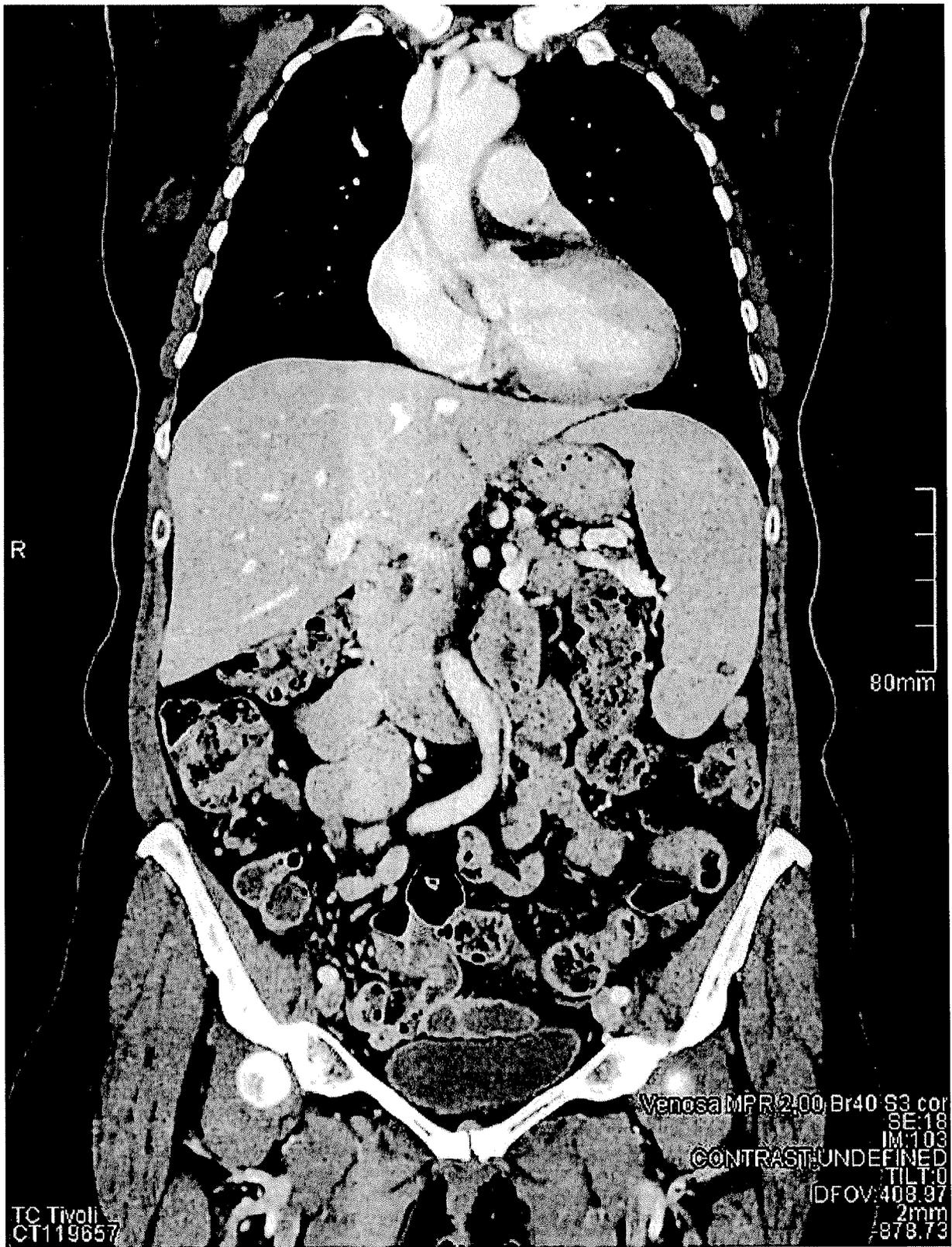

- A linfoma splenico
- B linfangiomatosi multipla
- C sarcoidosi
- D mononucleosi

9) Uomo di 89 anni giunge in Pronto Soccorso per dolore in ipocondrio destro e febbre con brivido scuotente

AZIENDA LOCALE SANITARIA TIVOLI

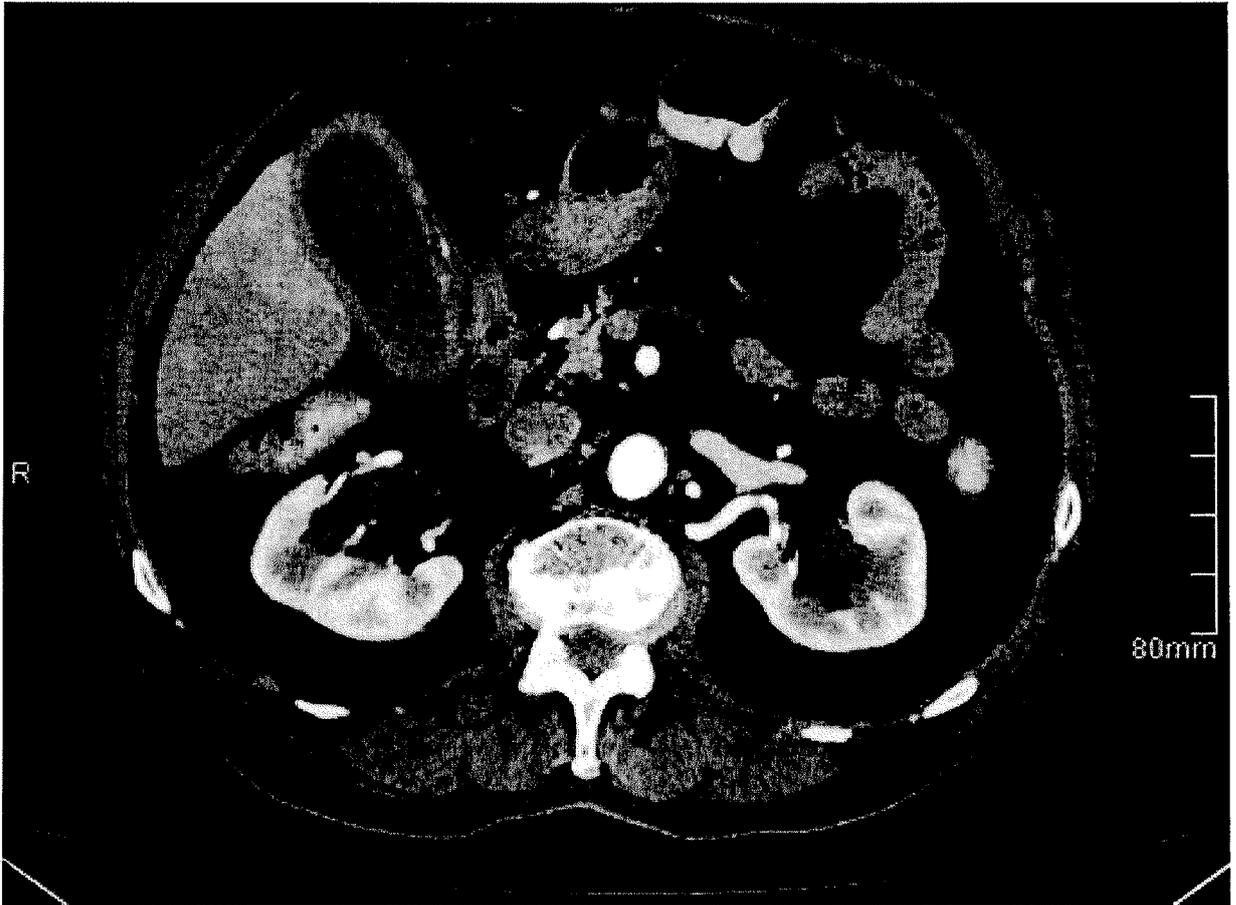

[Handwritten signature]

[Handwritten signature]

[Handwritten signature]

AZIENDA SANITARIA LOCALE ROMA 5
TIVOLI



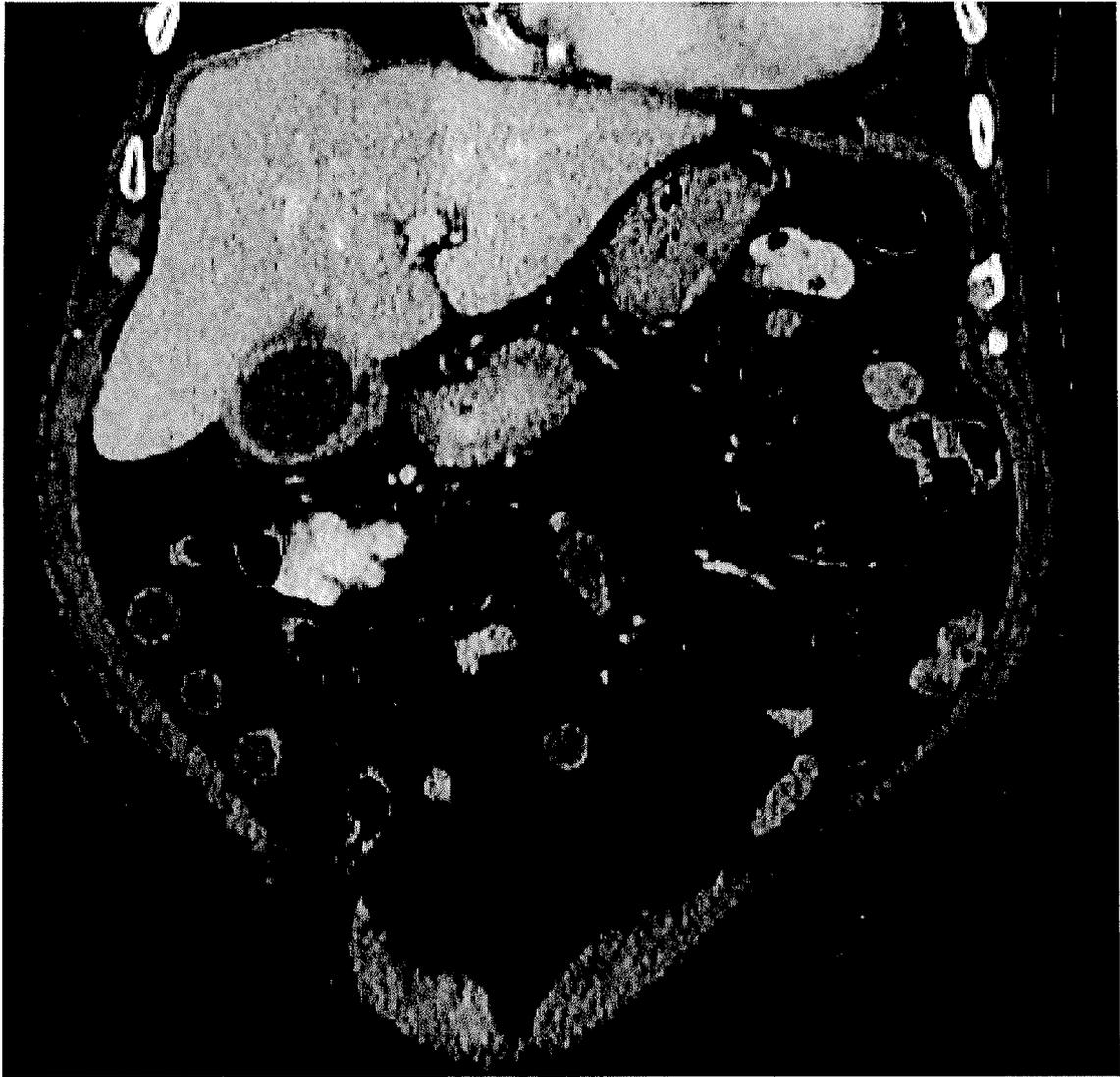

[Handwritten signature]

[Handwritten signature]

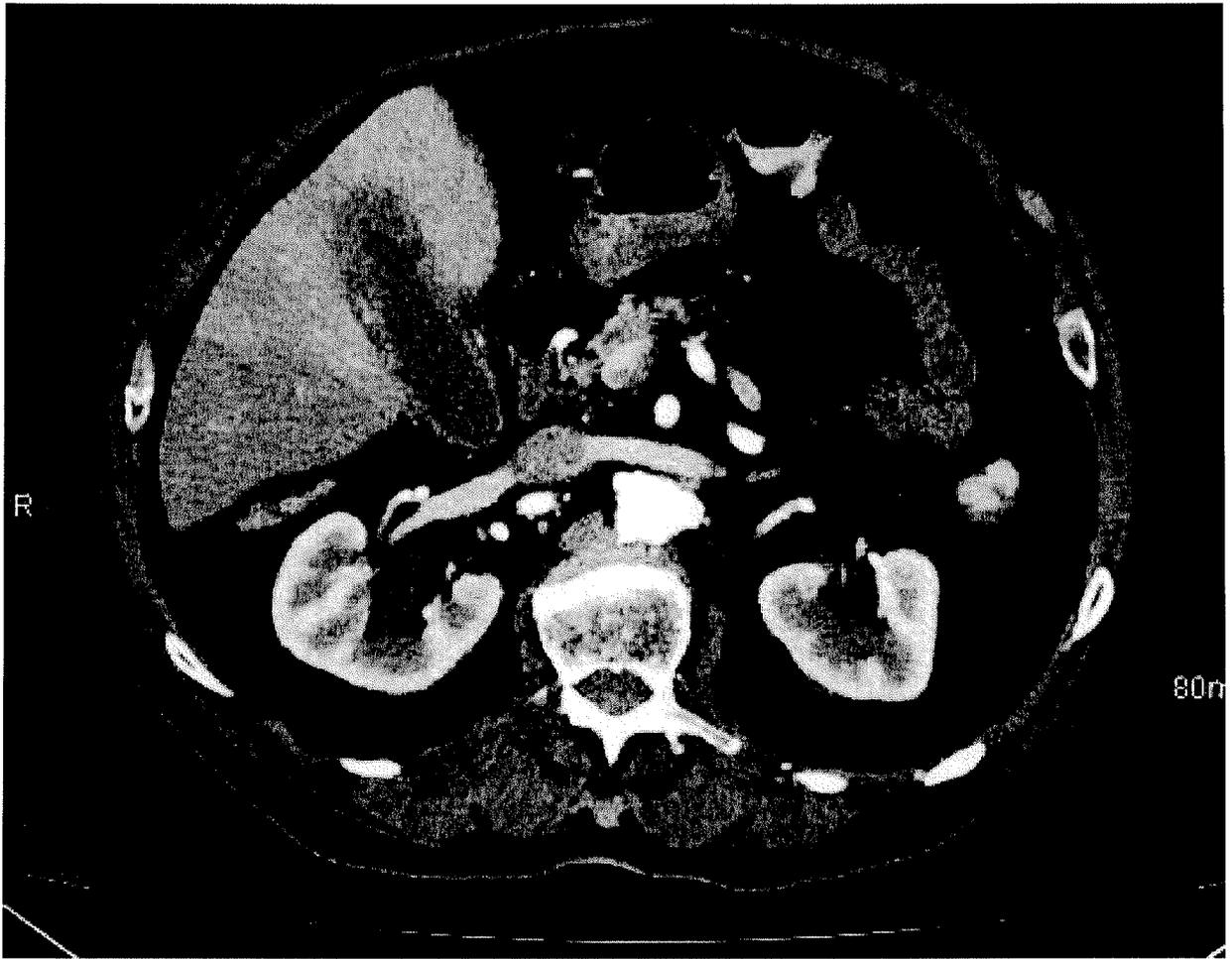

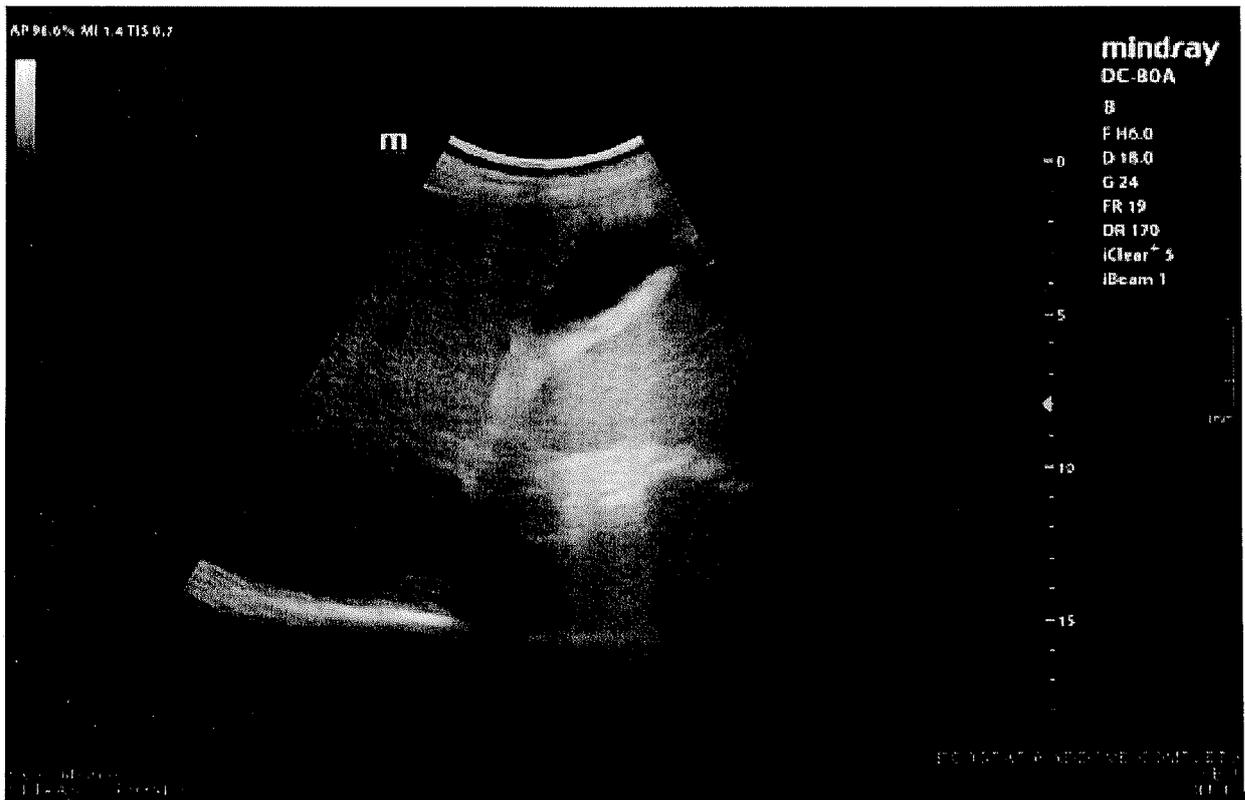

[Handwritten signature]



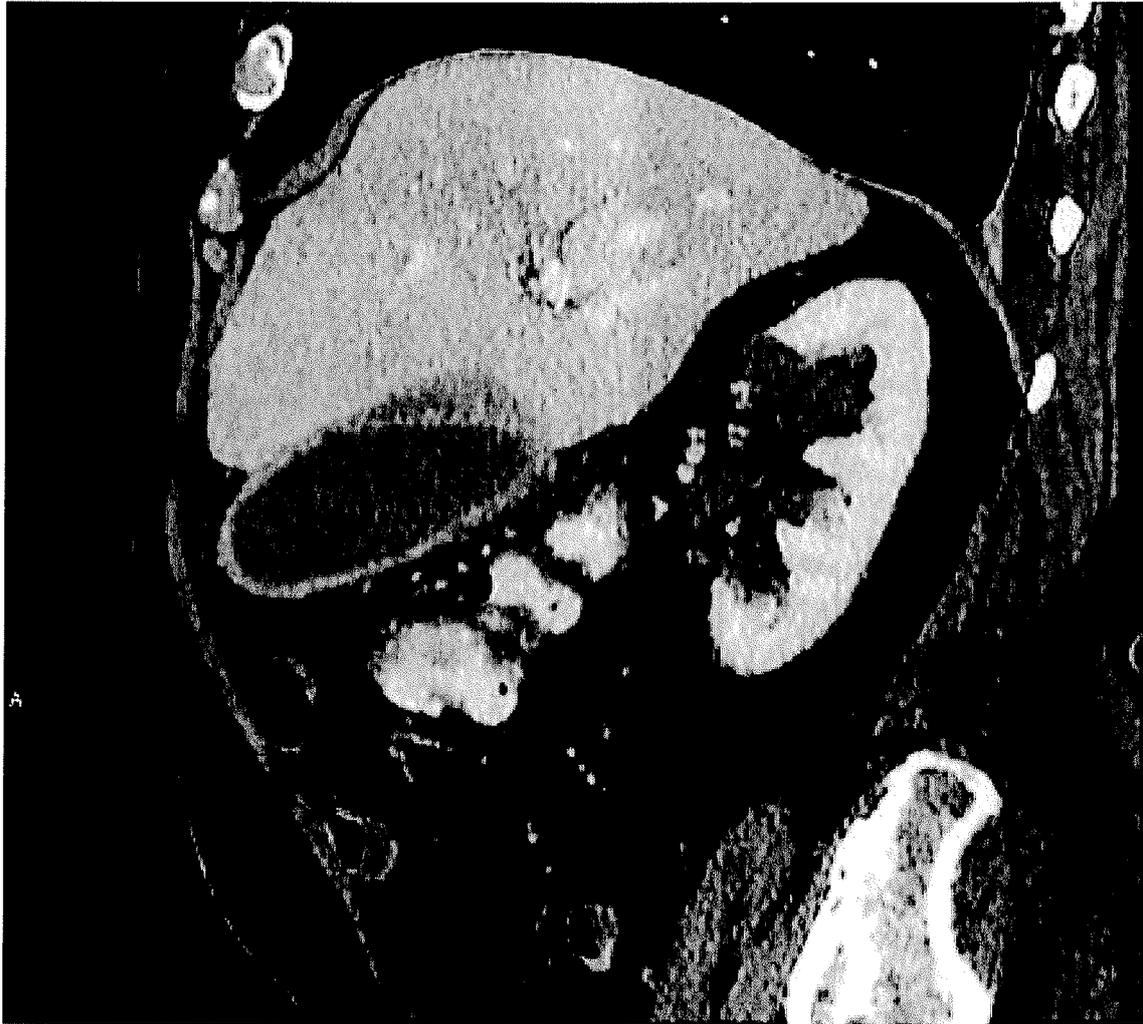

- A colecistite acuta perforata
- B cancro ascesso della colecisti
- C colangite
- D colecistite acuta con ascessualizzazione di parete

10) Donna di 50 anni che lamenta addominalgie croniche diffuse, prevalenti ai quadranti addominali inferiori.

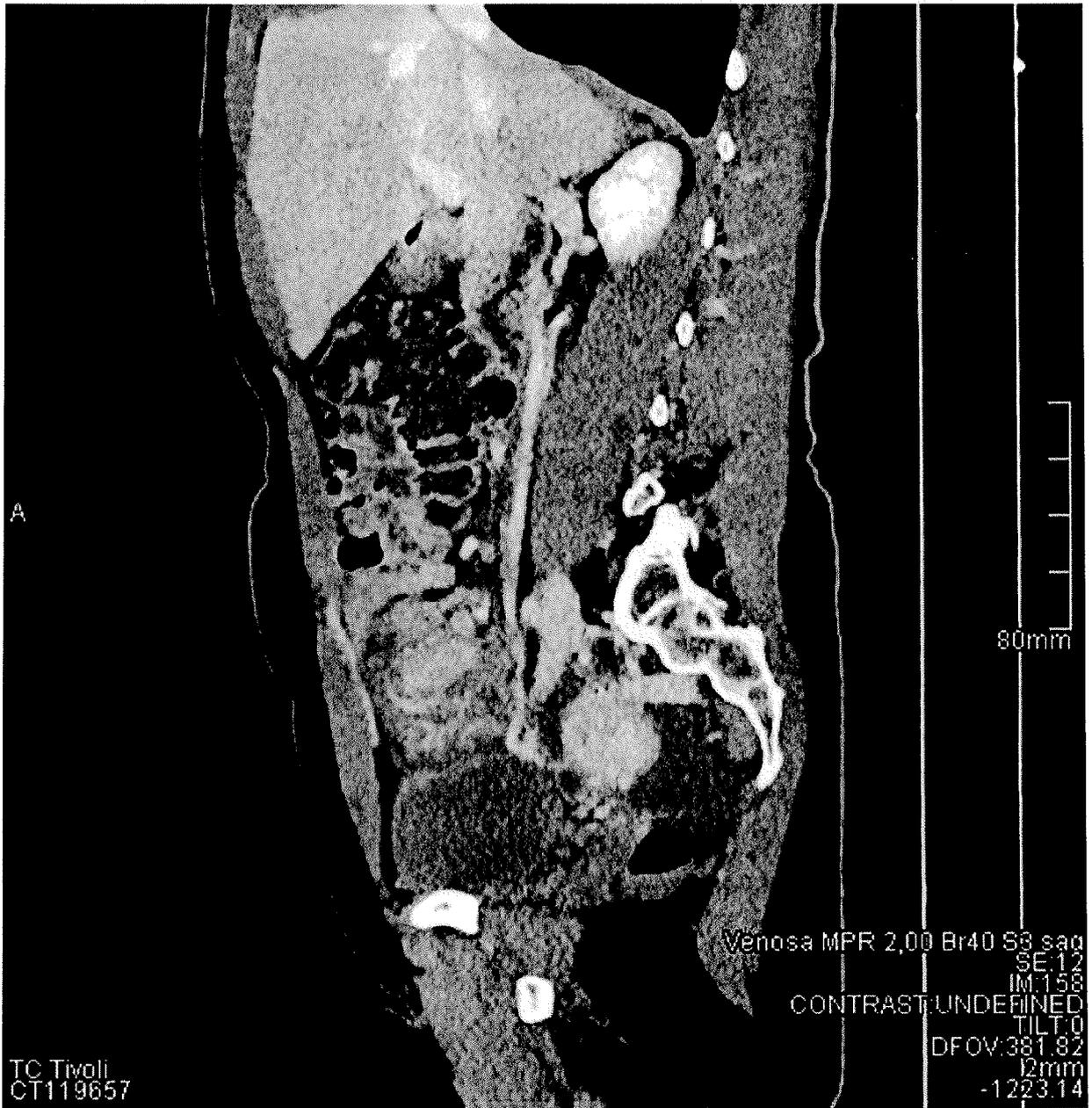

[Handwritten signature]

[Handwritten signature]



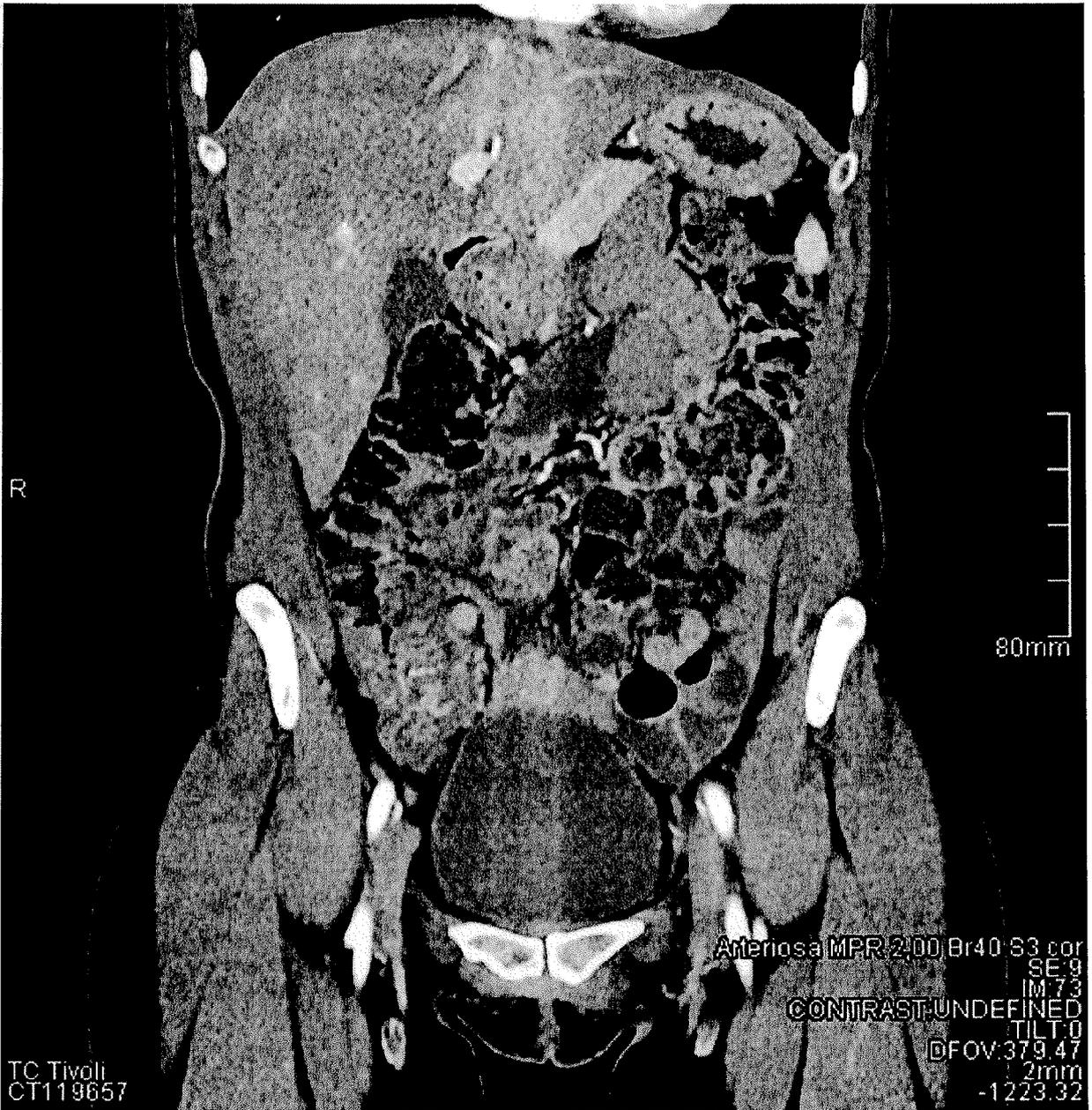

[Handwritten signatures]

ASL SANITARIA LOCALE
TIVOLI
* 5



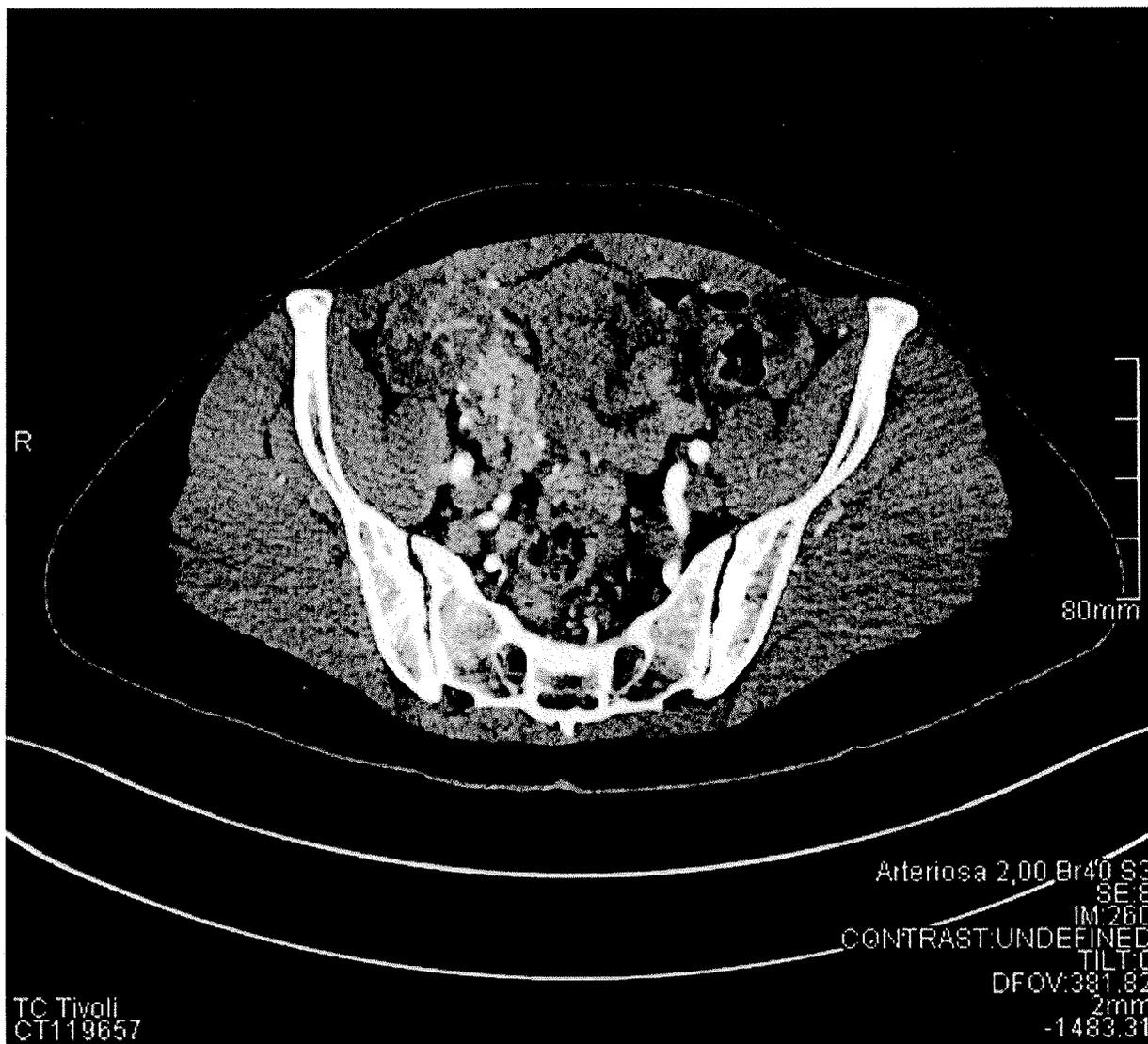

- A salpingite
- B morbo di crohn
- C linfoma
- D cancro dell'ovaio



[Handwritten signature]

[Handwritten signature]

[Handwritten signature]