

BUSTA NON ESTRATTA

Dr. M. M. Sabatelli

DOMANDE CONCORSO PUBBLICO, PER TITOLI ED ESAMI, PER LA COPERTURA A TEMPO PIENO E INDETERMINATO DI N. 16 POSTI DI DIRIGENTE MEDICO - DISCIPLINA RADIODIAGNOSTICA, PER LE SOLE ESIGENZE DELL'ASL ROMA 5 - PROVA PRATICA - BUSTA 3

1) uomo di 60 anni. Trauma del polso



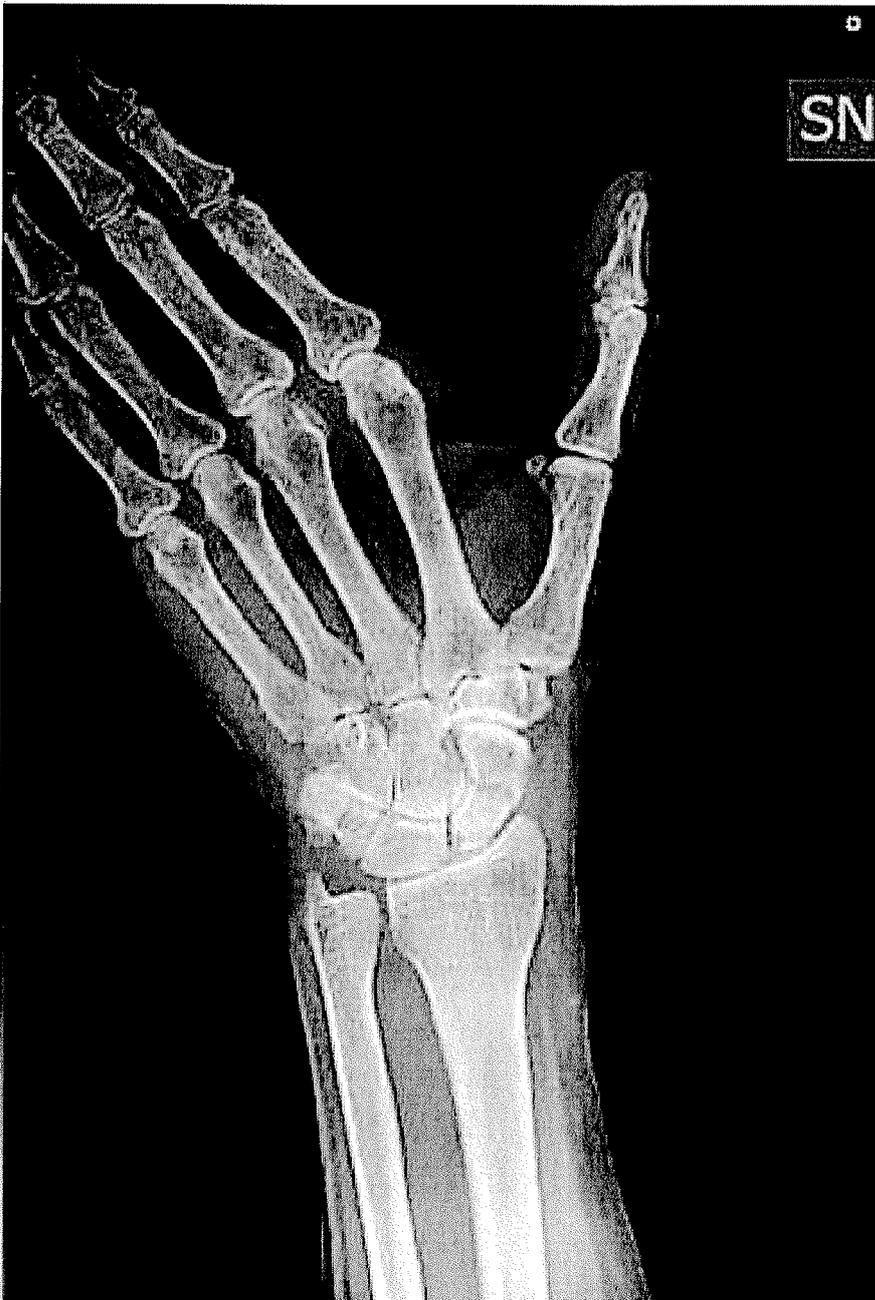

[Handwritten signature]

[Handwritten signature]

ASL ROMA 5
AZIENDA SANITARIA LOCALI
TIVOLI



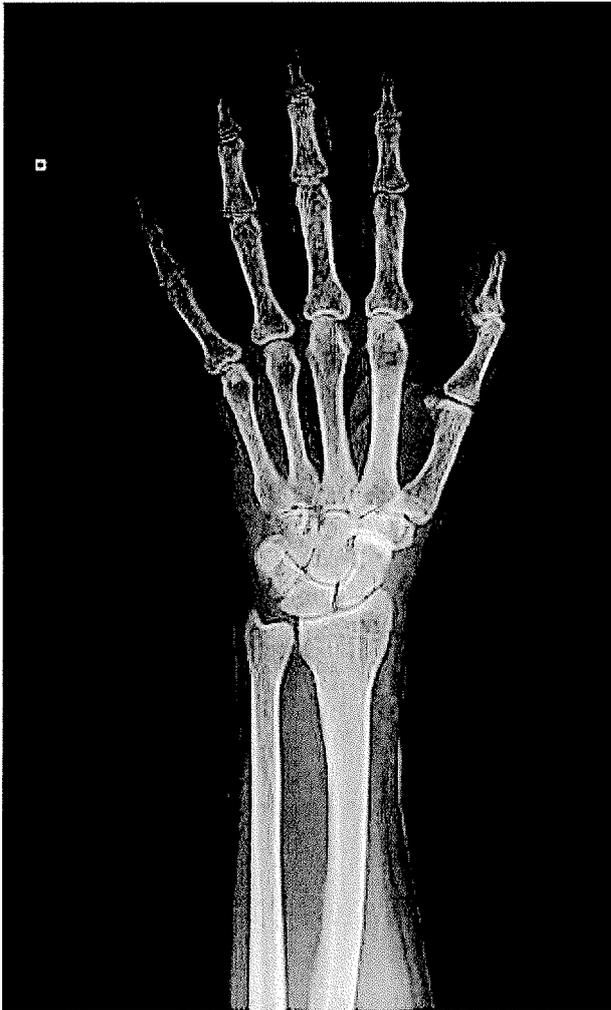

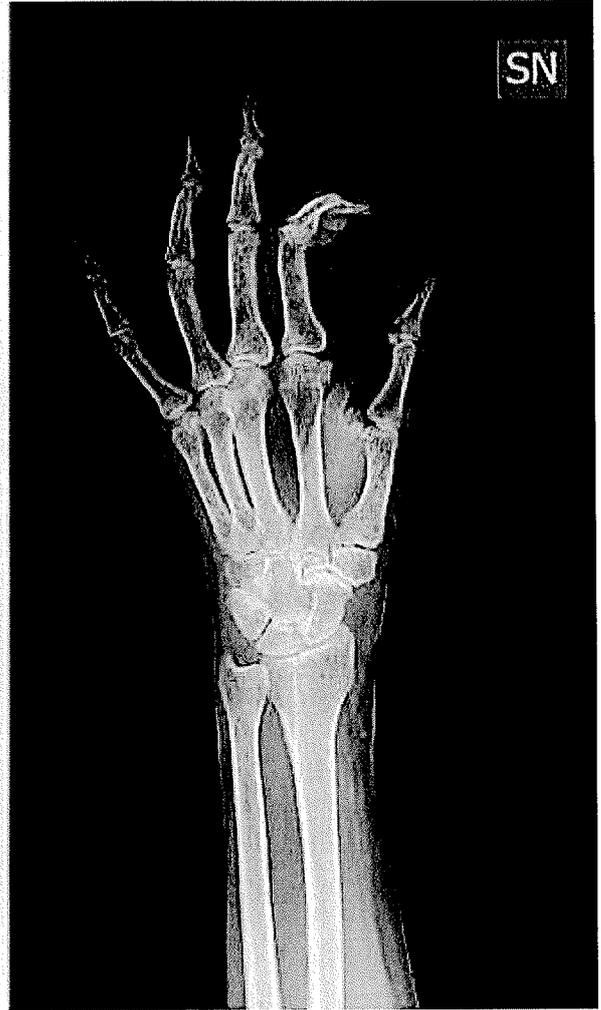

- A negativo
- B osteonecrosi del semilunare
- C frattura intra articolare del radio
- D frattura di scafoide

2) Paziente di 45 anni, mastoplastica additiva 10 anni prima, controllo di routine

[Handwritten signature]

[Handwritten signature]

[Handwritten signature]

*[Circular stamp: AZIENDA SANITARIA LOCALE ROMA 5 * TIVOLI]*



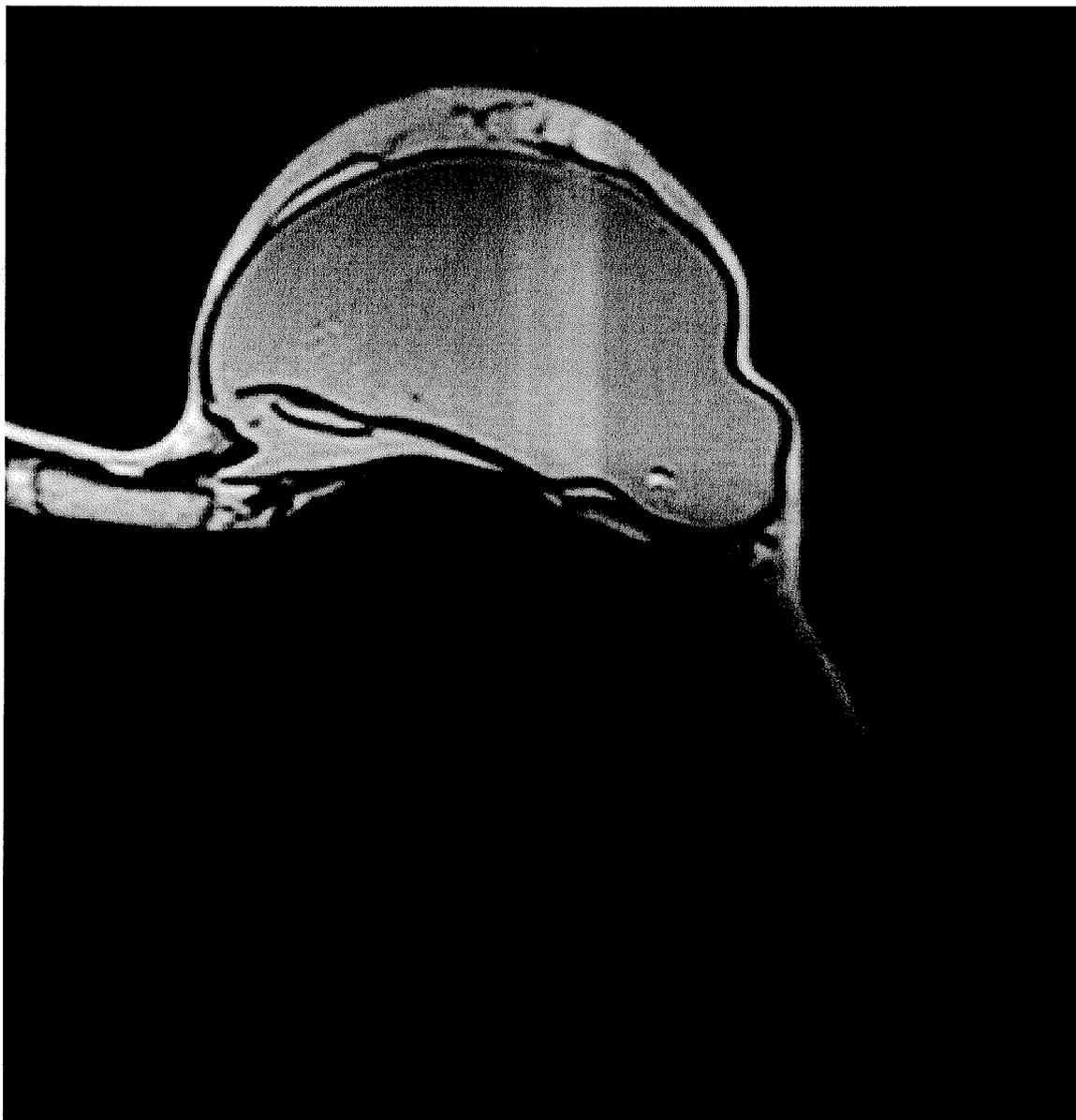

[Handwritten signature]

[Handwritten signature]

AZIENDA SANITARIA LOCALE
TIVOLI



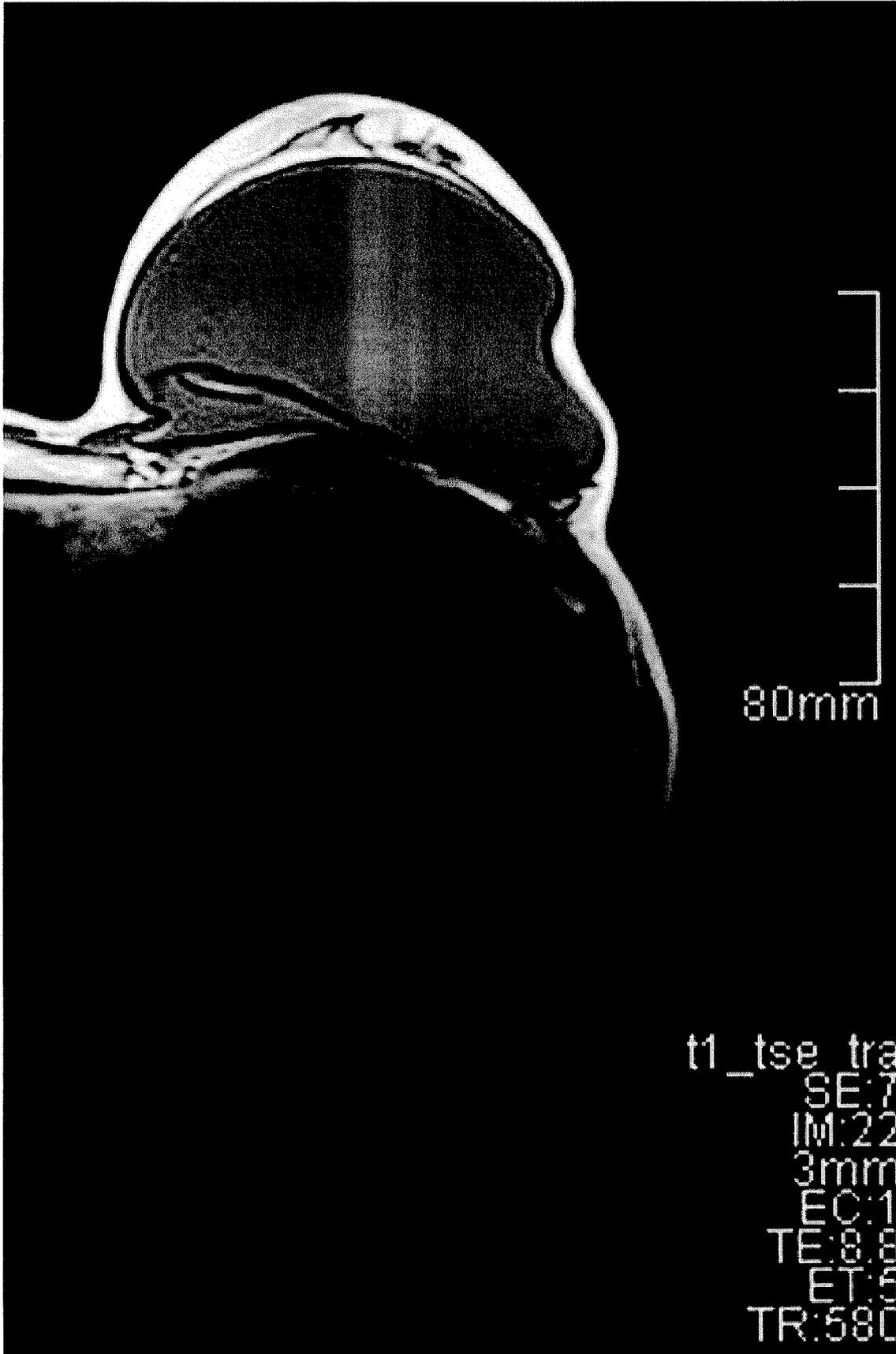

A handwritten signature or mark, possibly a stylized letter 'B' or a similar symbol.



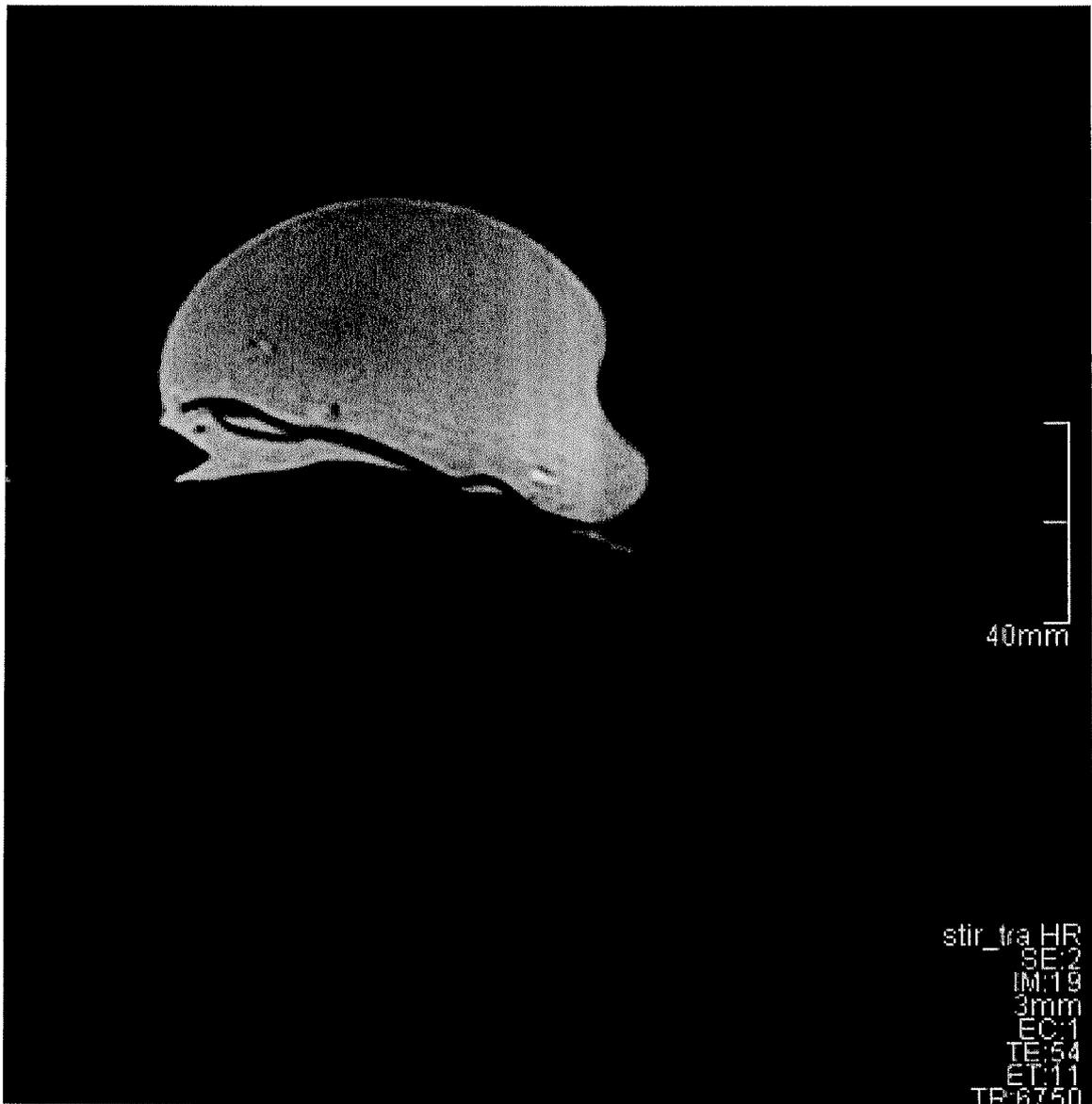

Handwritten signature and a circular stamp. The stamp contains the text: AZIENDA SANITARIA LOCALITÀ MONTE... 1954. There is also a handwritten signature below the stamp.

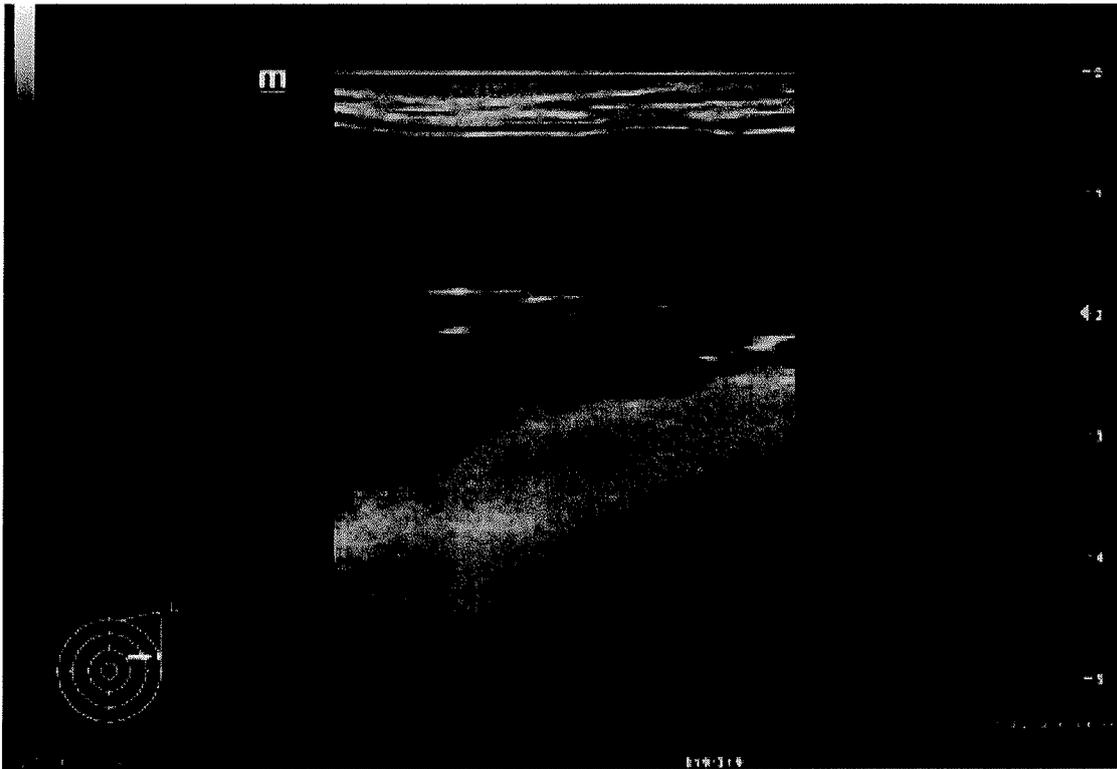

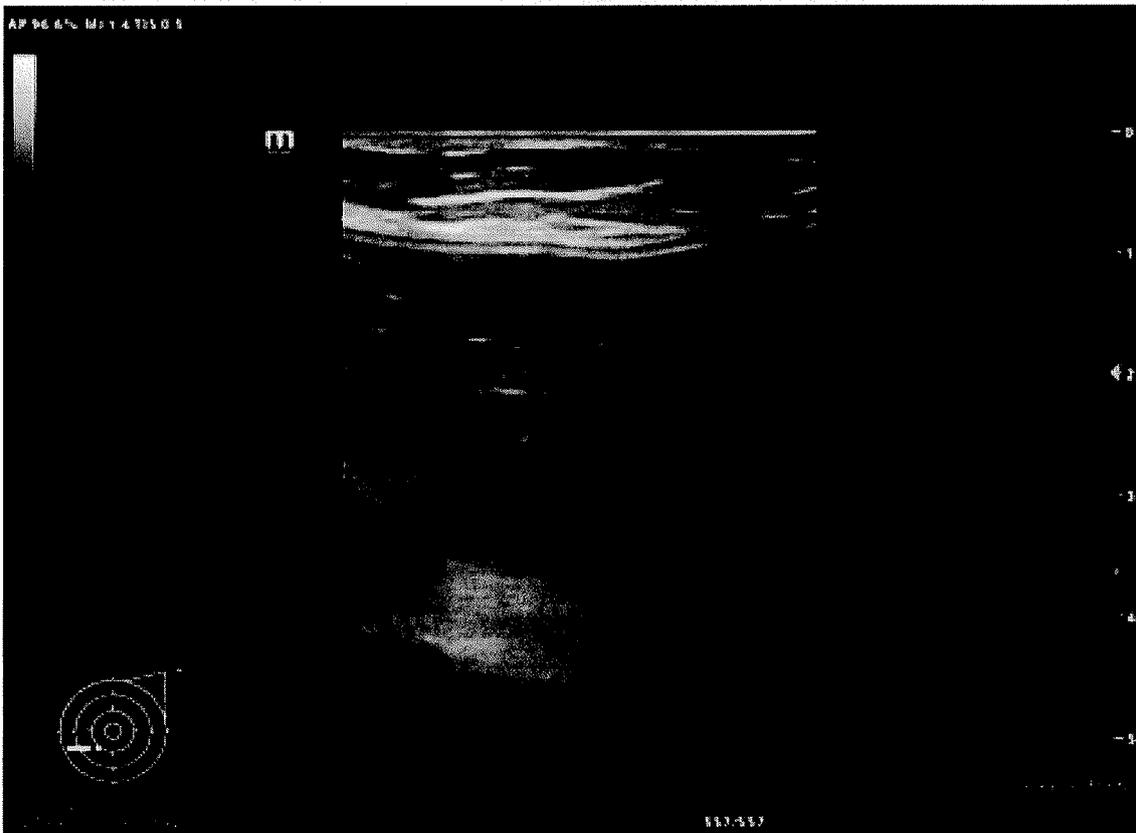

- A infezione protesica
- B recidiva neoplastica su mastectomia
- C ematoma protesico
- D rottura protesica

3) Uomo di 43 anni con riscontro occasionale di formazione ovale ipodensa in un TC facciale eseguita con

quesito diagnostico di sinusite. Effettua RM come approfondimento



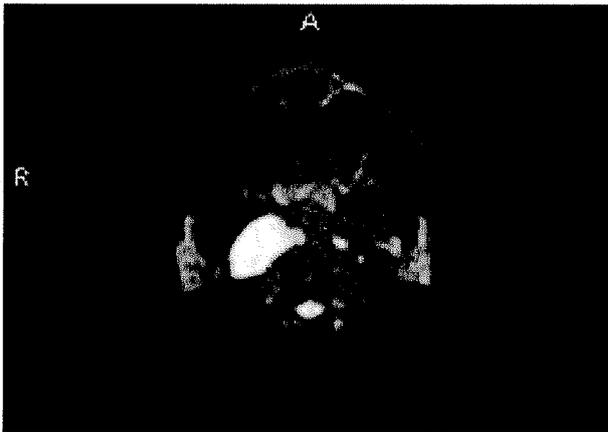

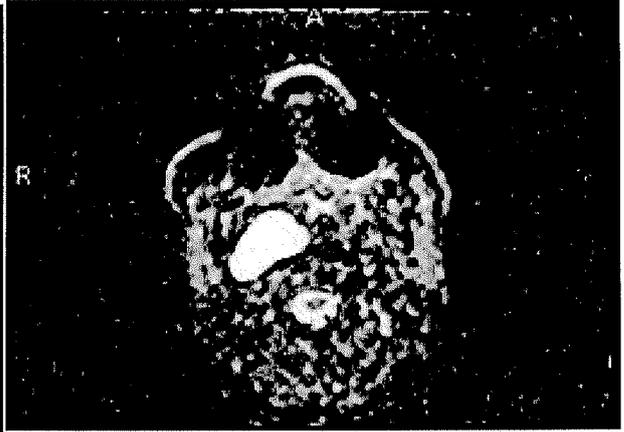

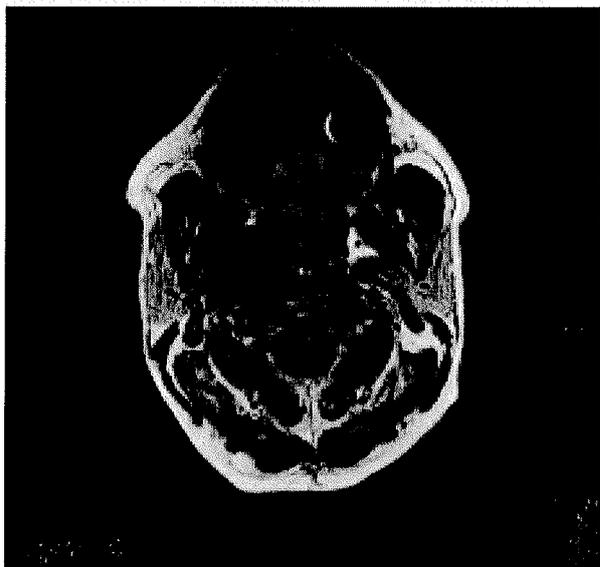

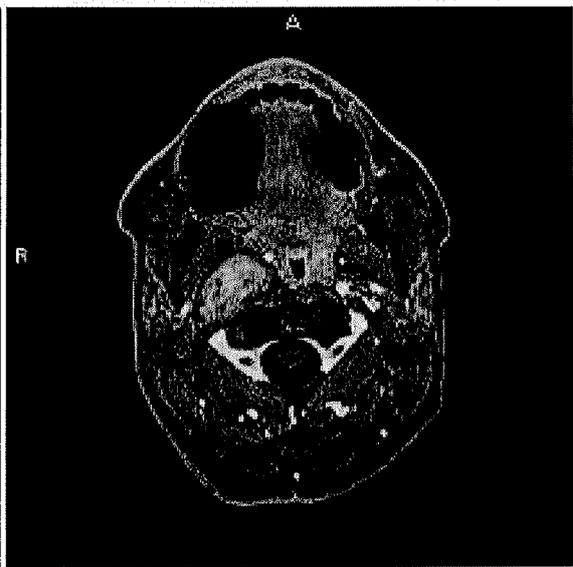

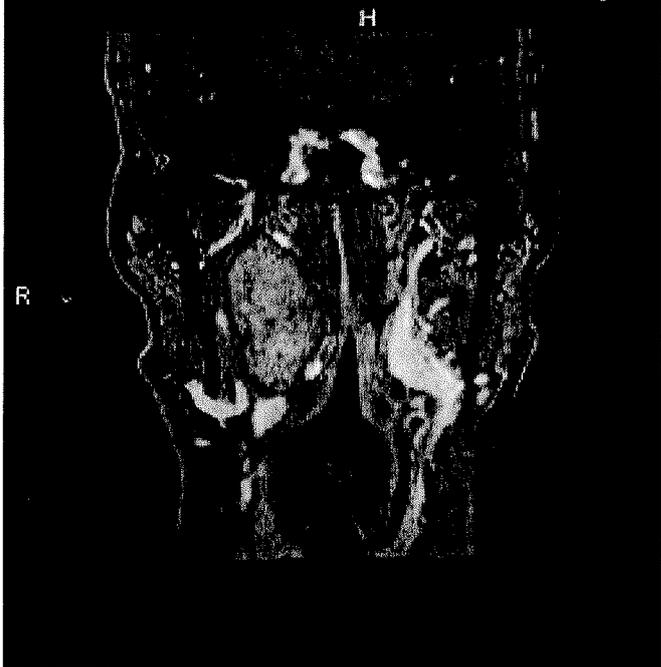

[Handwritten signature]
[Handwritten signature]
[Handwritten signature]

AZIENDA SANITARIA LOCALE
TIVOLI



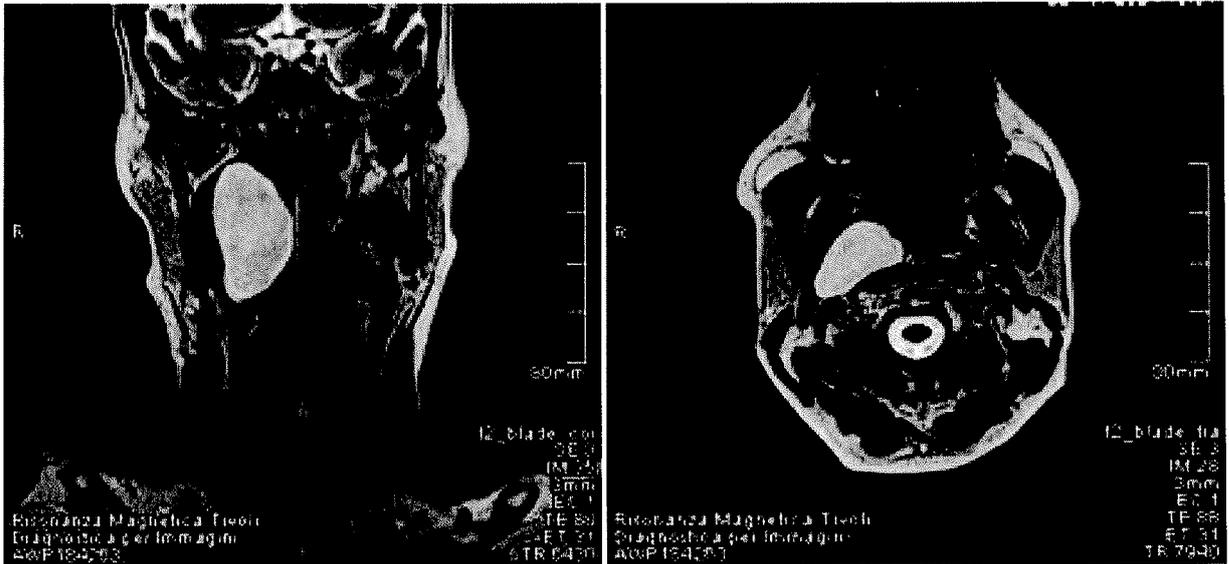

- A cisti branchiale
- B ascesso
- C ectopia tiroidea
- D schwannoma

4) donna di 33 anni ritrovata in stato soporoso in ambiente domestico dai familiari quest'ultimi riferiscono che presentava cefalea resistente a terapia da tre giorni

TC ENCEFALO SENZA MDC



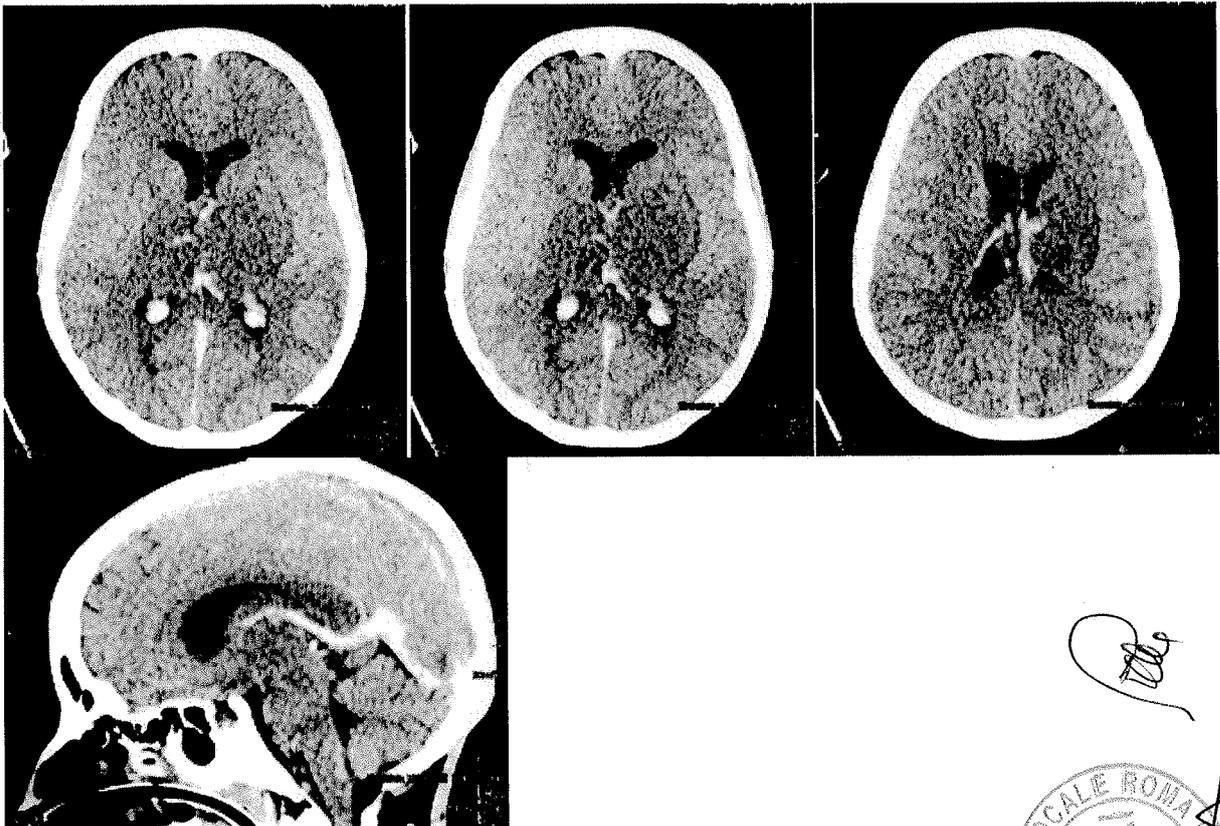

- A encefalite
- B tumore cerebrale a basso grado
- C trombosi venosa del seno retto con rammollimento cerebrale
- D gliomatosi cerebrali

5) donna 65 anni. Tumefazione palpabile qse mammella destra di recente riscontro







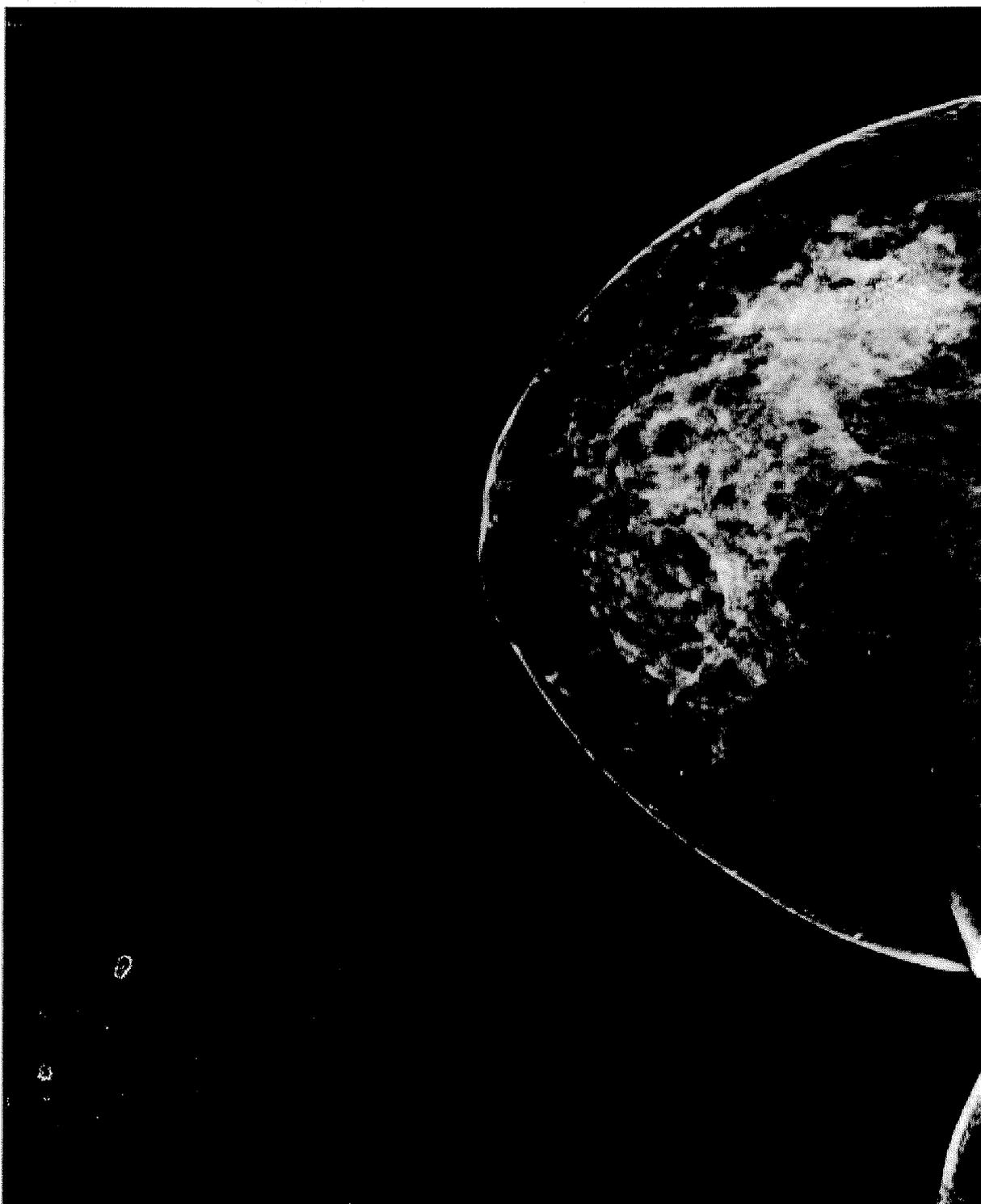

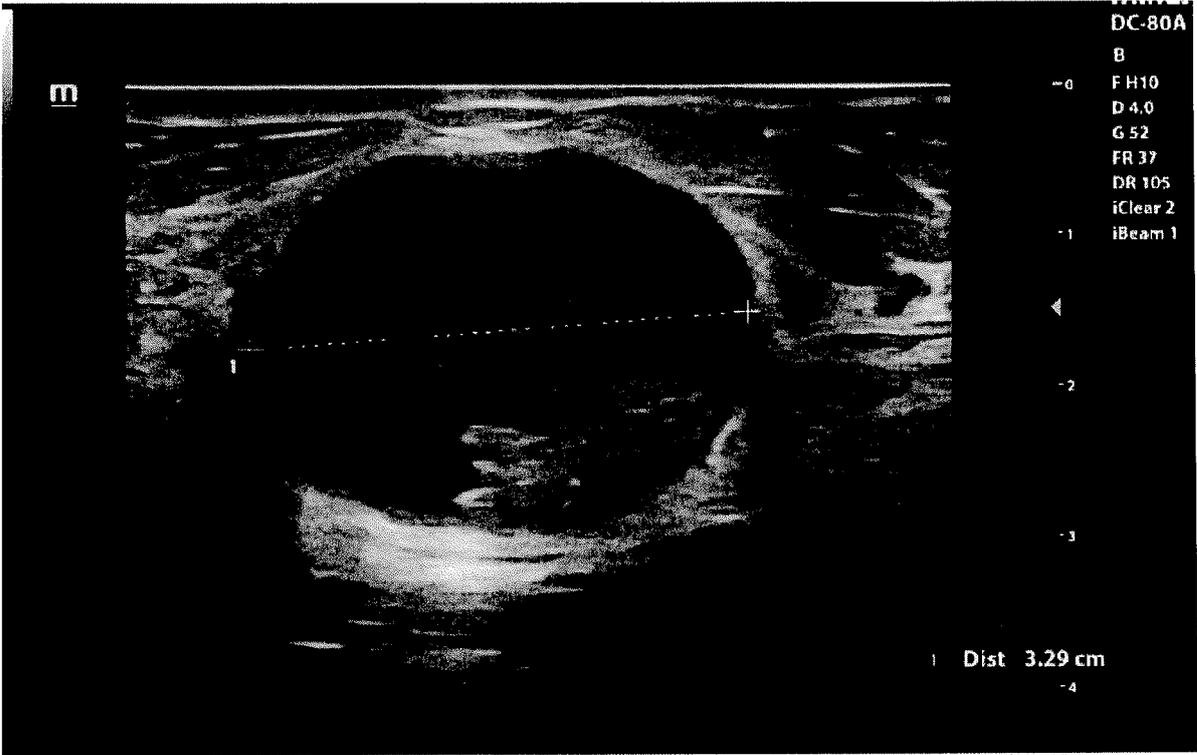

[Handwritten signature]

[Handwritten signature]

[Handwritten signature]

Stamp: AZIENDA SANITARIA LOCALE ROMA TIVOLI

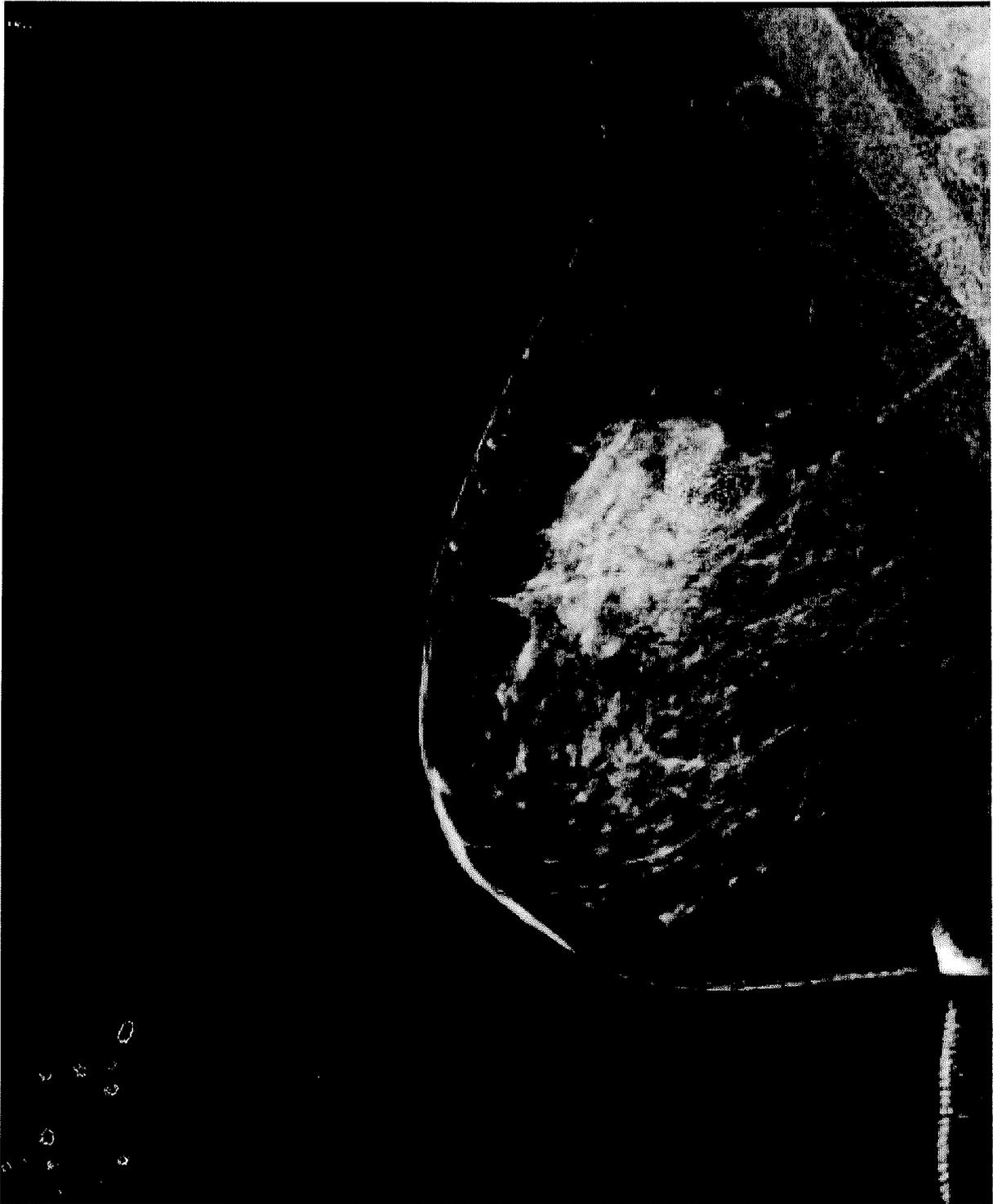

- A k mammario cdi
- B cisti complicata
- C linfoma
- D ascesso mammario

6) Uomo di 45 anni con riscontro occasionale di LOS tra VI e VII segmento epatico in TC addome con mdc quesito diagnostico di sinusite. Effettua RM con mdc per approfondimento eseguita in regime di Pronto Soccorso per diverticolite ed elevati livelli ematici di alfa-fetoproteina in successivi approfondimenti laboratoristici.



RM CON MDC



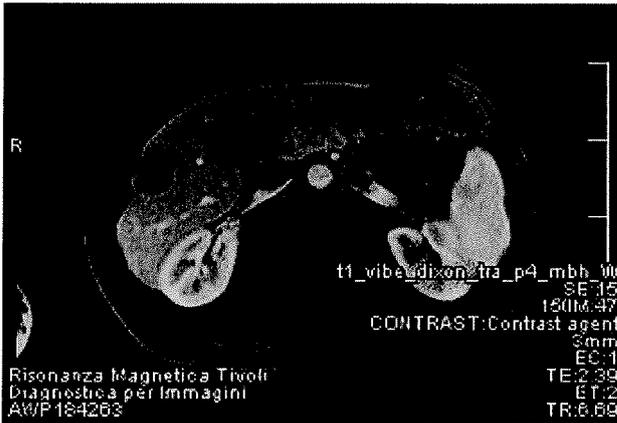

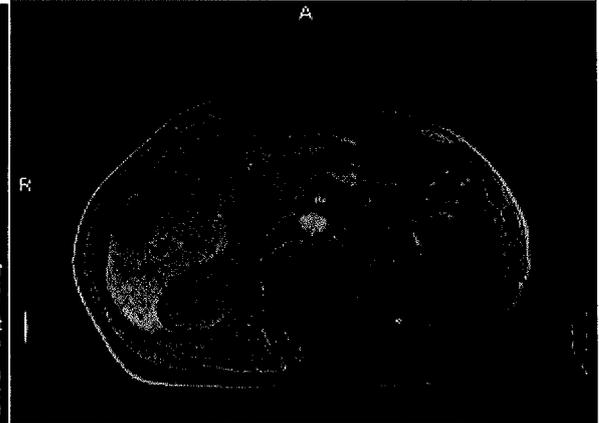

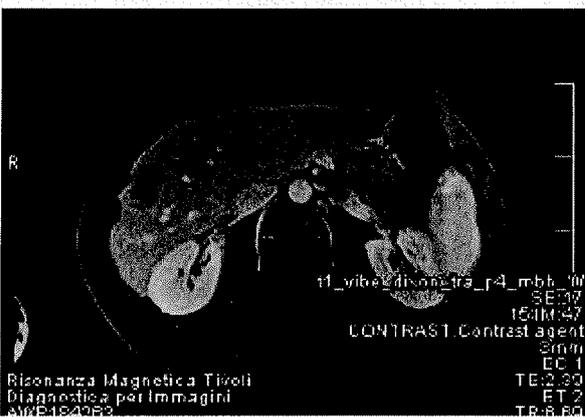

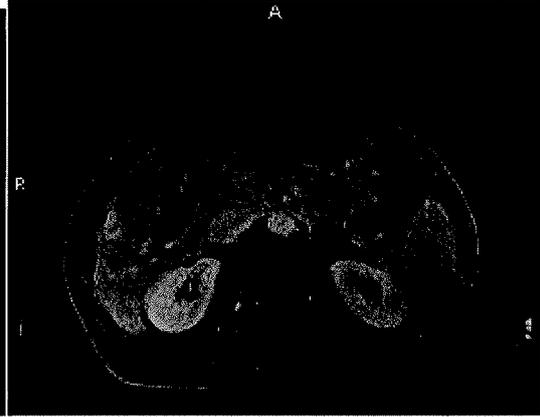

TC CON MDC



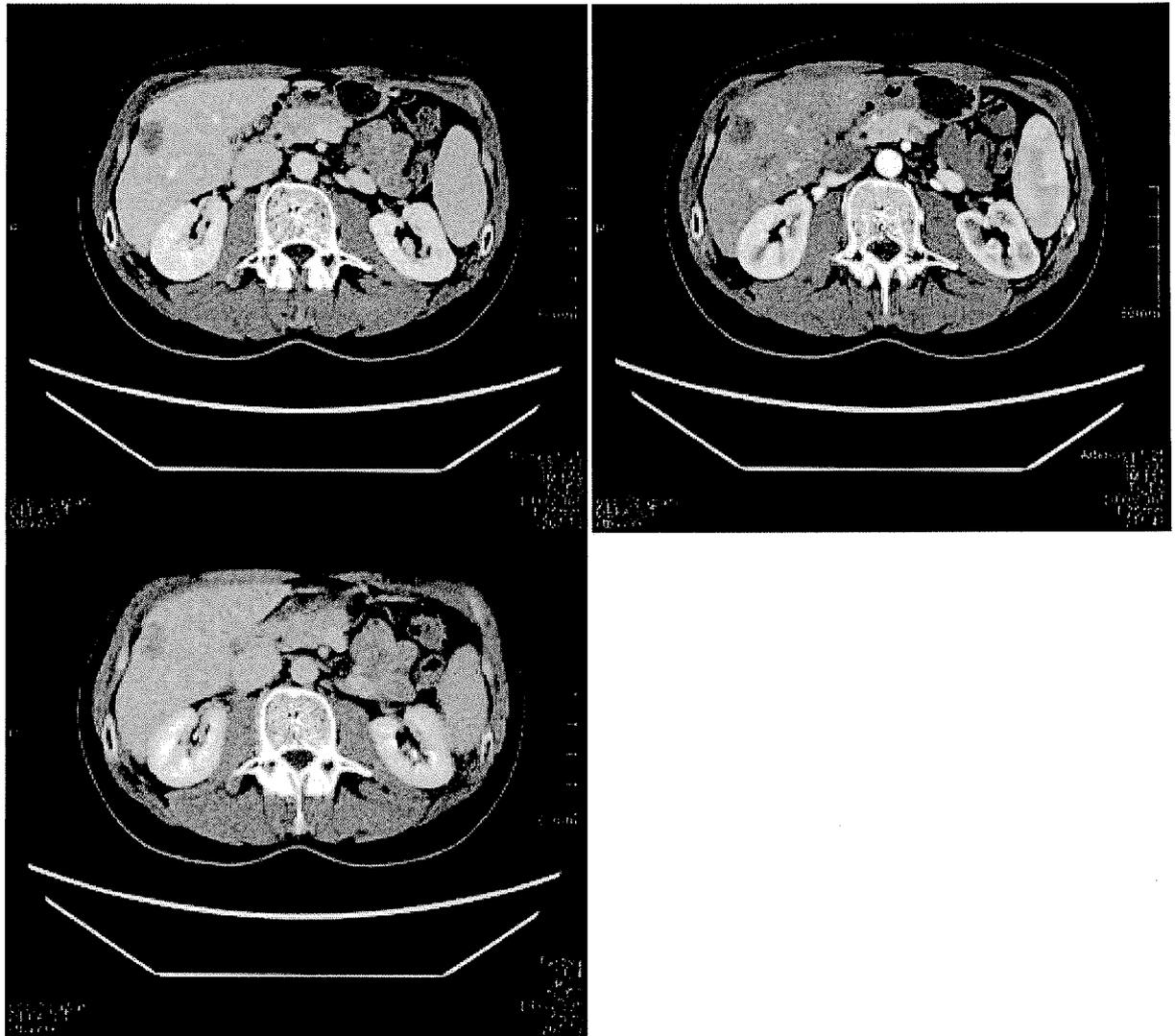

ECOGRAFIA



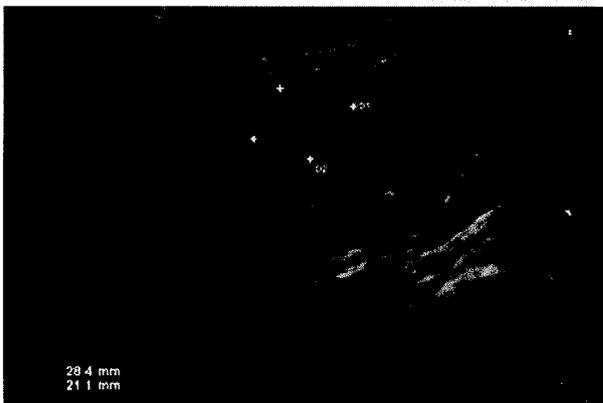

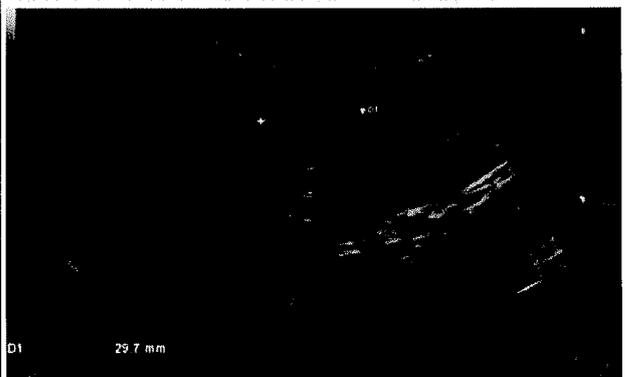

RM CON MDC



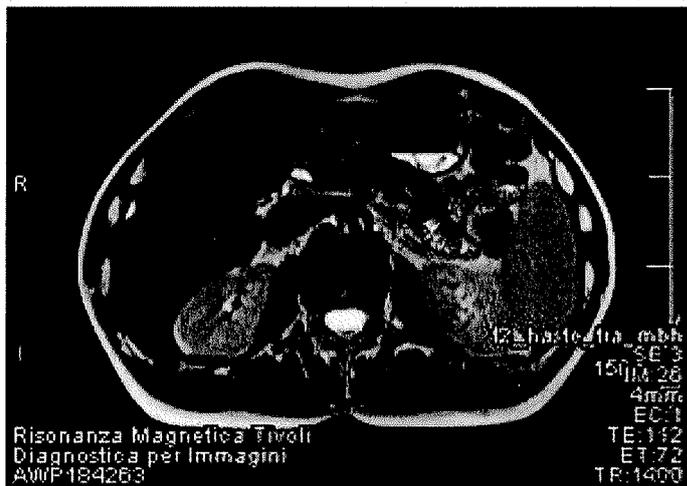

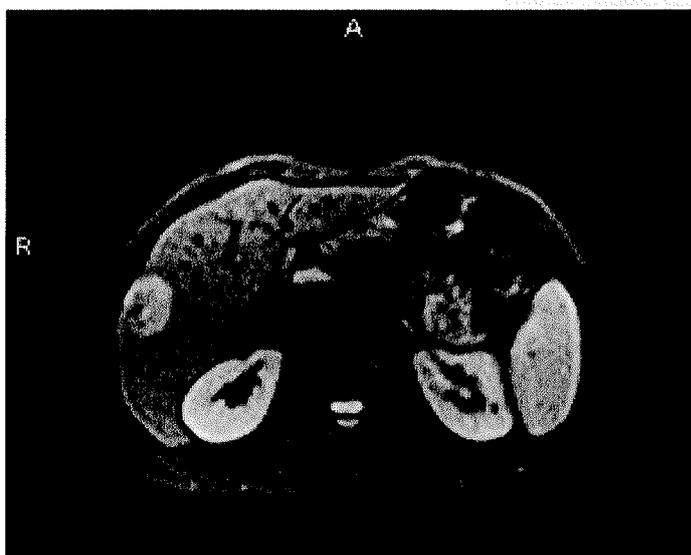

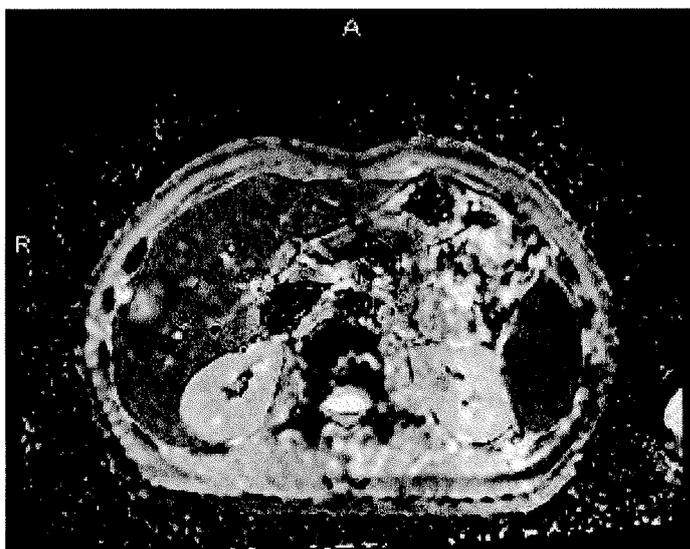

- A angioma epatico
- B ascesso
- C metastasi colitaria

[Handwritten signature]

[Handwritten signature]

*[Circular stamp: COOPERALE ROMA 5 * AZIENDA SANITARIA LOCALITÀ TIVOLI]*

[Handwritten signature]

7) Uomo di 55 anni con lombosciatalgia destra resistente alla terapia farmacologica



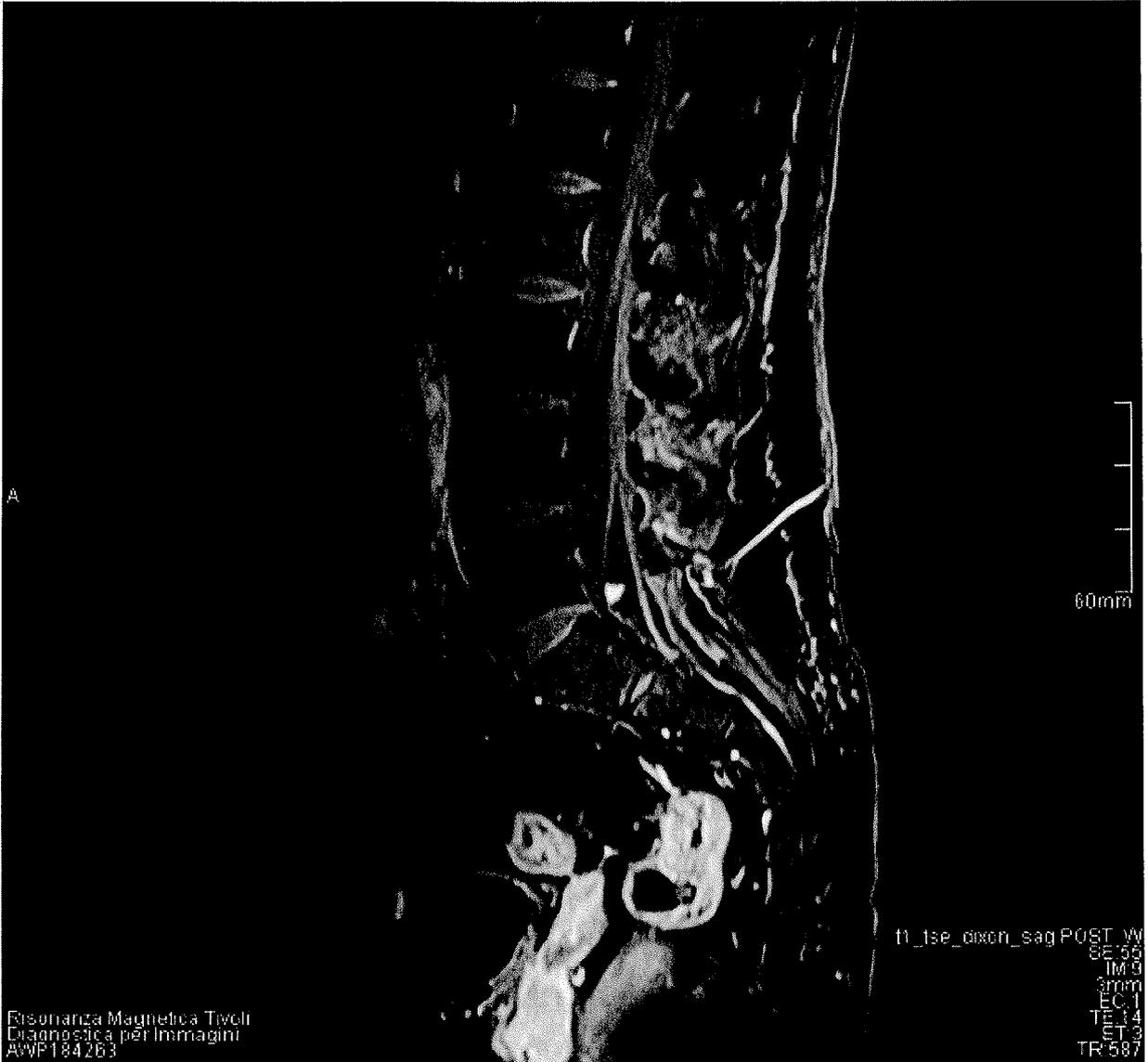

Handwritten signature and initials.

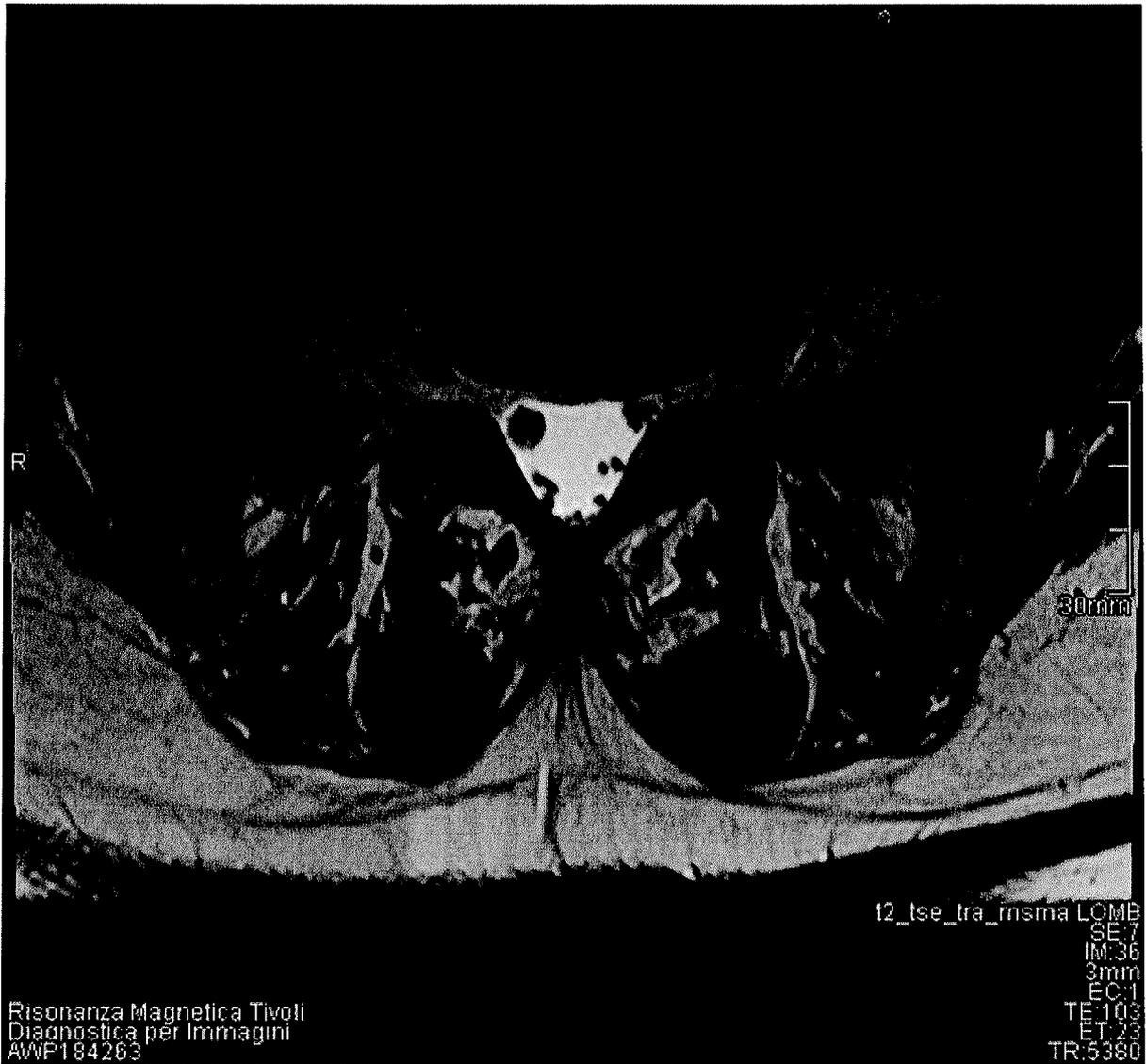

[Handwritten signature]

[Handwritten signature]

[Handwritten signature]

SPINARIA LOCALE ROMA
TIVOLI
* * *



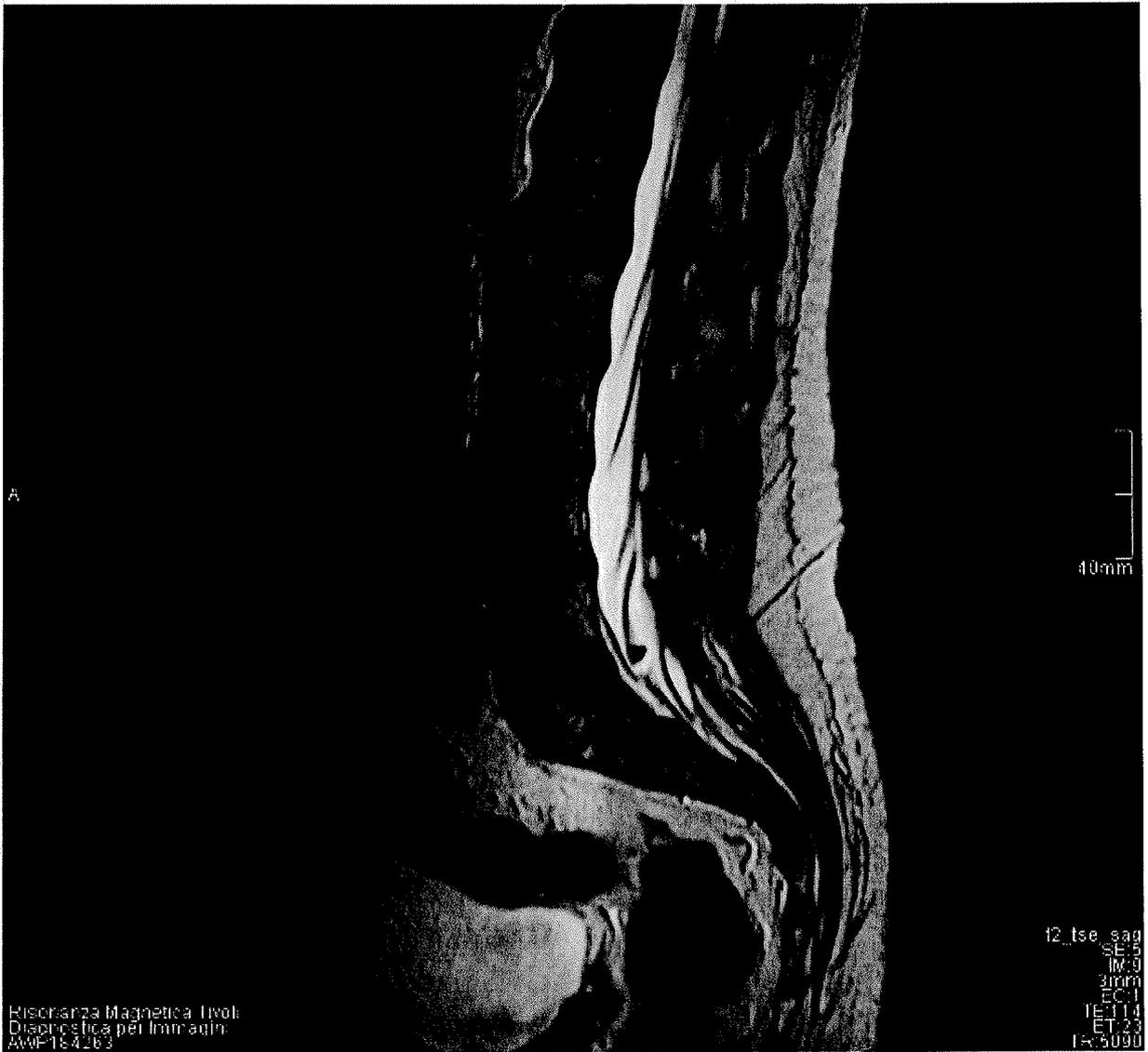

- A neurinoma radicolare
- B ernia discale espulsa
- C ependimoma
- D nessuna delle precedenti

8) 65 anni, improvviso dolore al fianco destro e lipotimia





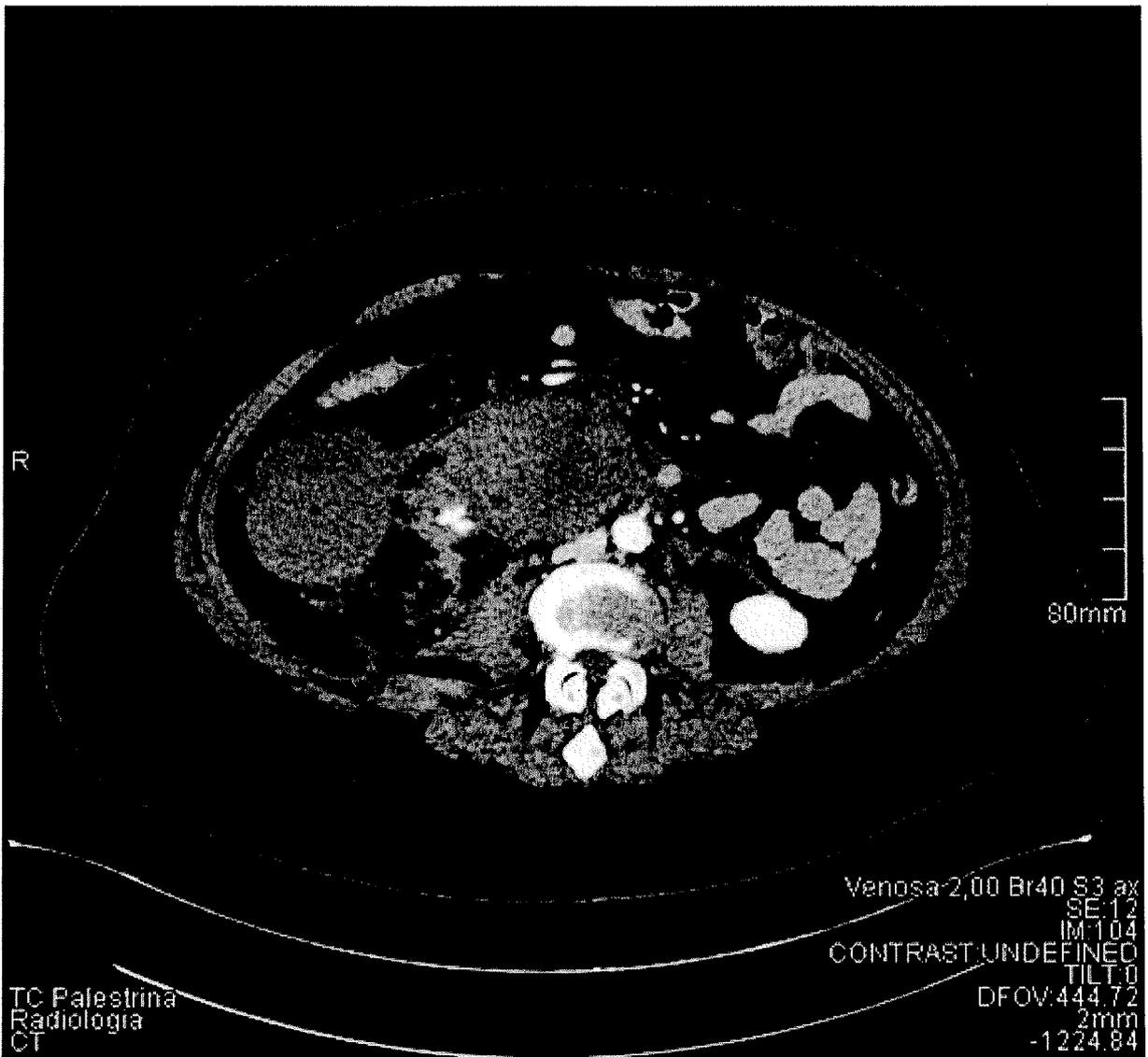

[Handwritten signatures]

[Circular stamp: AZIENDA SANITARIA LOCALE TIVOLI ROMA]



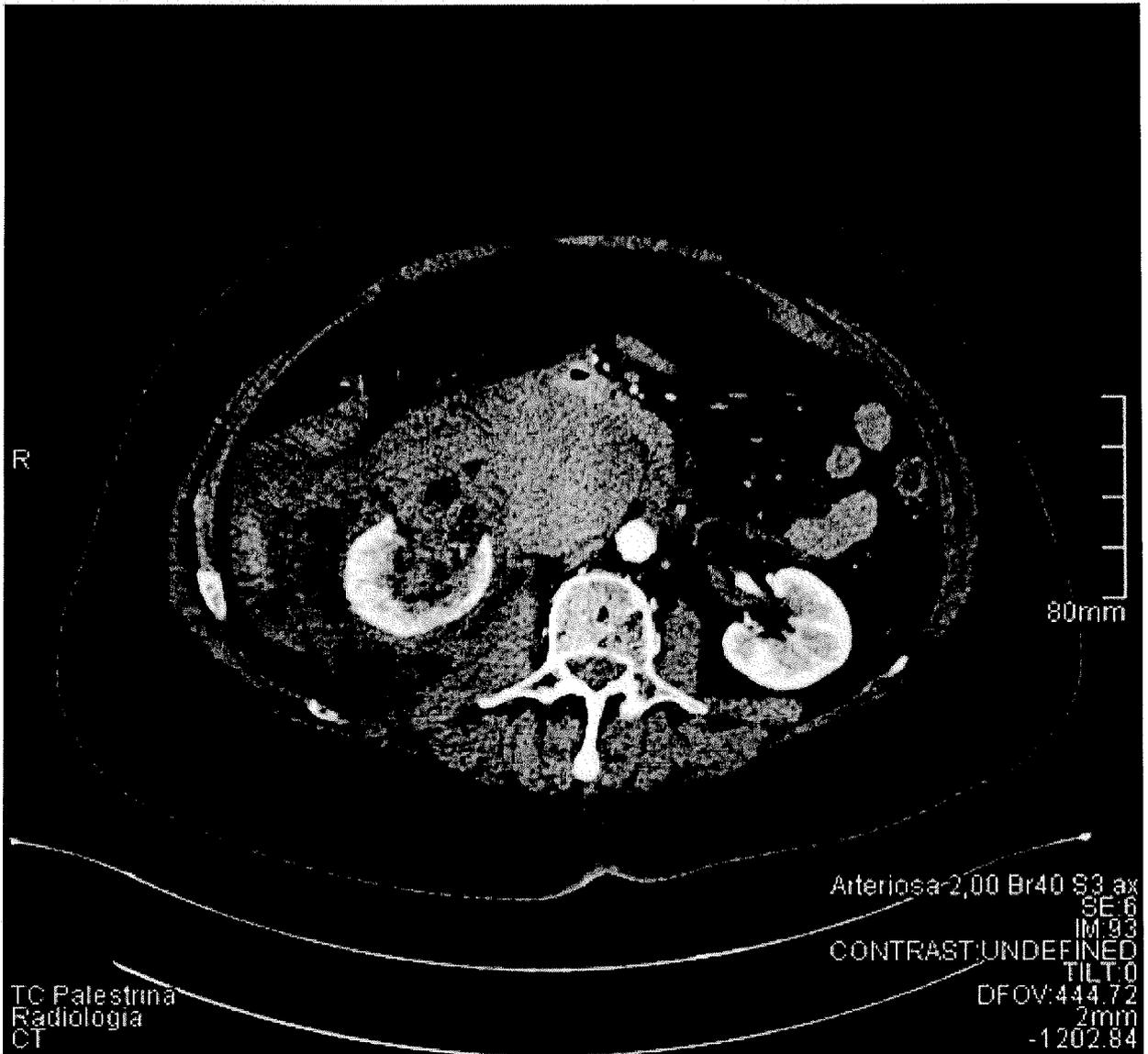

[Handwritten signatures and a circular stamp]



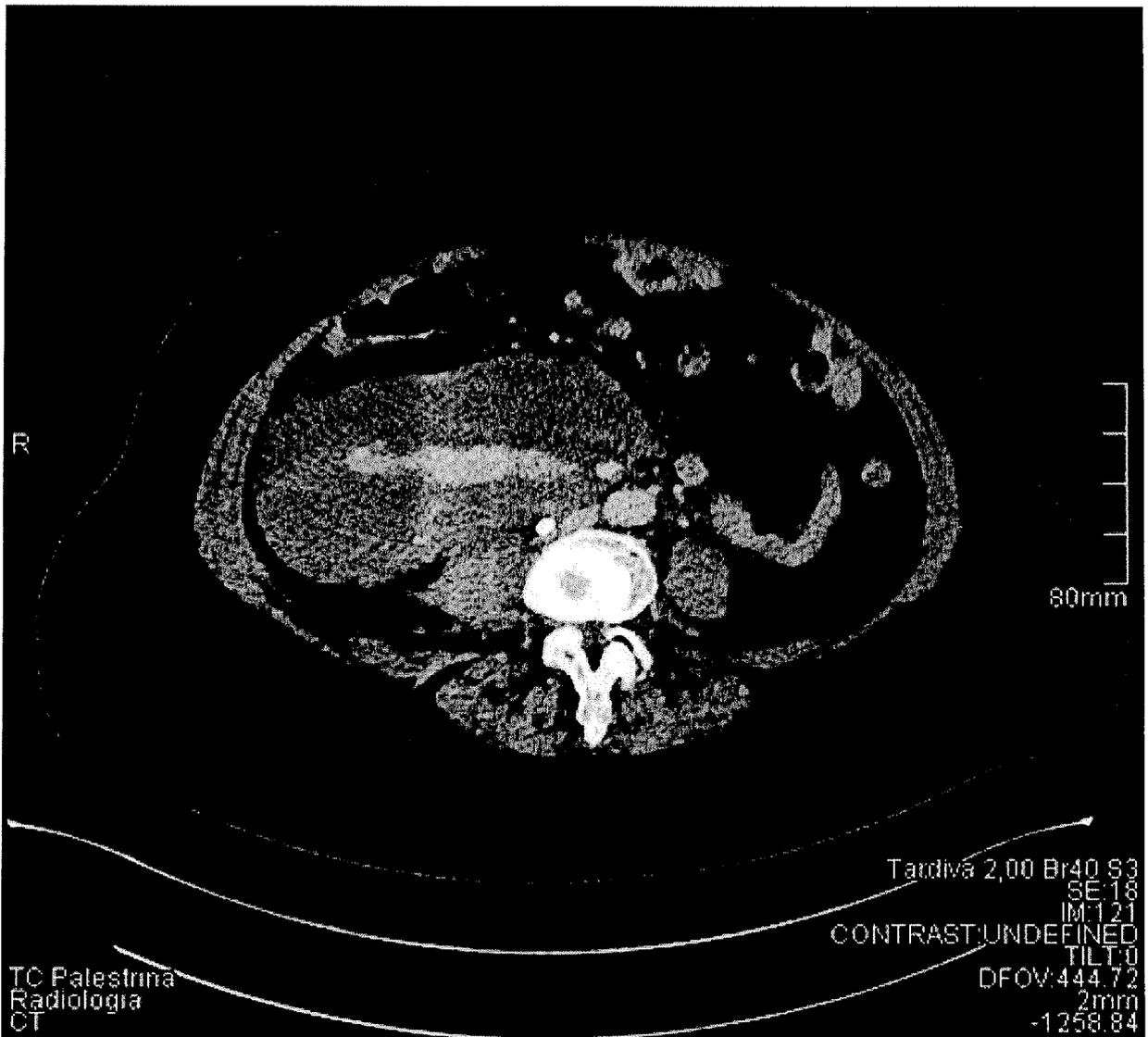

[Handwritten signature]

[Handwritten signature]

MEMBRO AMBITO LOCALI ROMA 5
*
LIVONIA



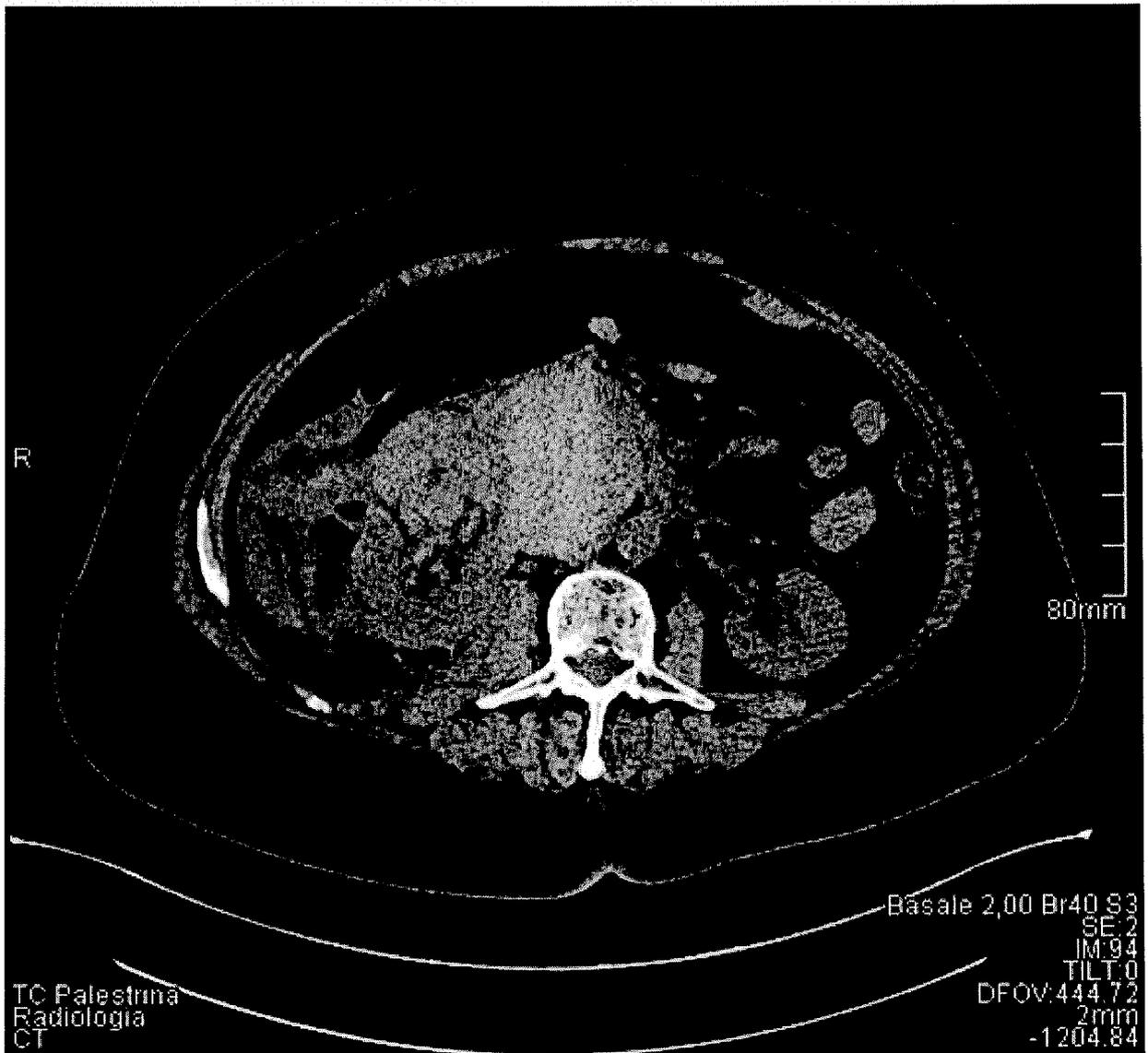

- A K renale a cell. chiare
- B ematoma rifornito da rottura di angiomiolipoma
- C ematoma retroperitoneale non rifornito
- D urinoma

9) 25 anni, dolenzia fianco sinistro, incidente d'auto due giorni prima

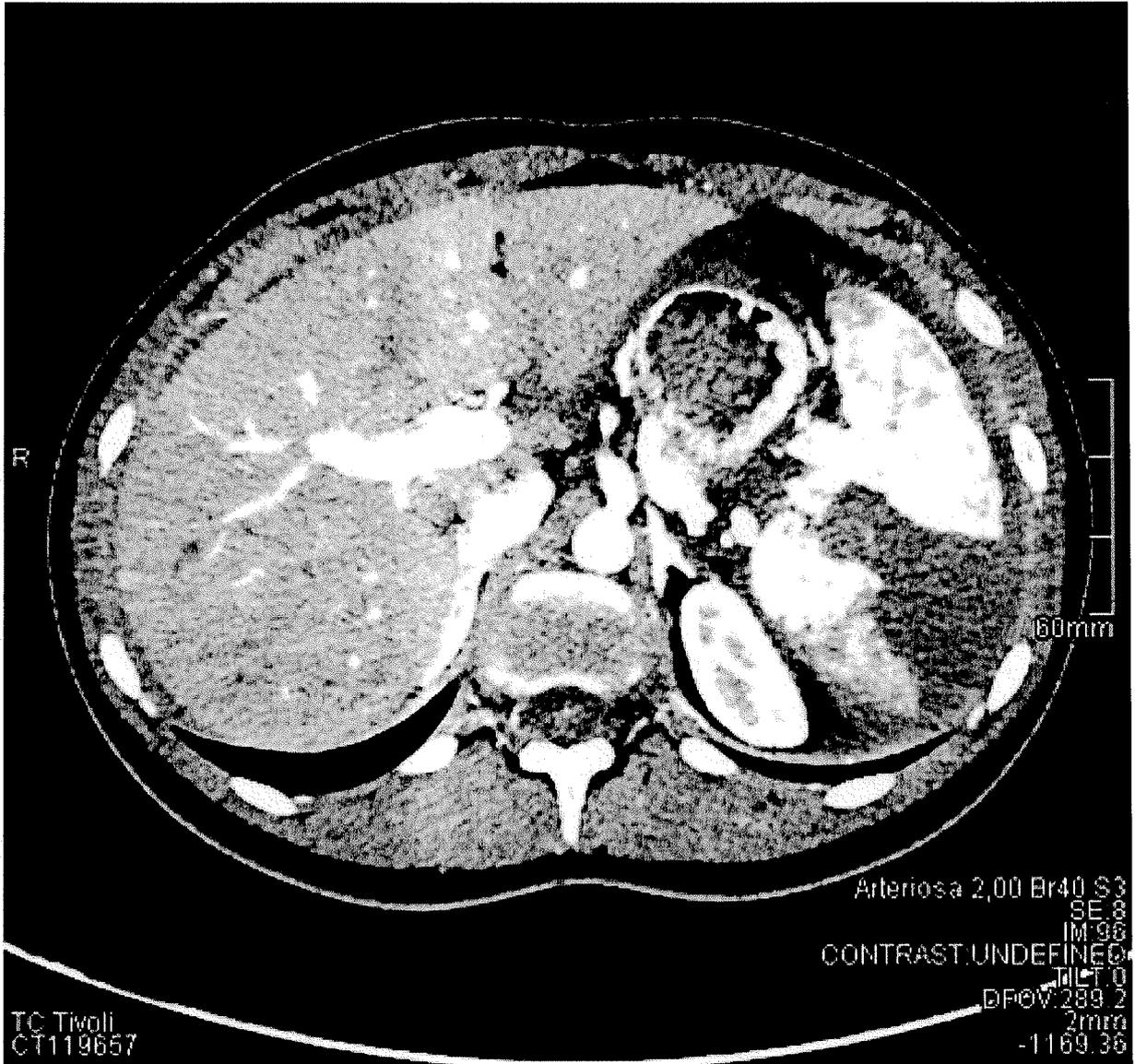

[Handwritten signature]

[Handwritten signature]

AZIENDA LOCALI
TIVOLI
AZIENDA

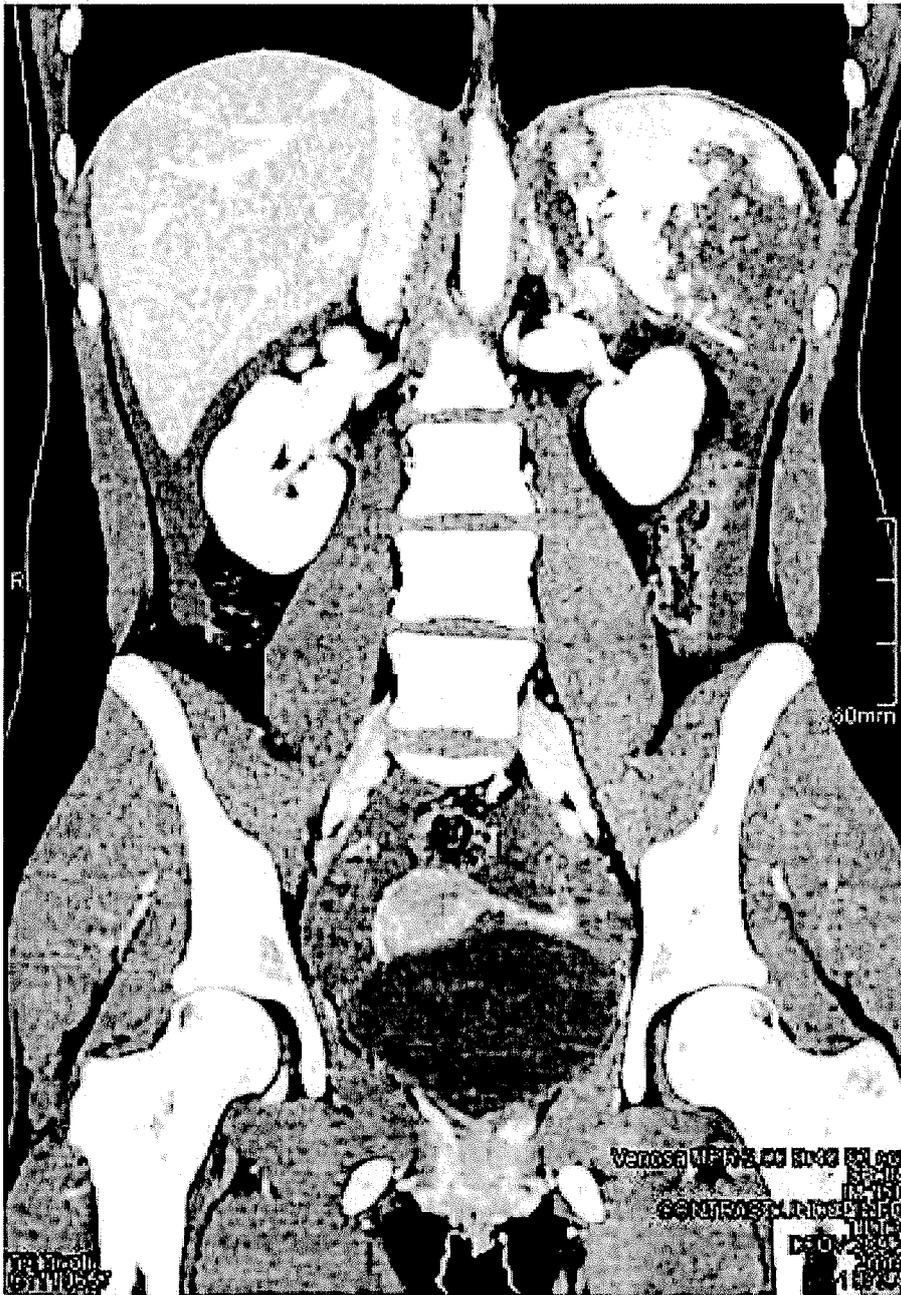

Handwritten signatures and initials.



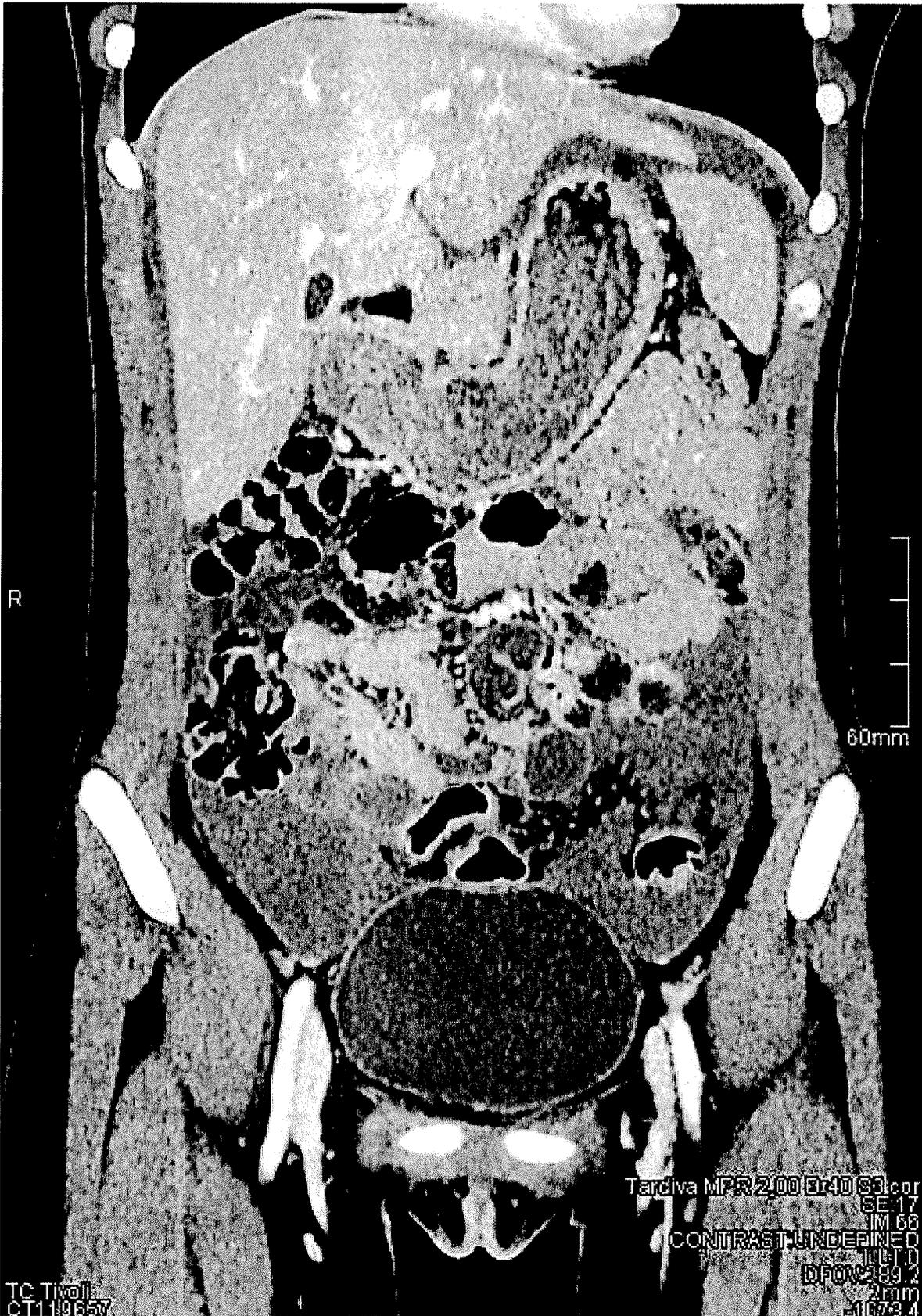

- A rottura splenica
- B linfoma splenico
- C carcinosi peritoneale
- D angiomiosarcoma splenico

10) Uomo di 60 anni giunge in PS per sincope, sudorazione algida e astenia di braccio sinistro





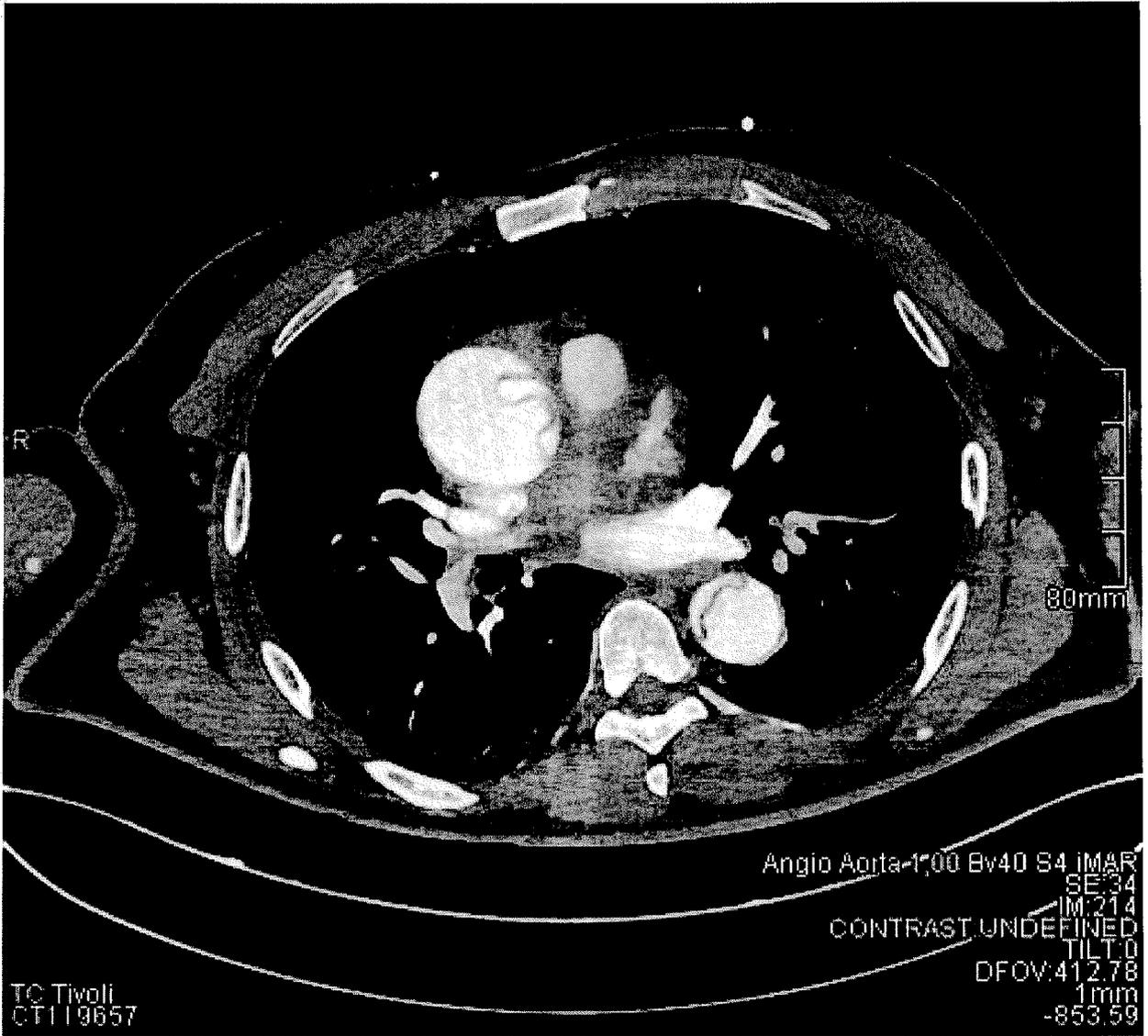

[Handwritten signatures]

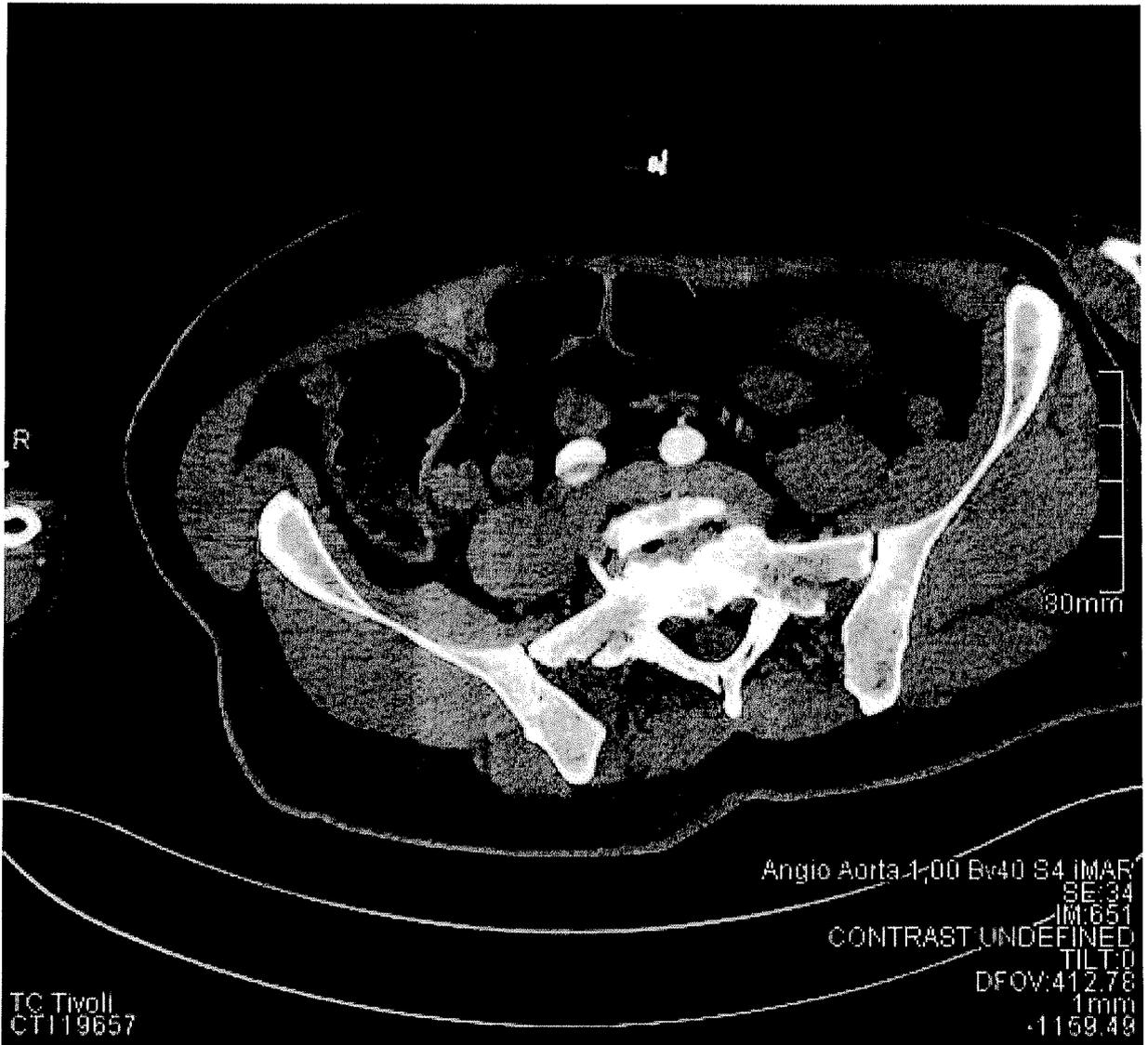

[Handwritten signature]

[Handwritten signature]

[Handwritten signature]

AZIENDA SANITARIA LOCALE ROMA 5
TIVOLI



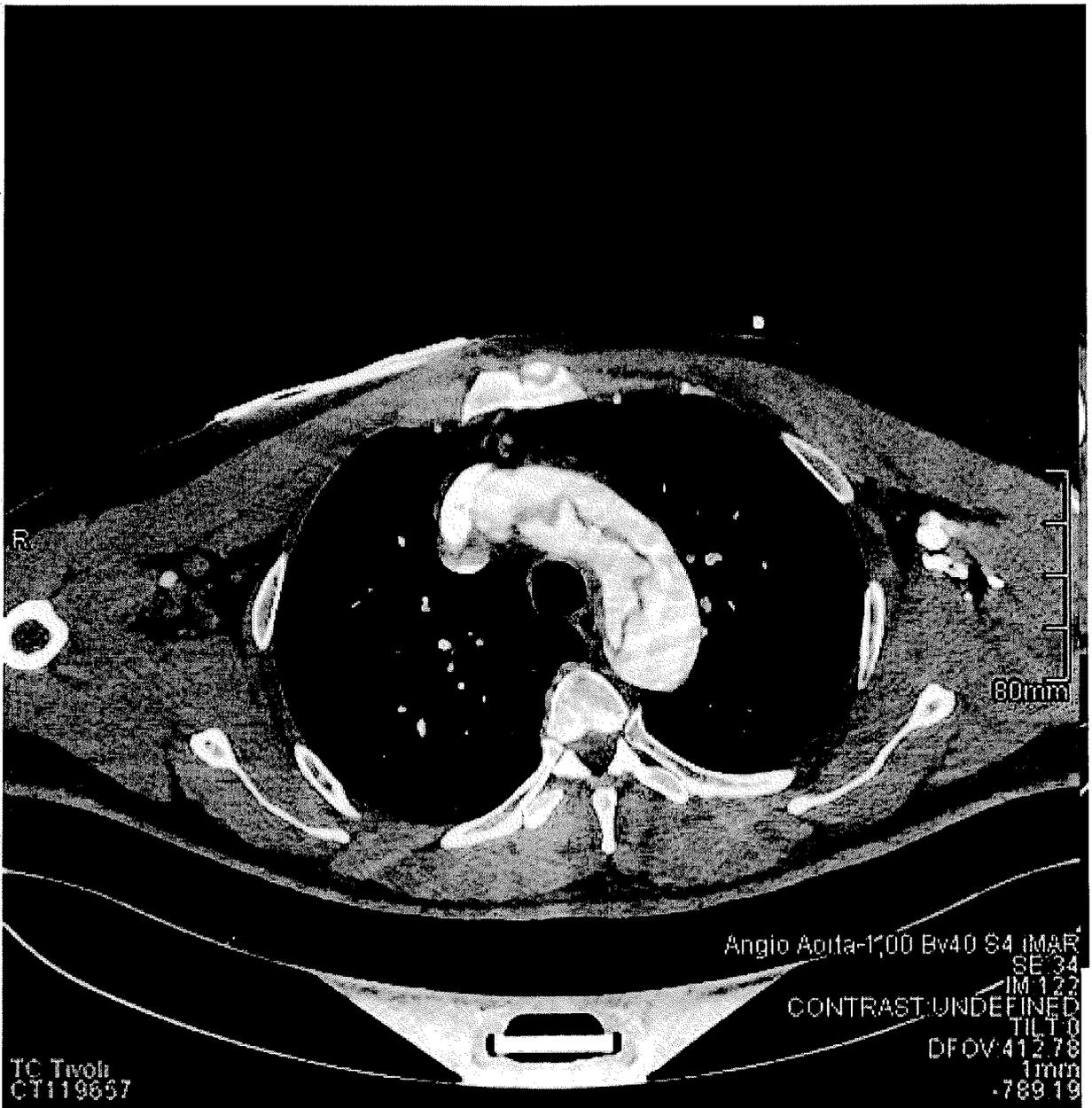

[Handwritten signatures]

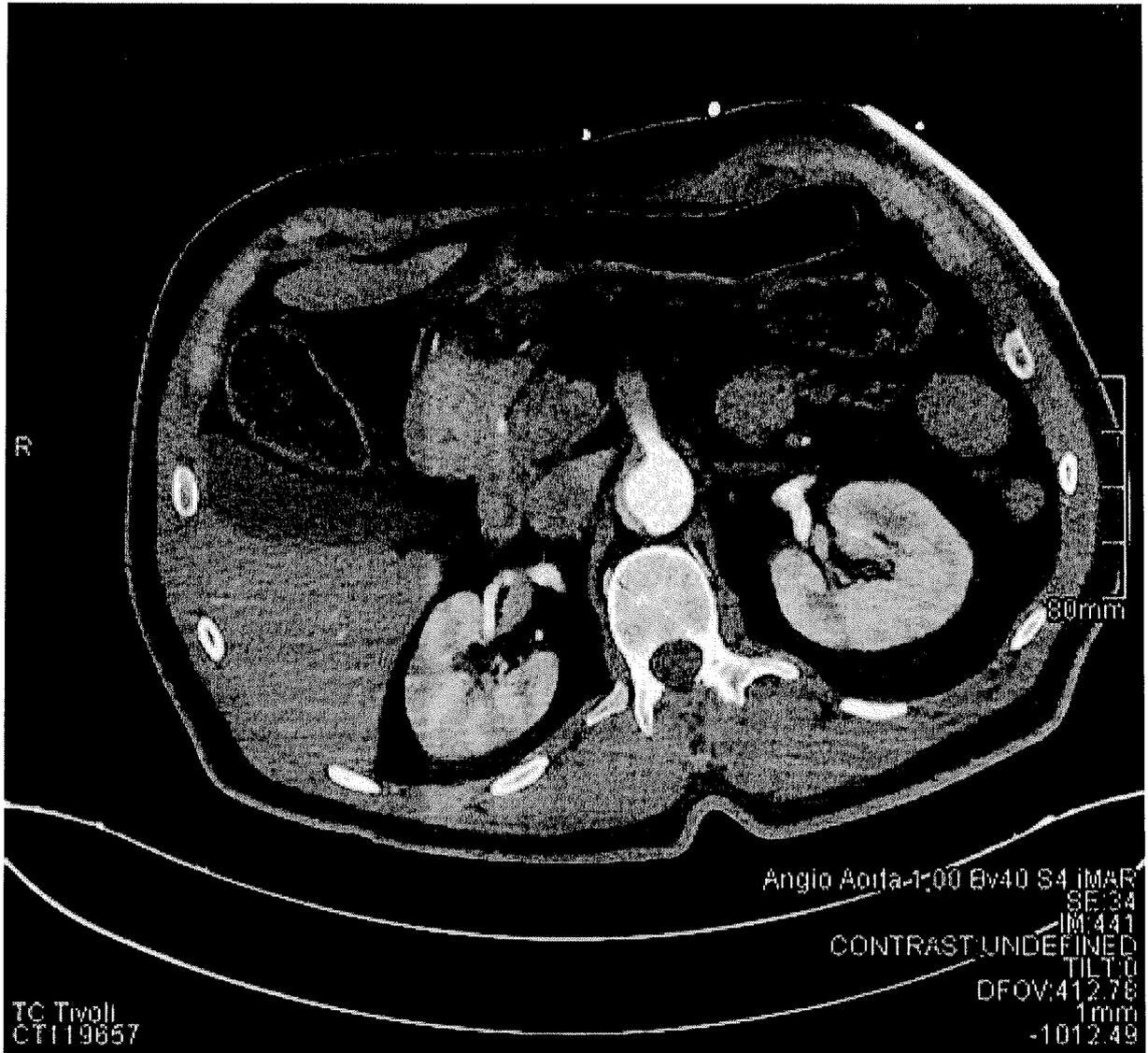

[Handwritten signature]

[Handwritten signature]

[Handwritten signature]

A. SANITARIA LOCALITÀ ...



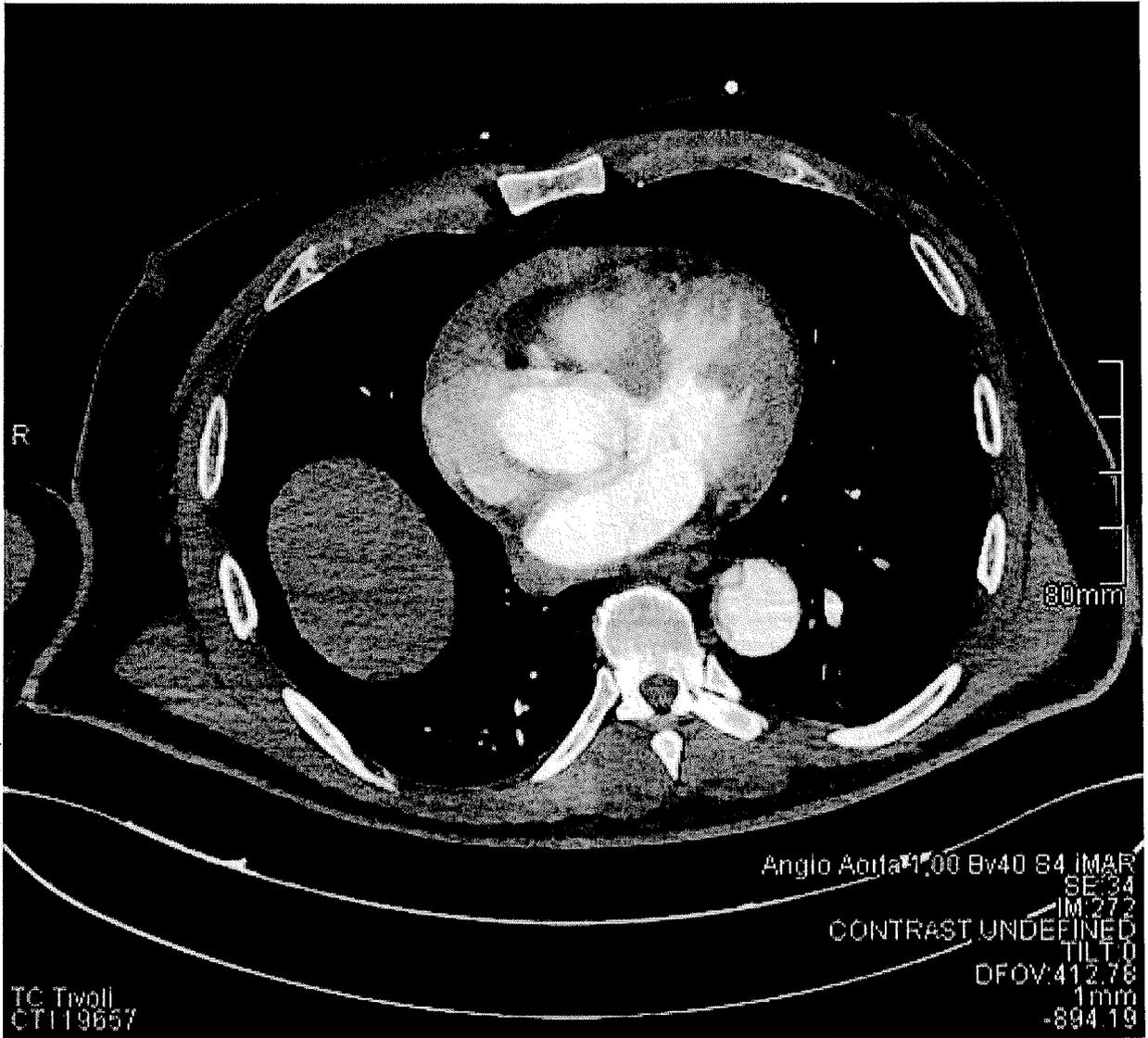

[Handwritten signature]

[Handwritten signature]

[Handwritten signature]



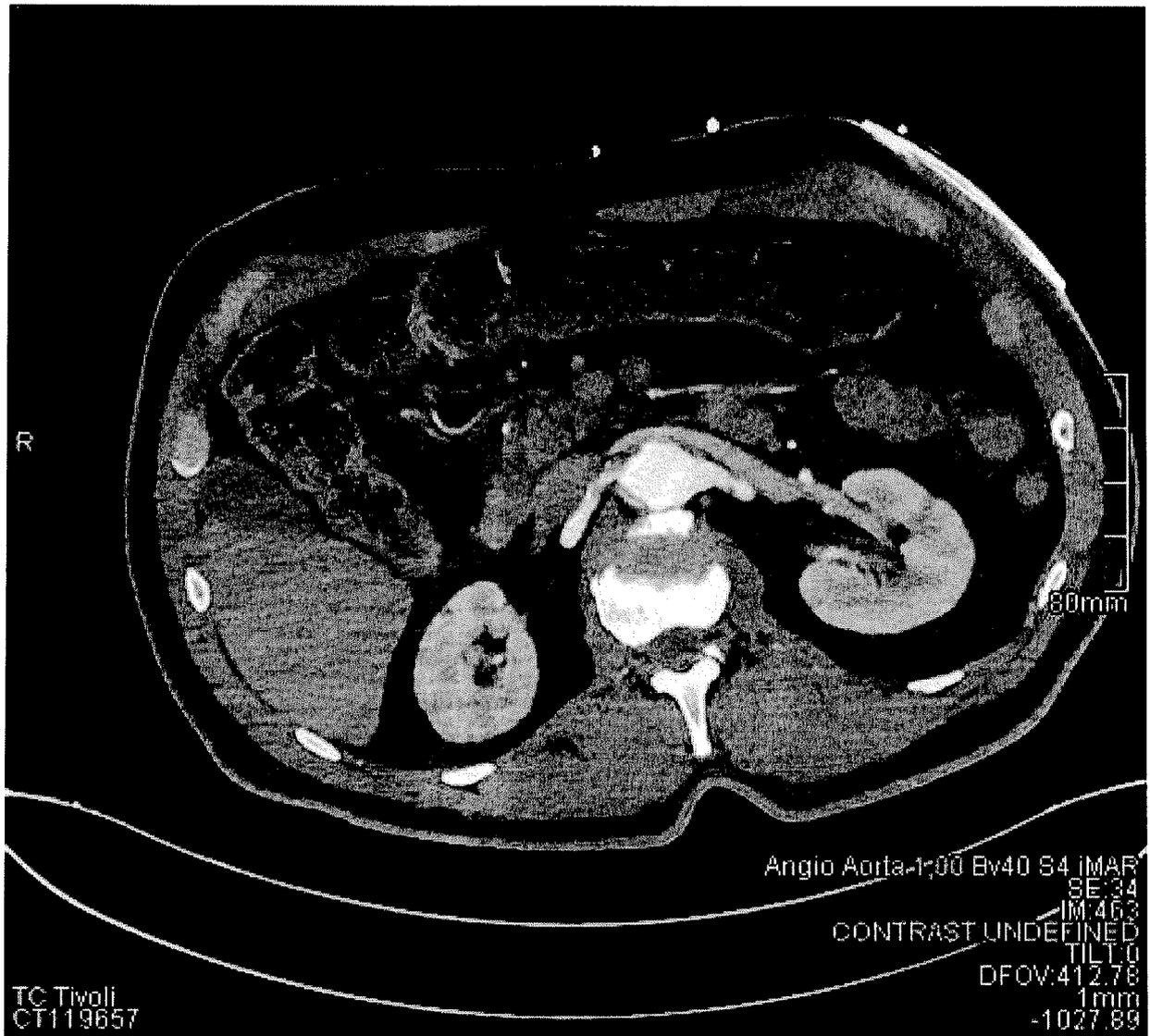

- A dissezione tipo B stanford
- B dissezione tipo a stanford
- C dissezione tipo II secondo Debakey
- D dissezione tipo III secondo Debakey

